



Advanced Intermezzo clinical case

Dr. Jung Sam Lee

Case by. Dr. Jung Sam Lee

Case by. Dr. Jung Sam Lee



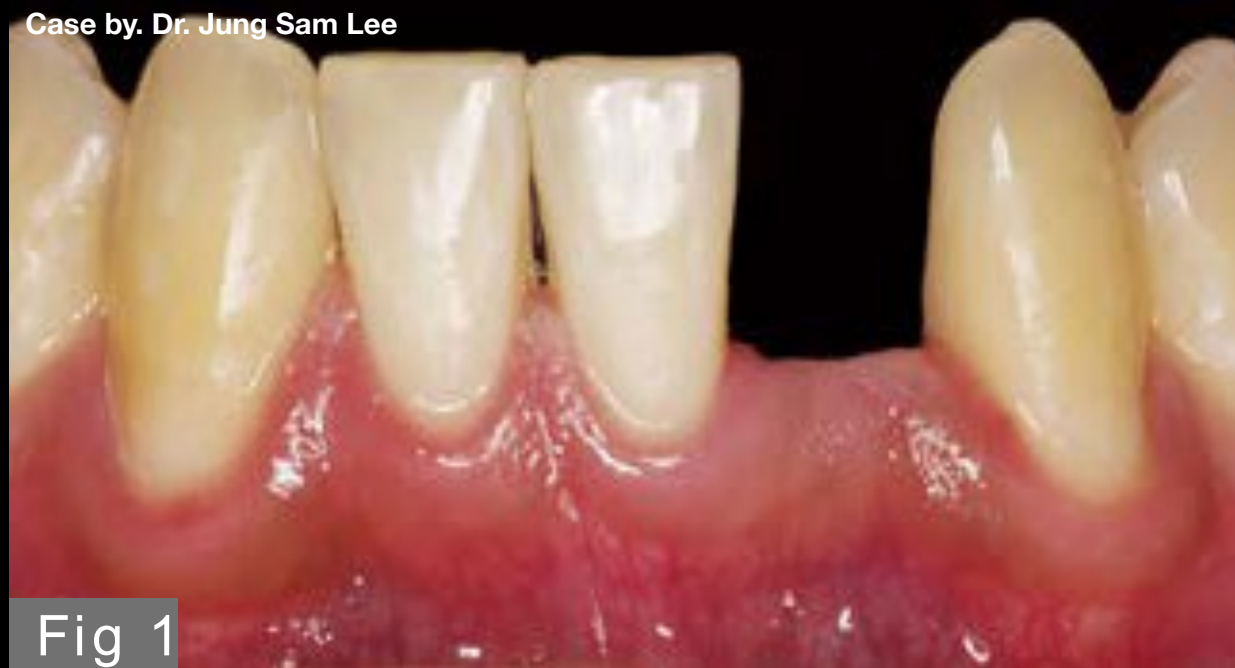

Fig 1



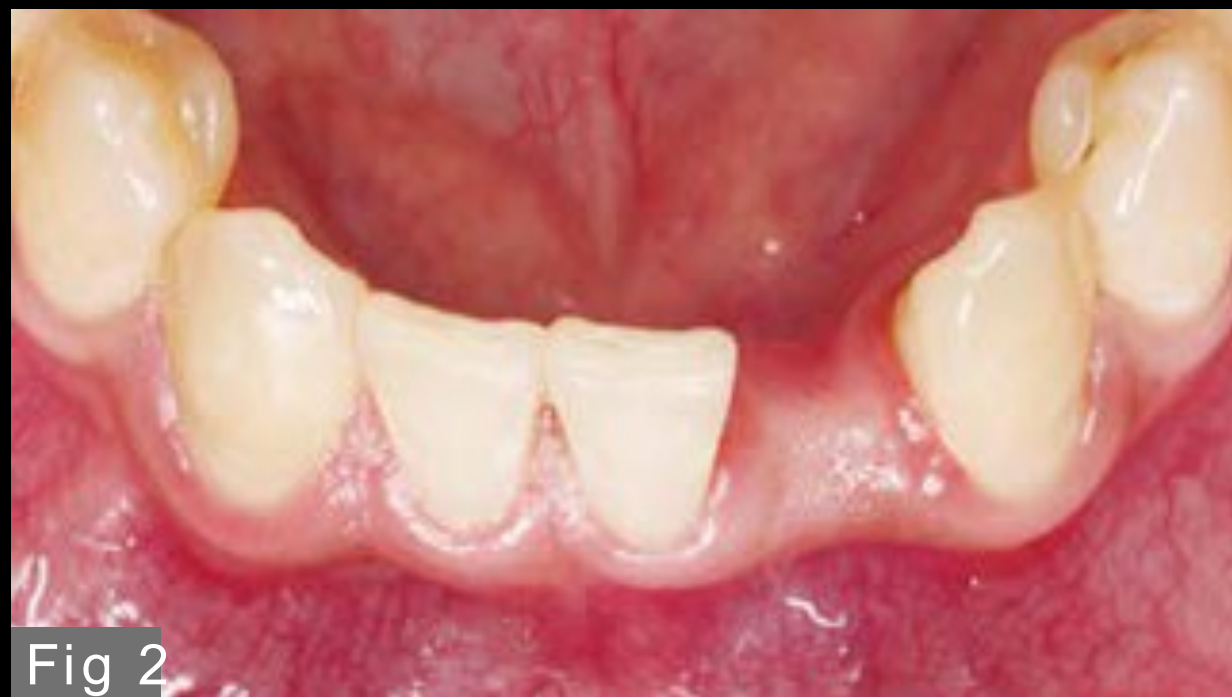

Fig 2

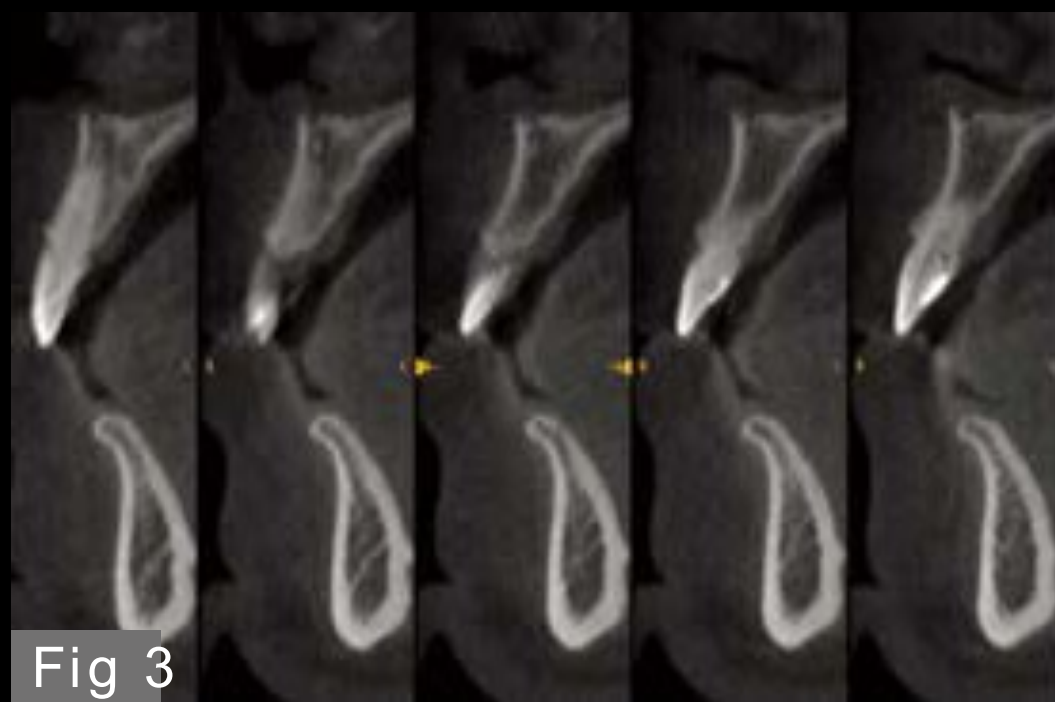

Fig 3

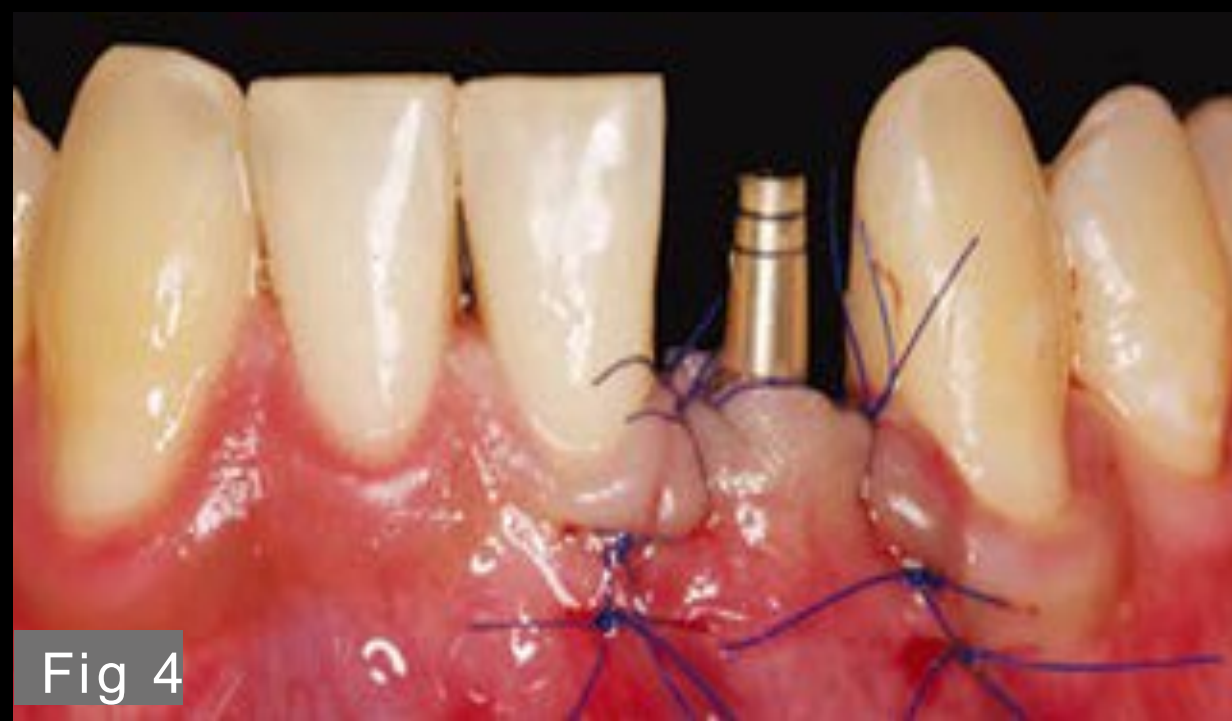

Fig 4

Fig 1. Initial (frontal view)

Fig 2. Initial (occlusal view)

Fig 3. Pre-Op sectional CBCT views

Fig 4. Implant placement

Case by. Dr. Jung Sam Lee



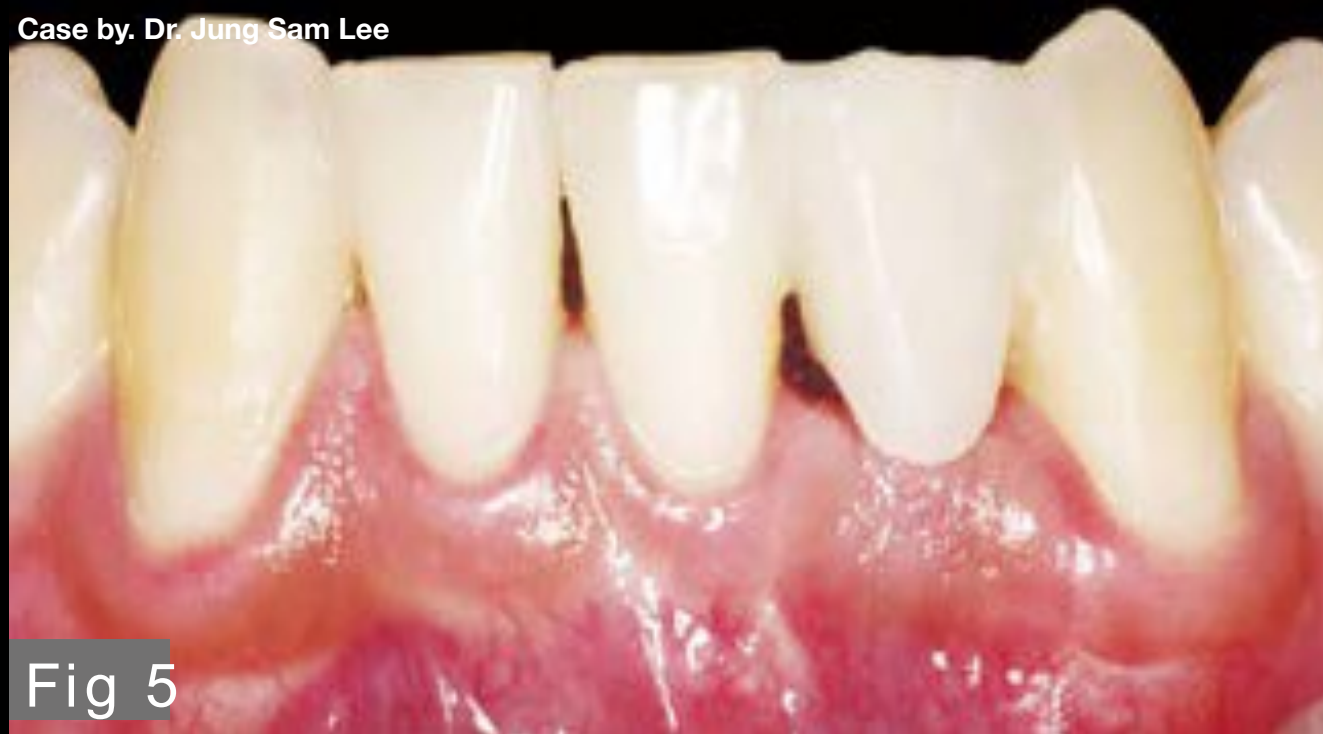

Fig 5



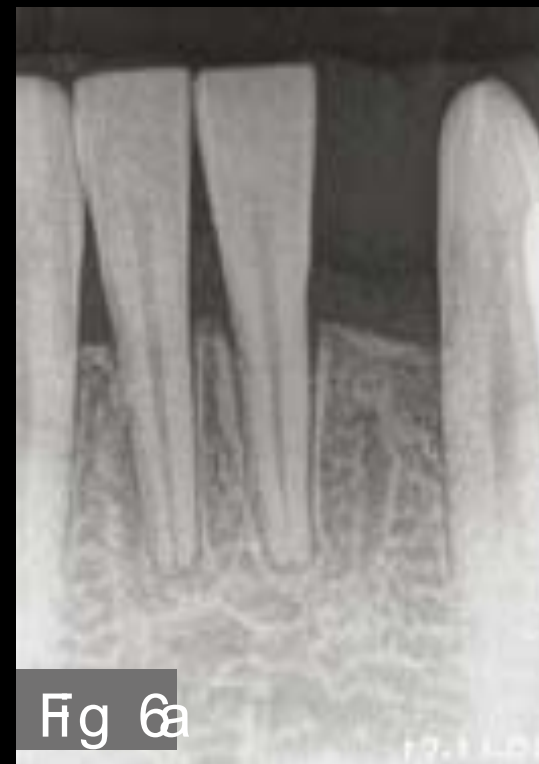

Fig 6a



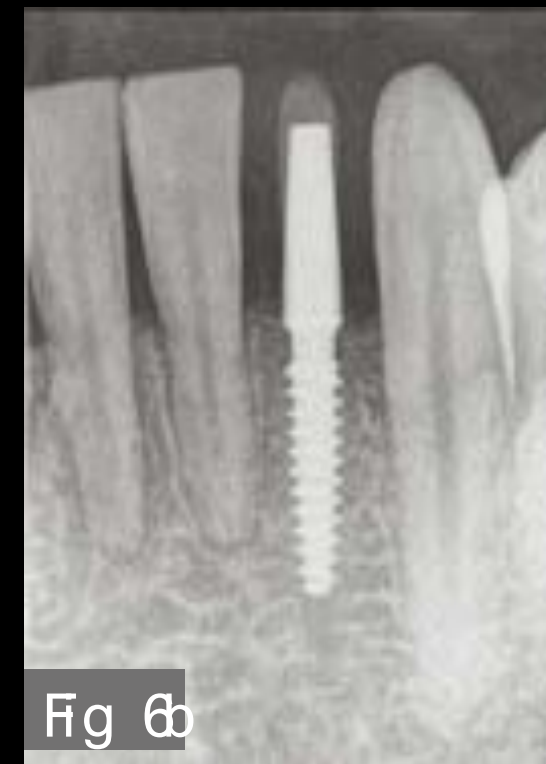

Fig 6b



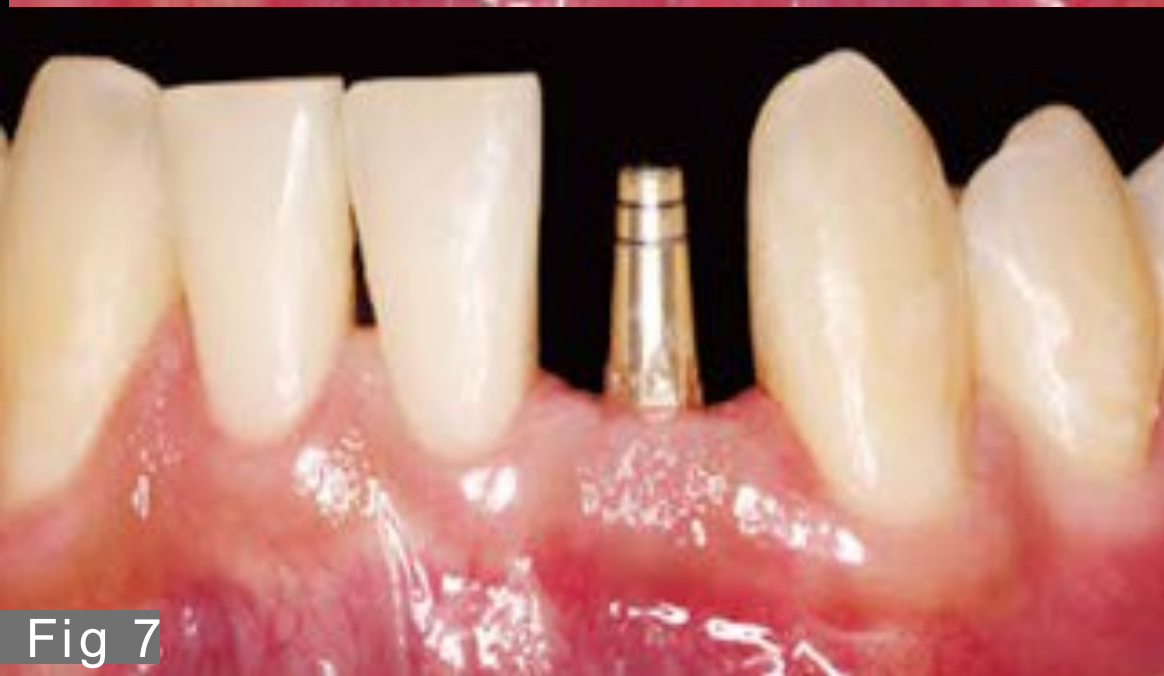

Fig 7



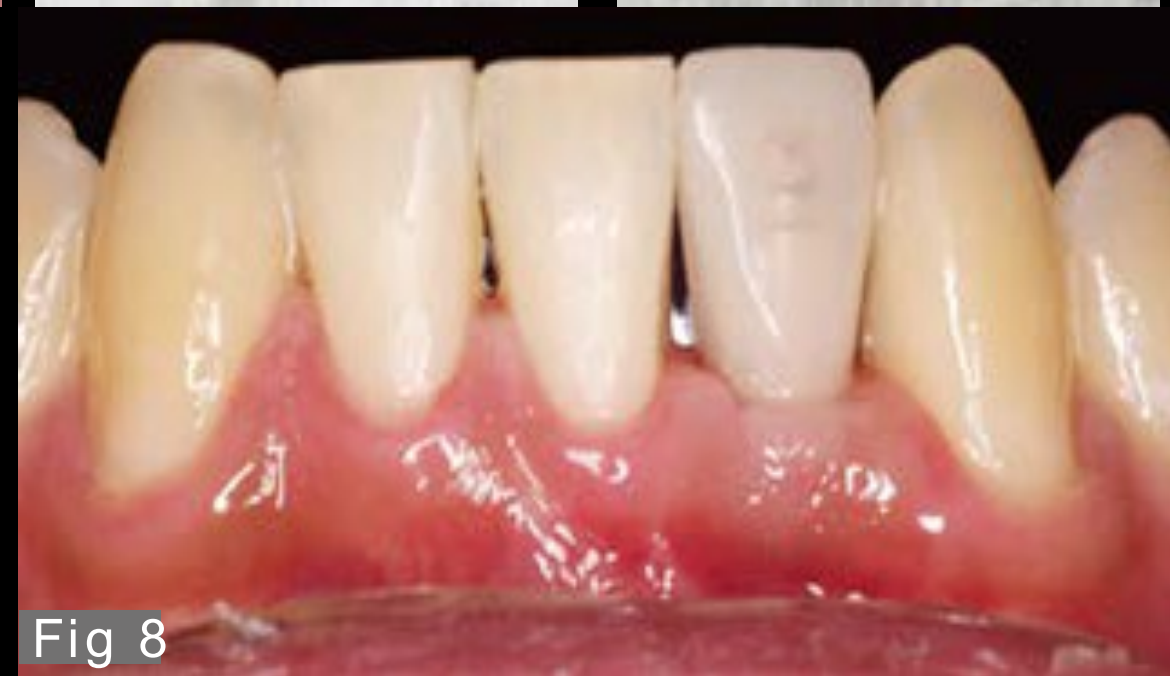

Fig 8

Fig 5. A pontic bonded to the adjacent teeth as a provisional implant restoration

Fig 6a. Initial periapical radiograph

Fig 6b. Periapical radiograph following implant placement

Fig 7. Gingival recontouring with a provisional implant restoration

Case by. Dr. Jung Sam Lee



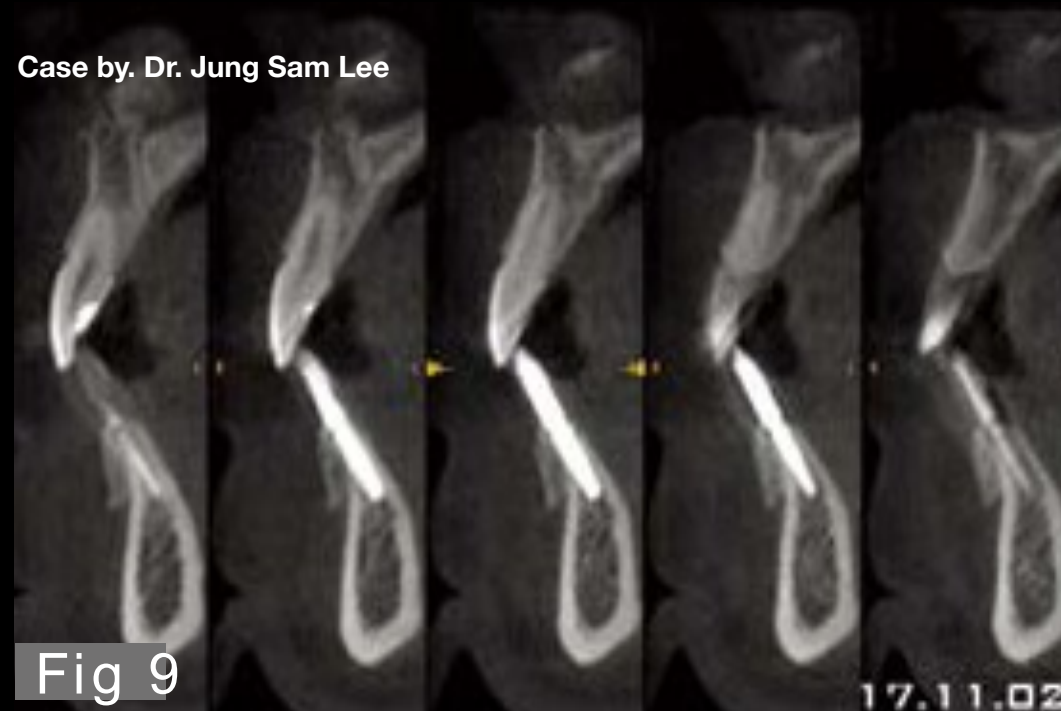

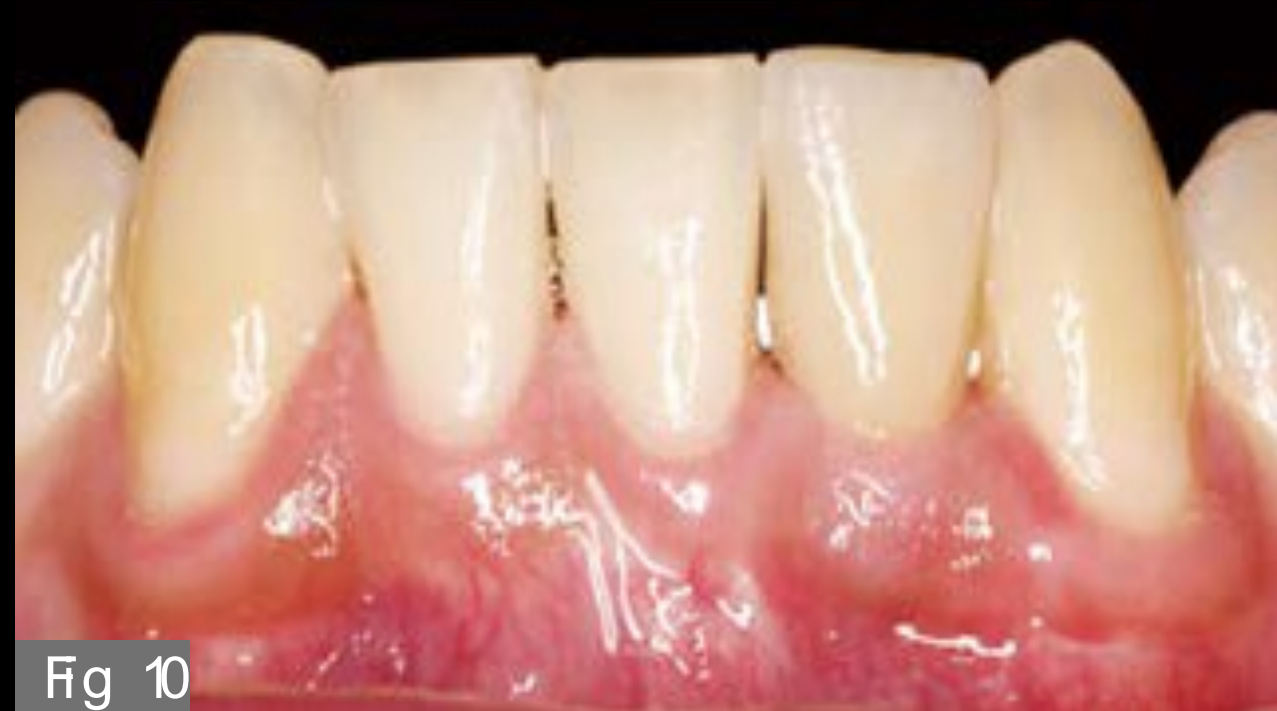

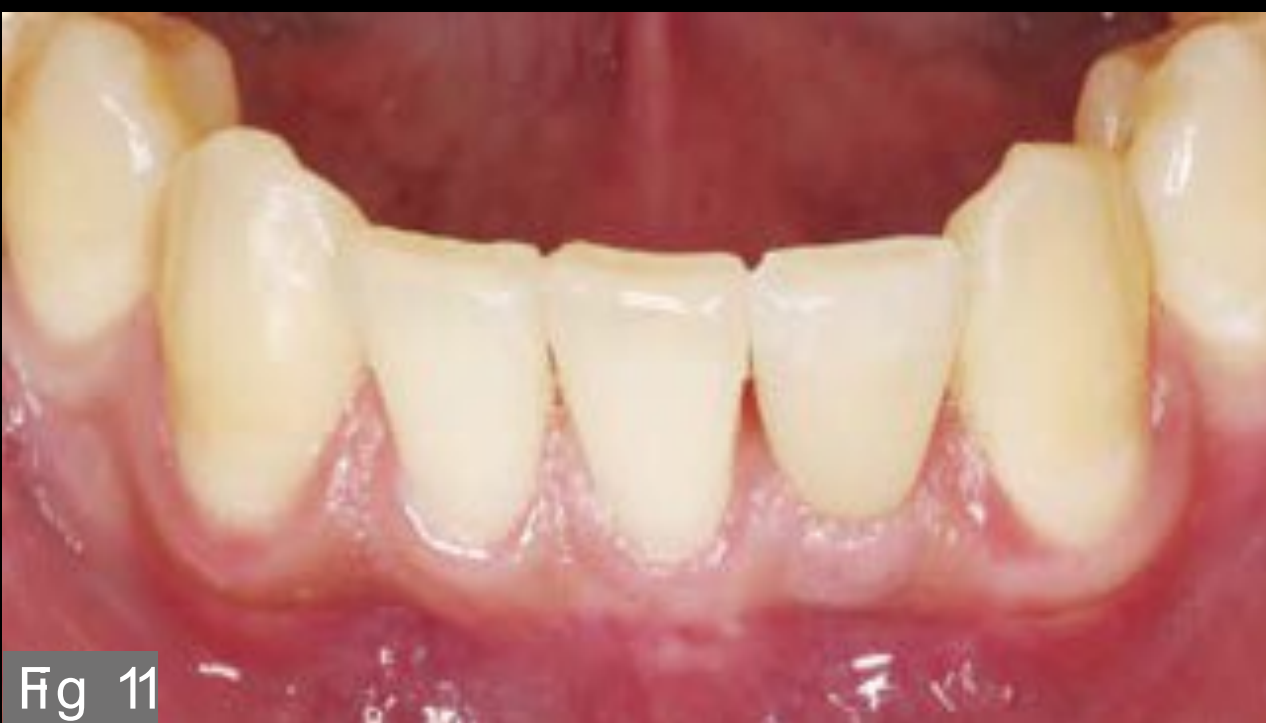

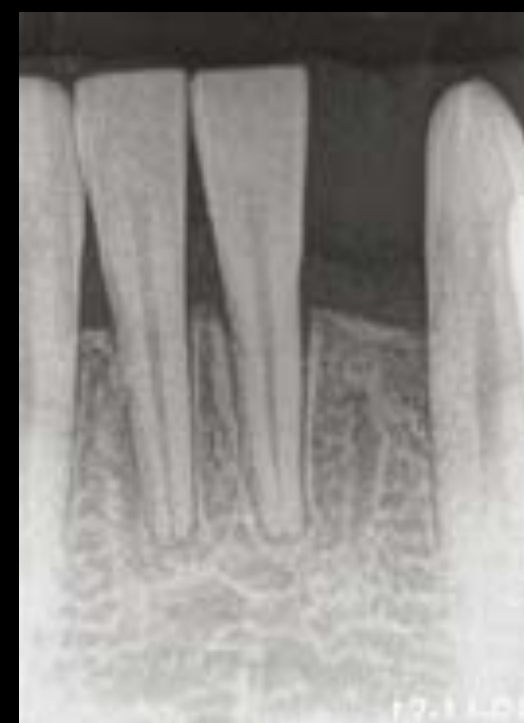

Fig 9. Posttreatment sectional CBCT images

Fig 10. Definitive implant restoration (frontal view)

Fig 11. Definitive implant restoration (occlusal view at 5 months)

Fig 12. Posttreatment periapical radiograph at 5 months

