

AnyOne external clinical case I

Dr. Jung Sam Lee

Case by. Dr. Jung Sam Lee

Fig 1.



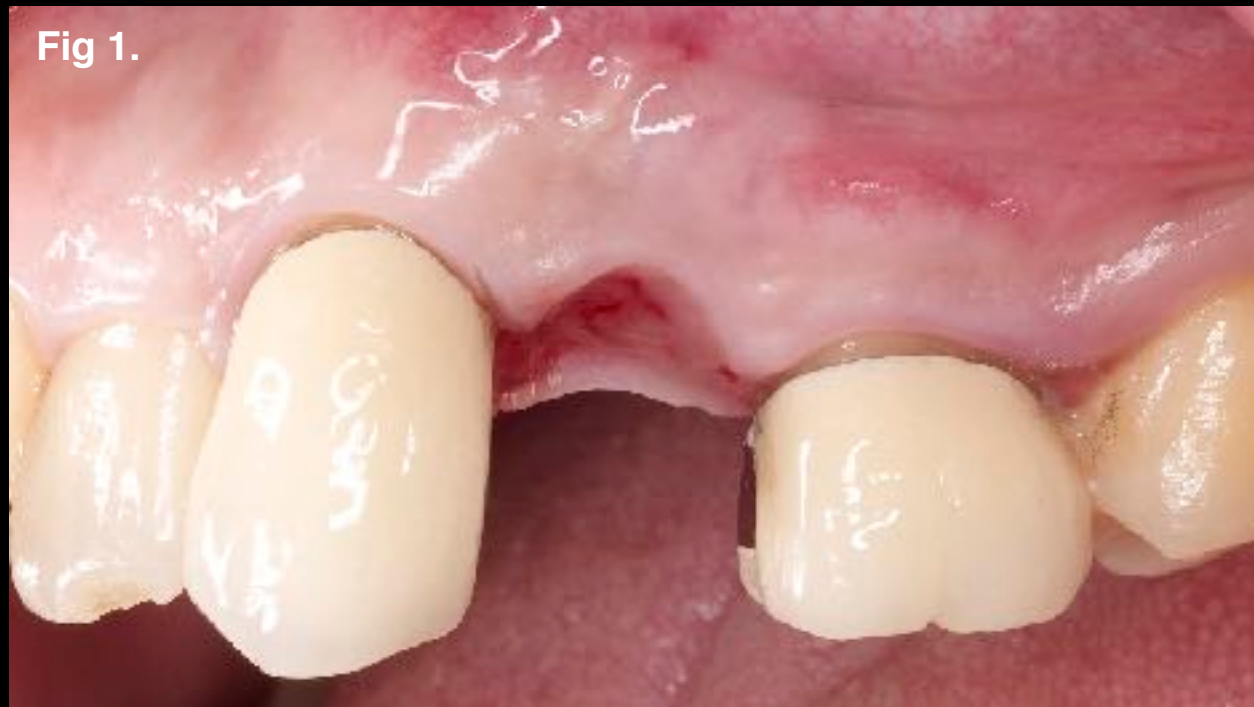

Case by. Dr. Jung Sam Lee



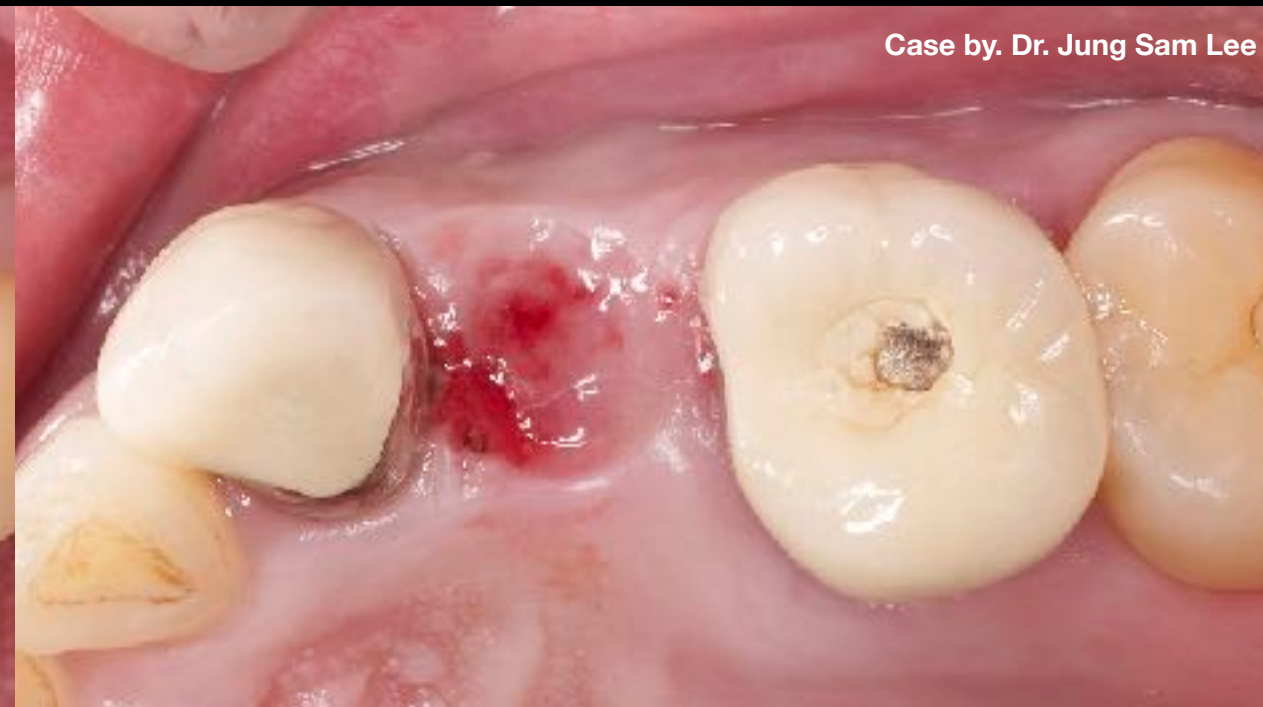

Fig 2.



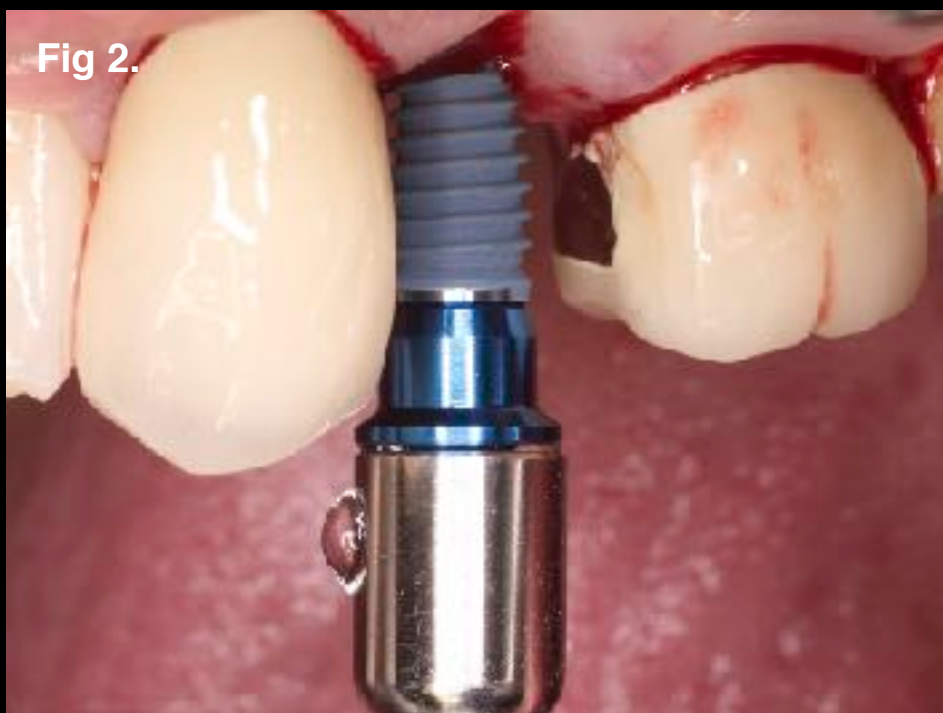

Fig 1. #24 Missing case (Buccal view)

Fig 2. AnyOne External 4.0 diameter 10mm length fixtur

Fig 3.



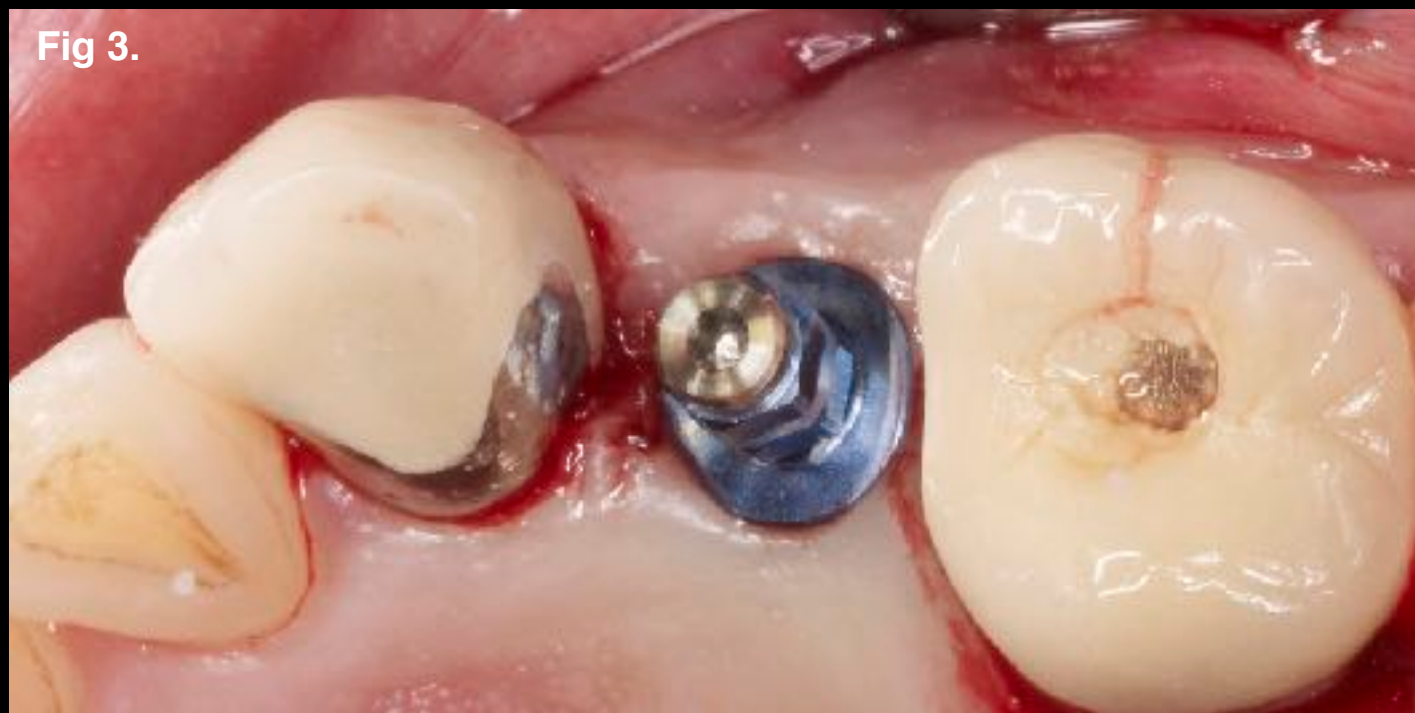

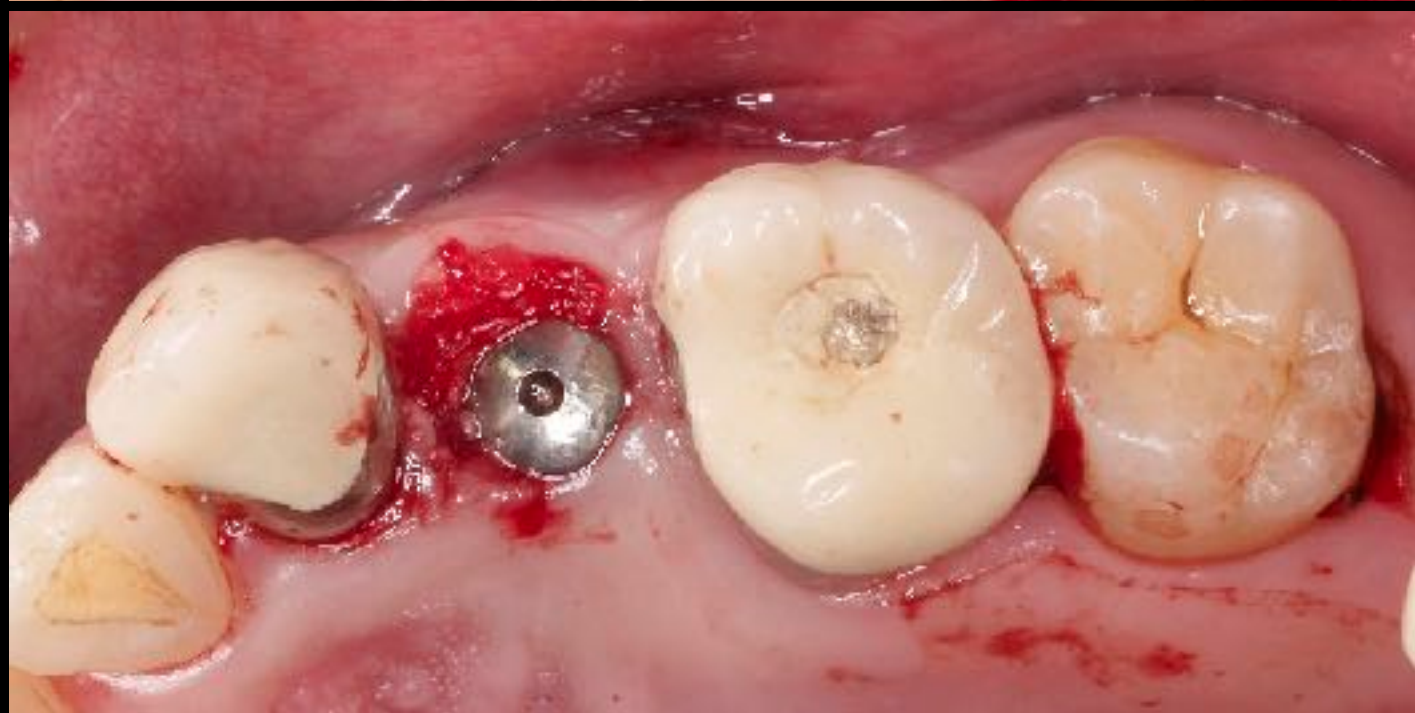

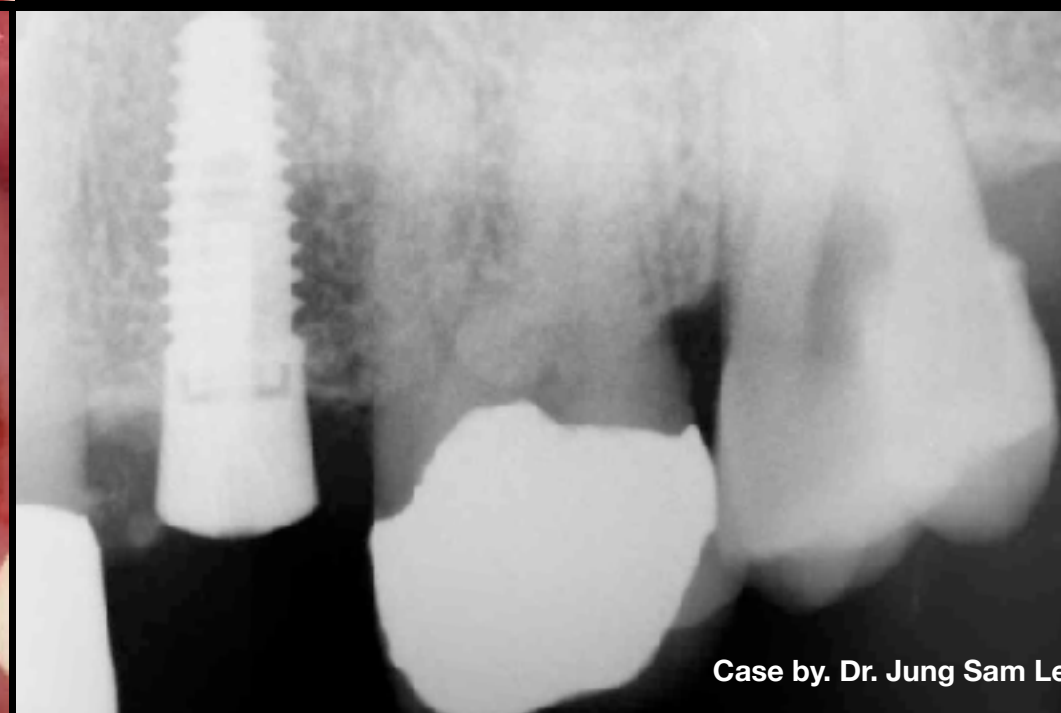

Case by. Dr. Jung Sam Lee

Fig 3. Clinical Photograph of the implant installation (One stage surgery), Intraoral radiograph after placing the healing abutment (One stage surgery)

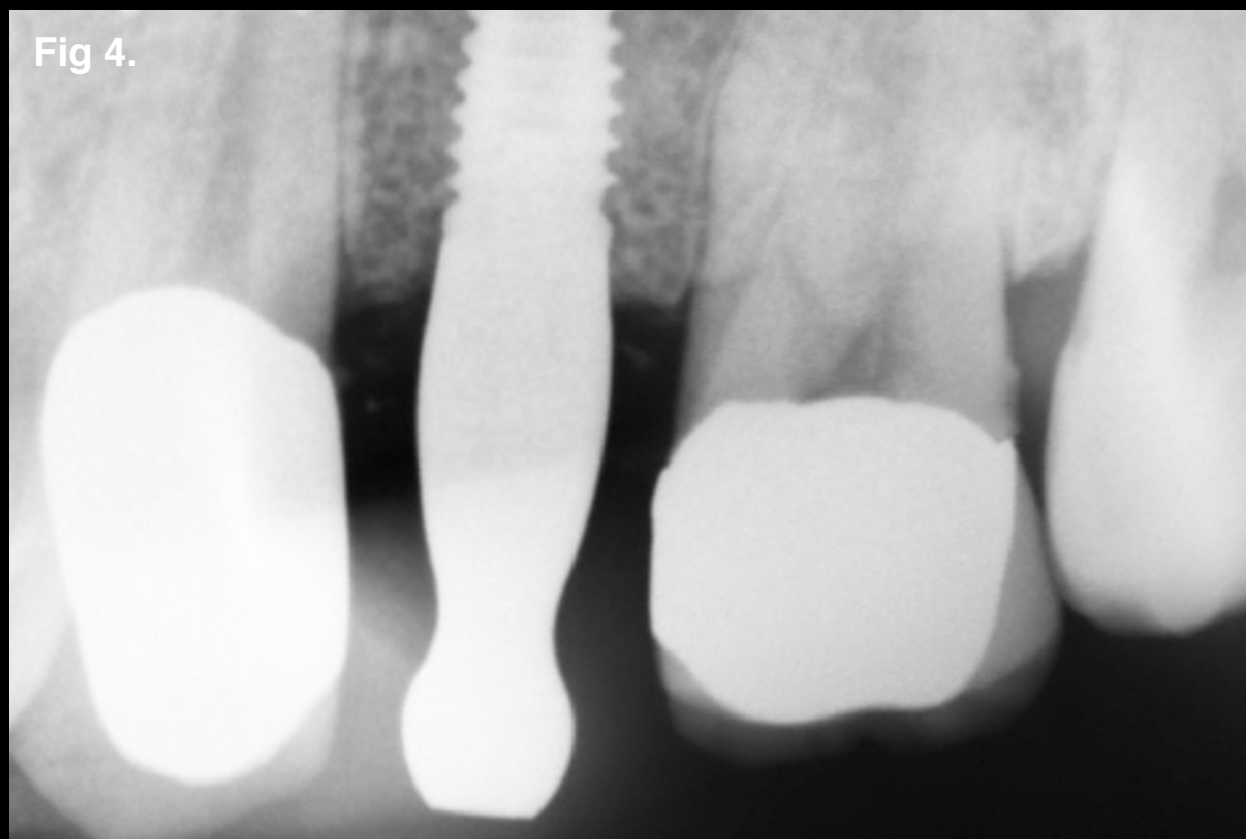

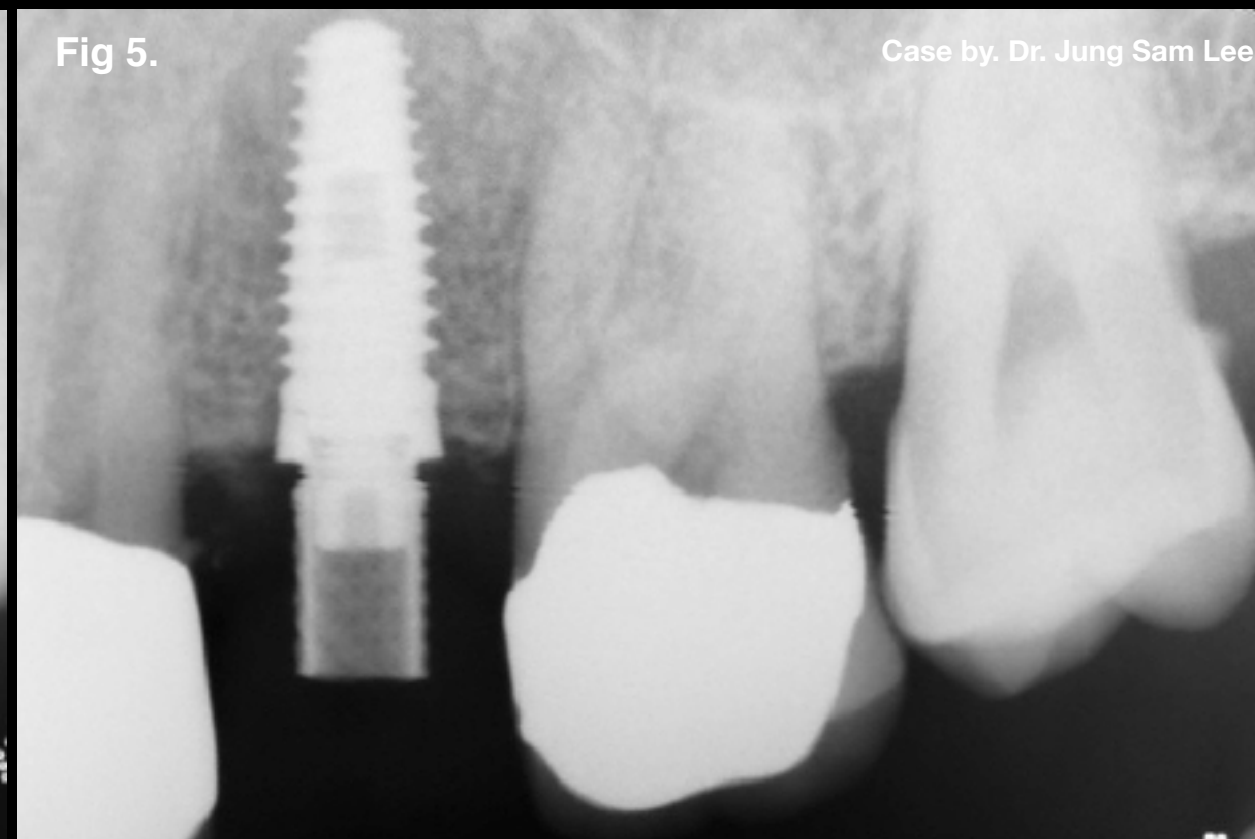

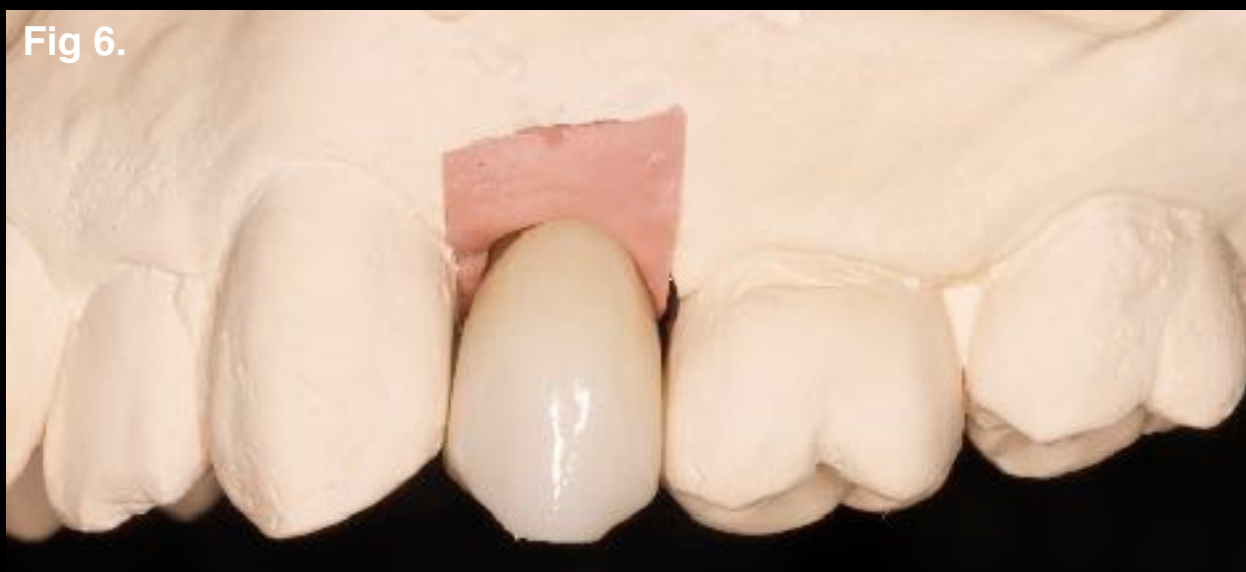

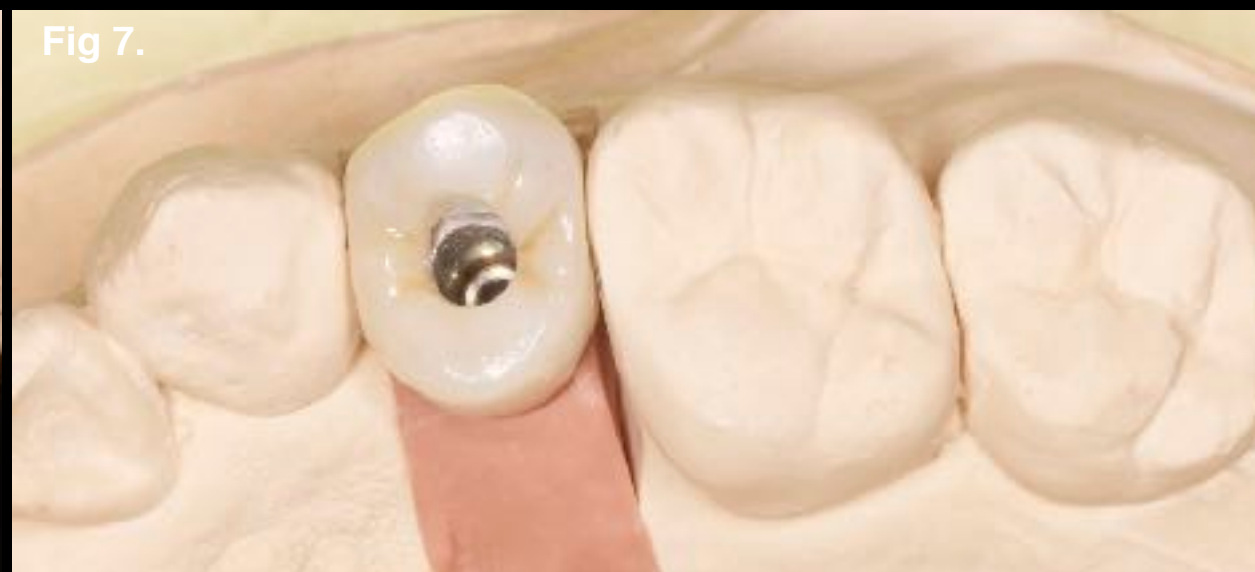

Fig 4. Transfer type Impression coping for provisionalization / Fig 5. Intra-oral radiograph after provisionalization
Fig 6. Final prosthesis in model (Buccal view) / Fig 7. Final prosthesis (Occusal view)

Fig 8.



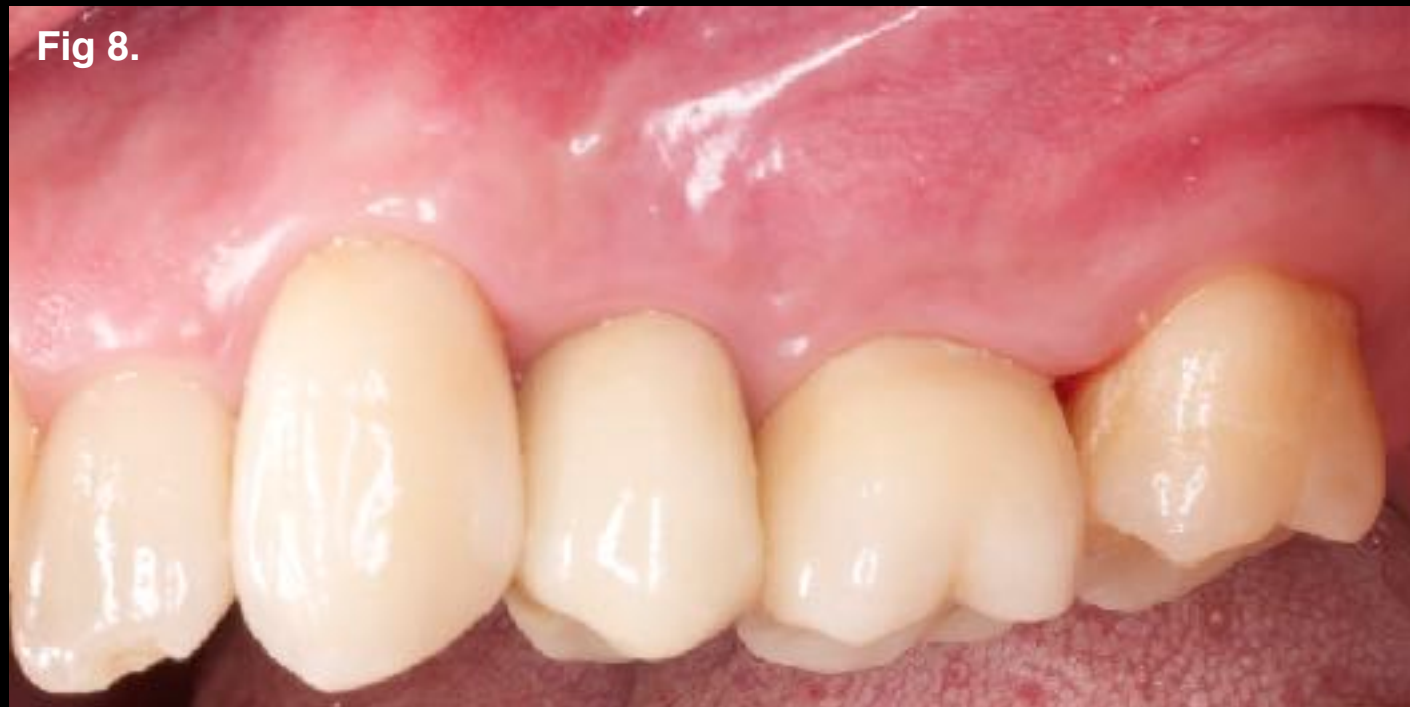

Fig 9.



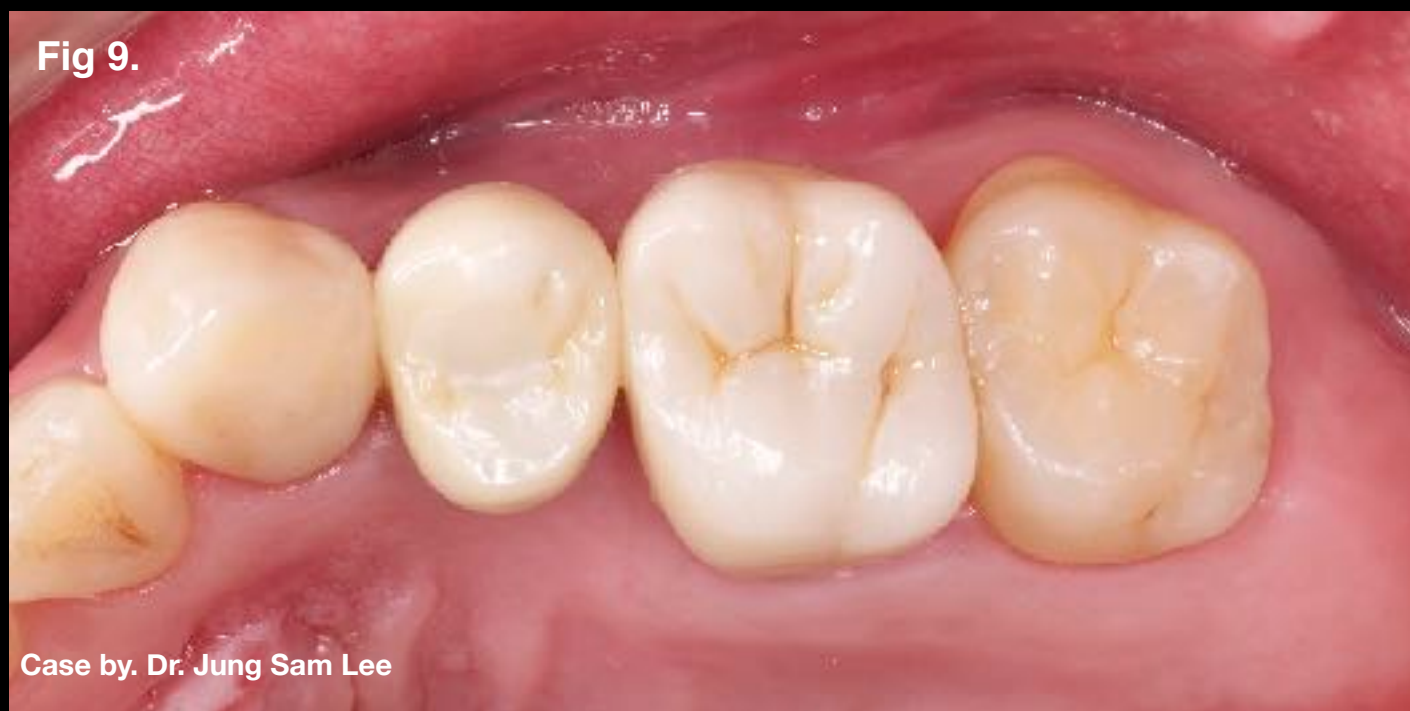

Case by. Dr. Jung Sam Lee

Fig 8. Clinical photograph after the final restoration (Buccal view)

Fig 9. Clinical photograph after the final restoration (Occusal view)

Fig 10.

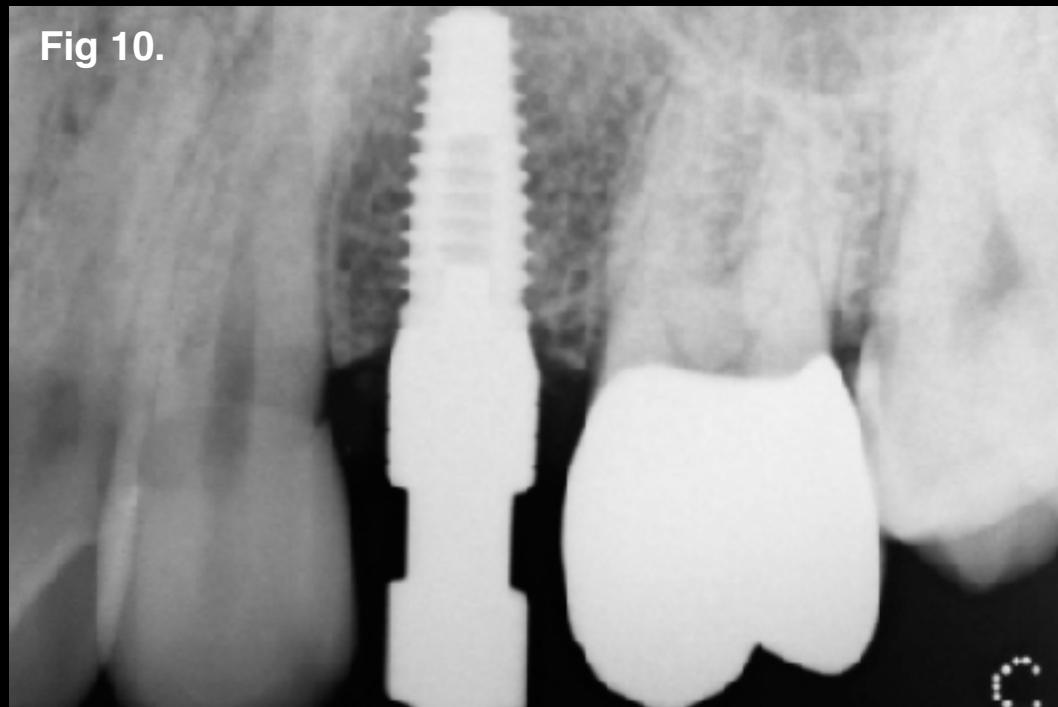

Fig 12.

Case by. Dr. Jung Sam Lee



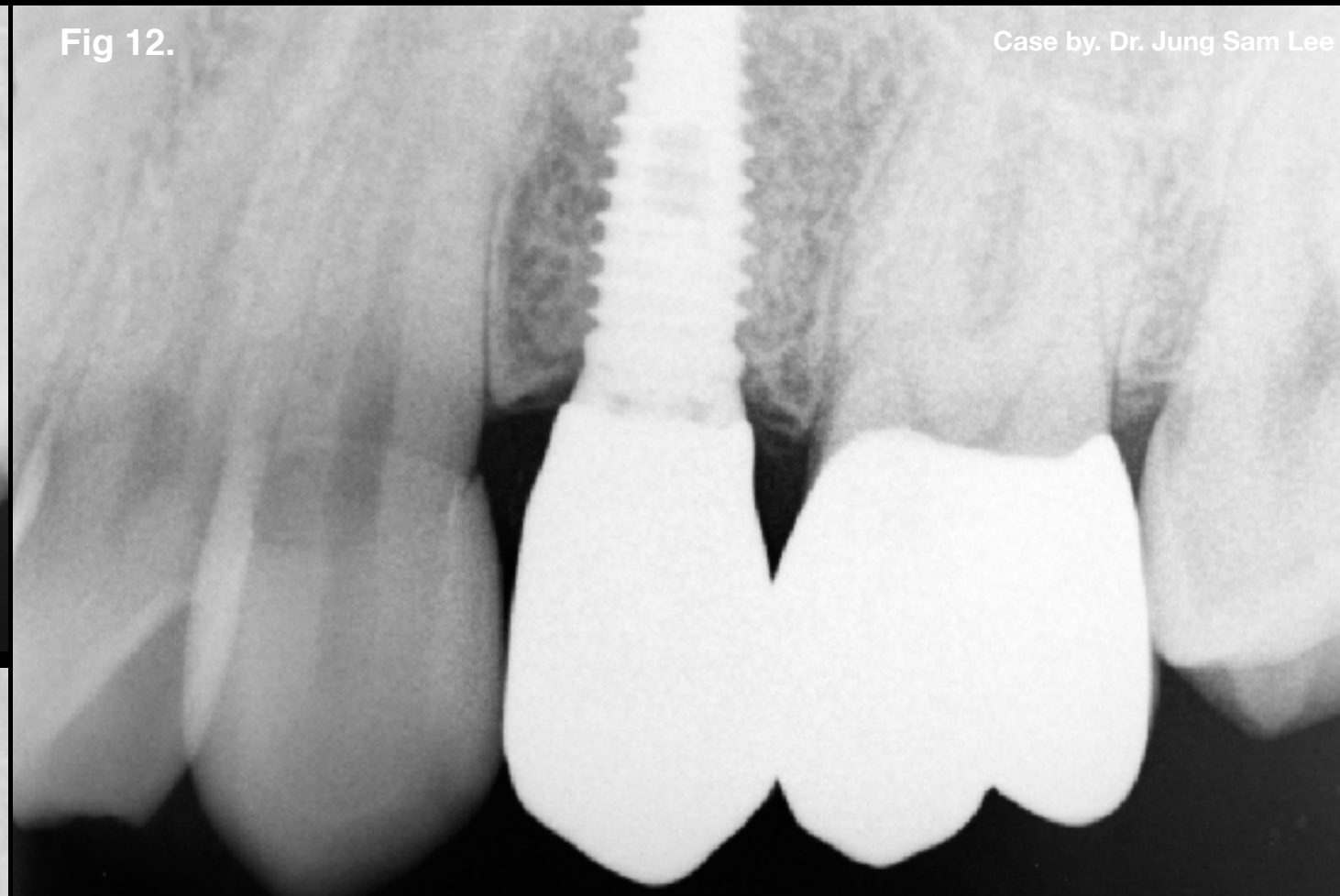

Fig 11.

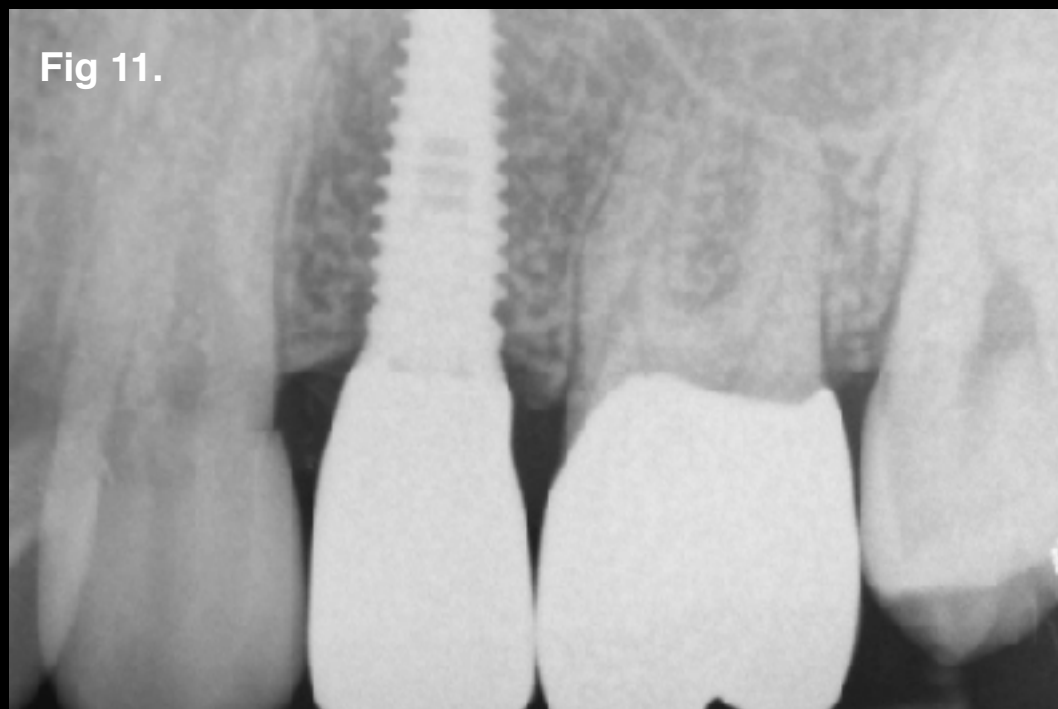

Fig 10. Pick up type impression coping final prosthesis

Fig 11. Intra-oral radiograph after final prosthesis

Fig 12. 5 years 5 months after surgery

