**AnyRidge Octa I Implant system
with Root membrane technique**

Dr. Seung Yeup Lee

Case by. Dr. Seung Yeup Lee

Case by. Dr. Seung Yeup Lee



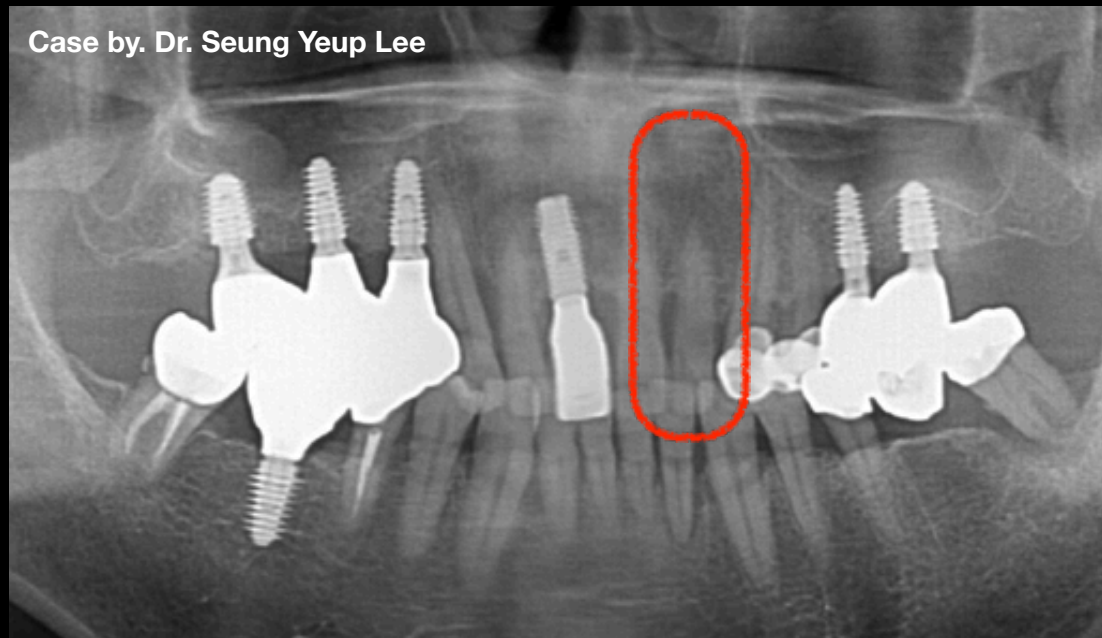

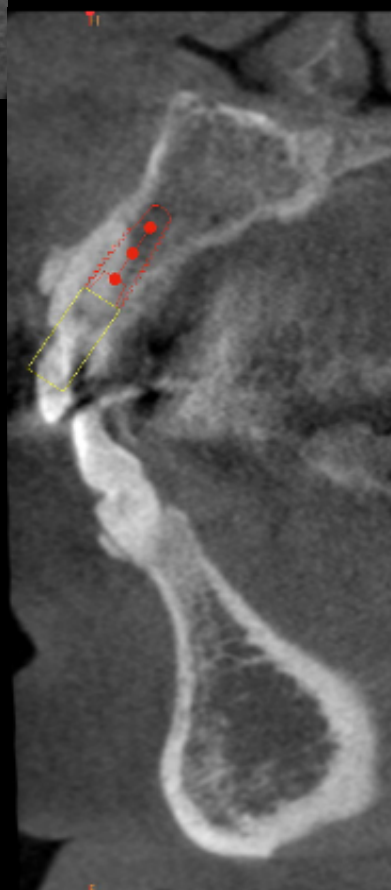

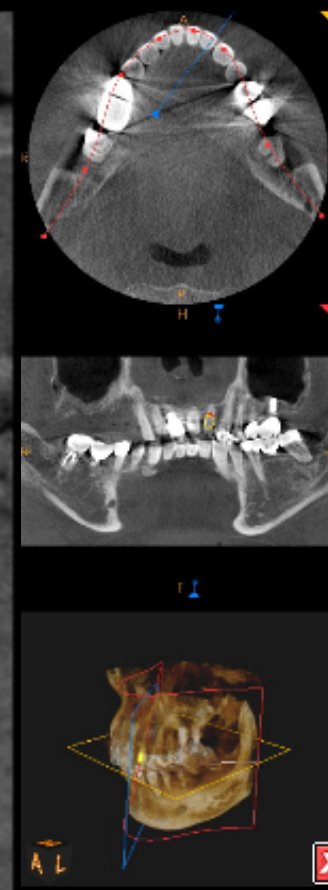

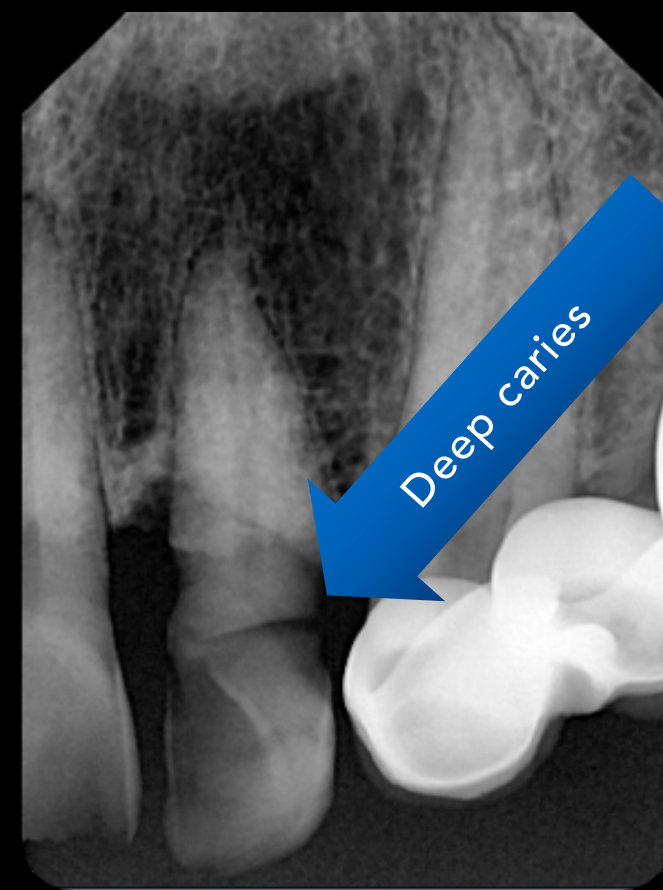

AnyRidge Octa I Implant system with Root membrane technique

ITV 50Ncm, ISQ 75

Case by. Dr. Seung Yeup Lee

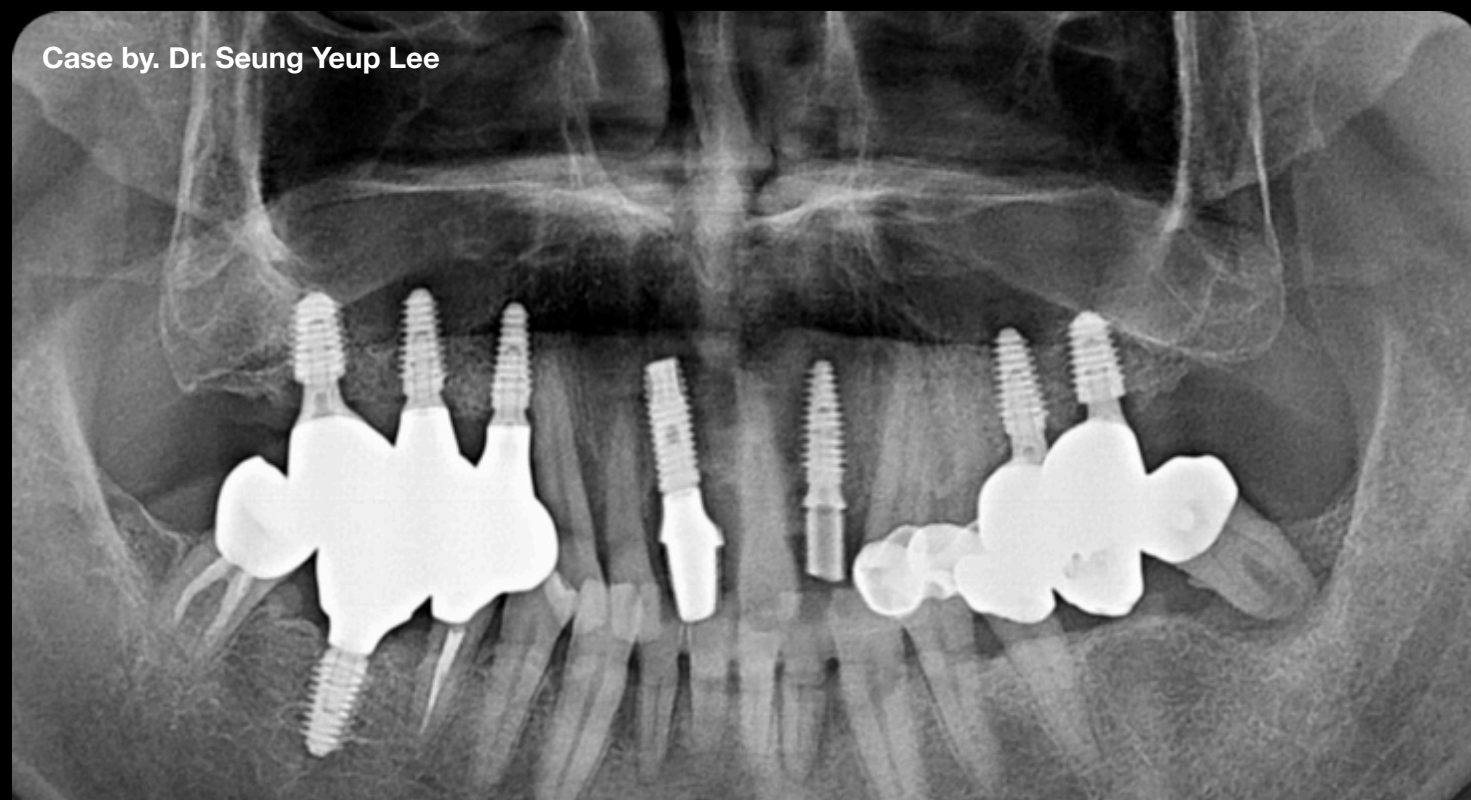

AnyRidge OctaOne 4.1x11.5

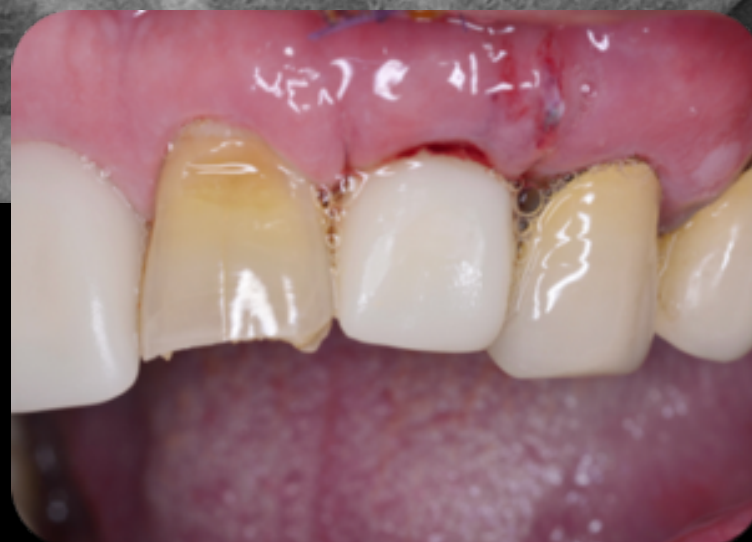

AnyRidge Octa I Implant system with Root membrane technique

Immediate implant placement



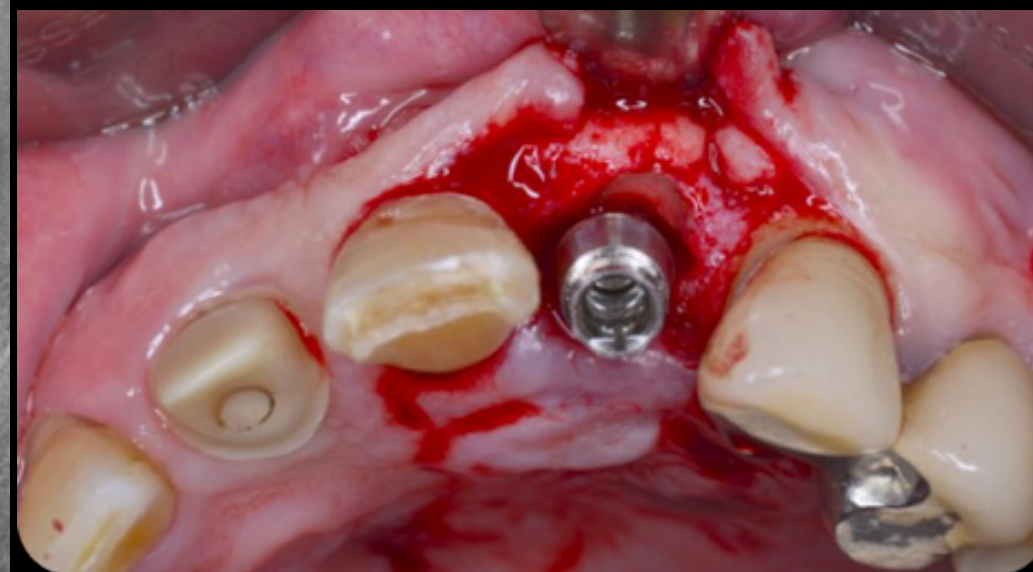

Temporary Restoration with Temporary cylinder



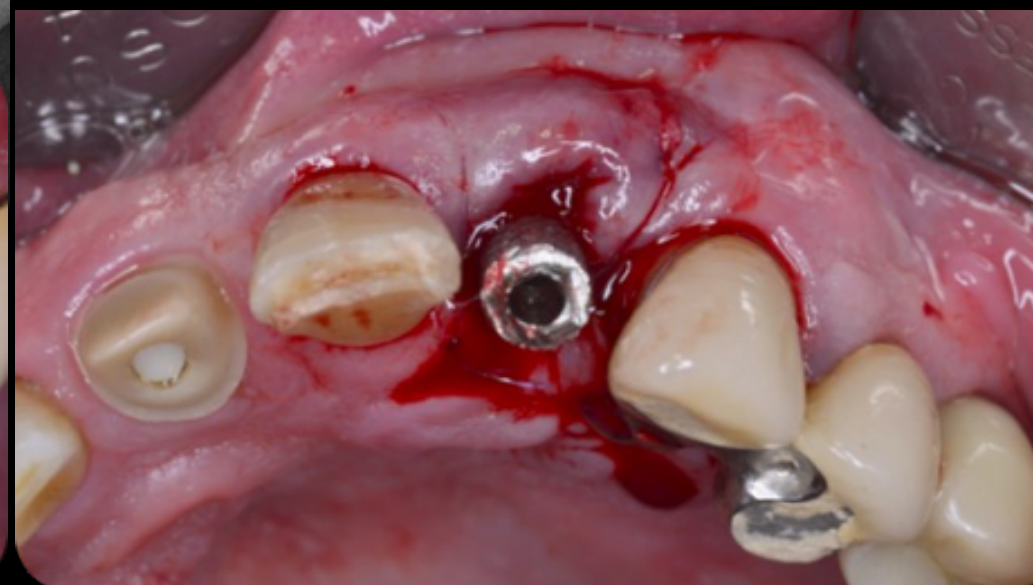

Case by. Dr. Seung Yeup Lee



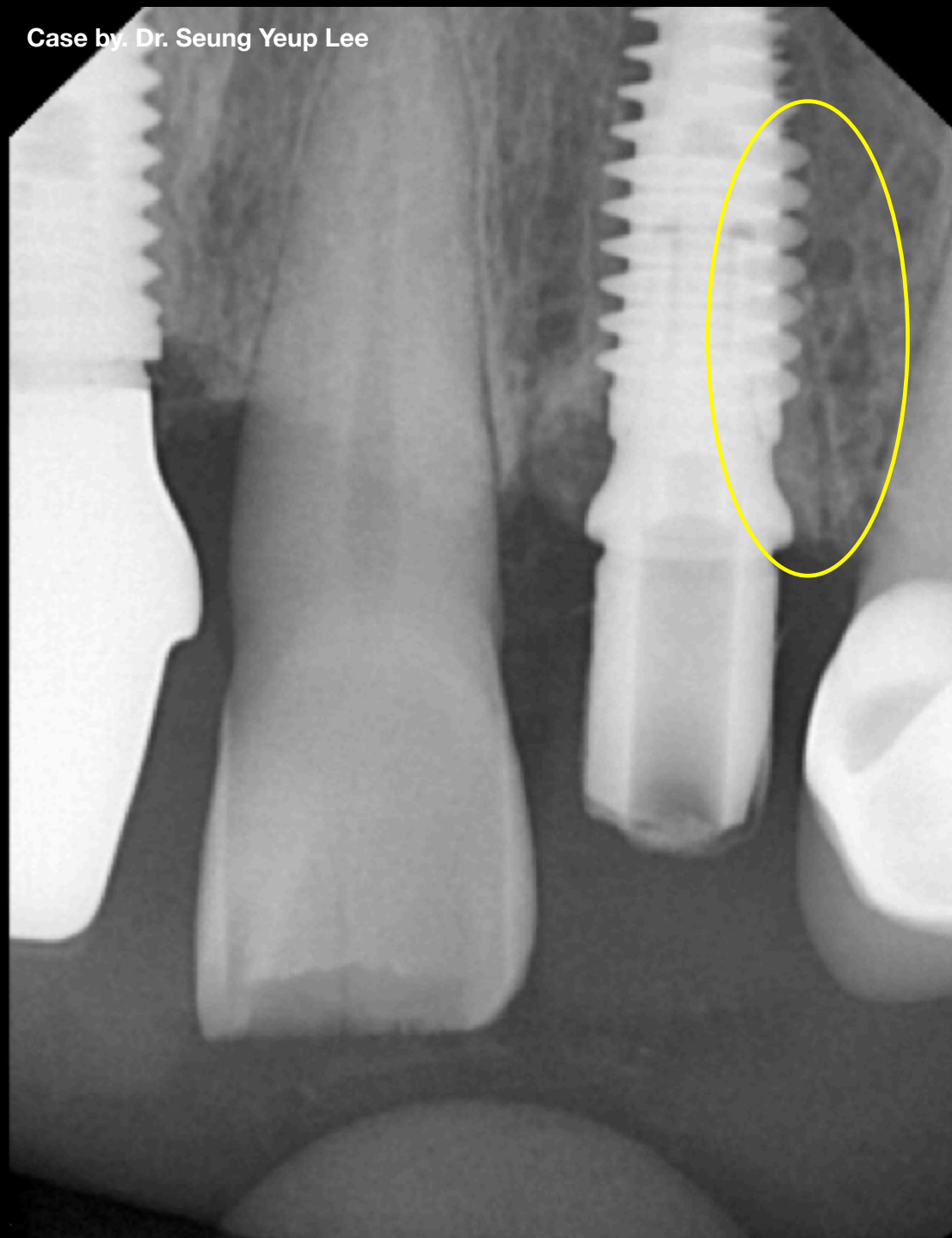

AnyRidge Octa I Implant system with Root membrane technique



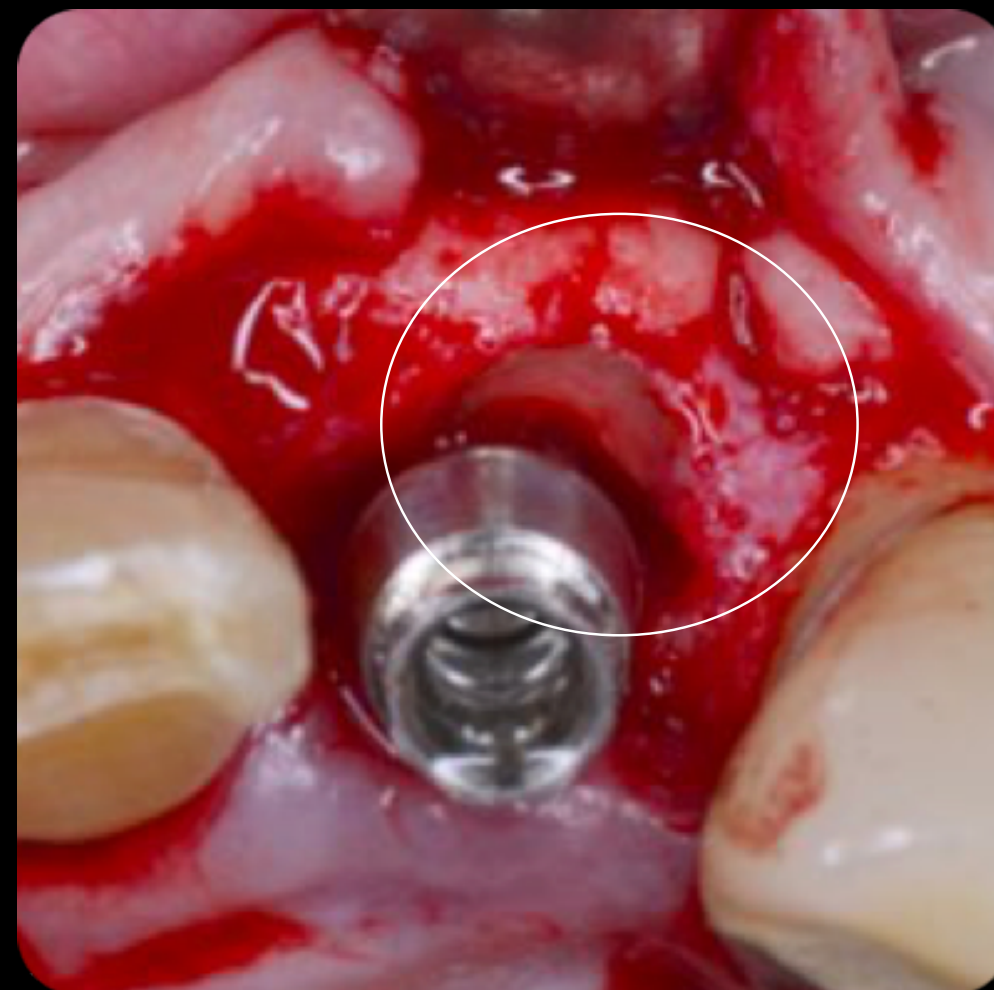

"Root Membrane technique"

"Socket Shield technique"

"Root Submergence technique"

"Partial Extraction Therapy"

Case by. Dr. Seung Yeup Lee



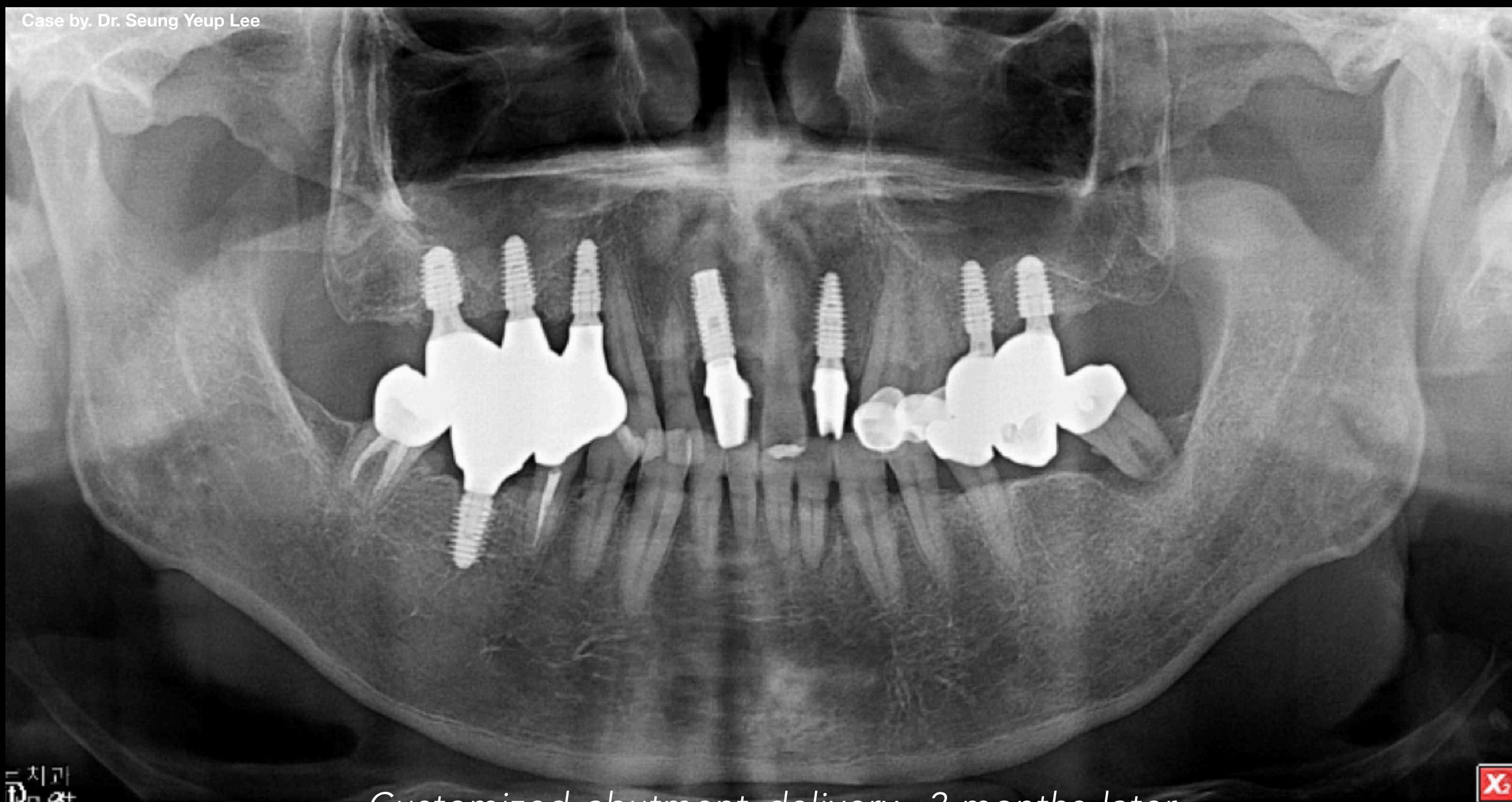

Customized abutment delivery, 2 months later

AnyRidge Octa I Implant system with Root membrane technique

Case by. Dr. Seung Yeup Lee



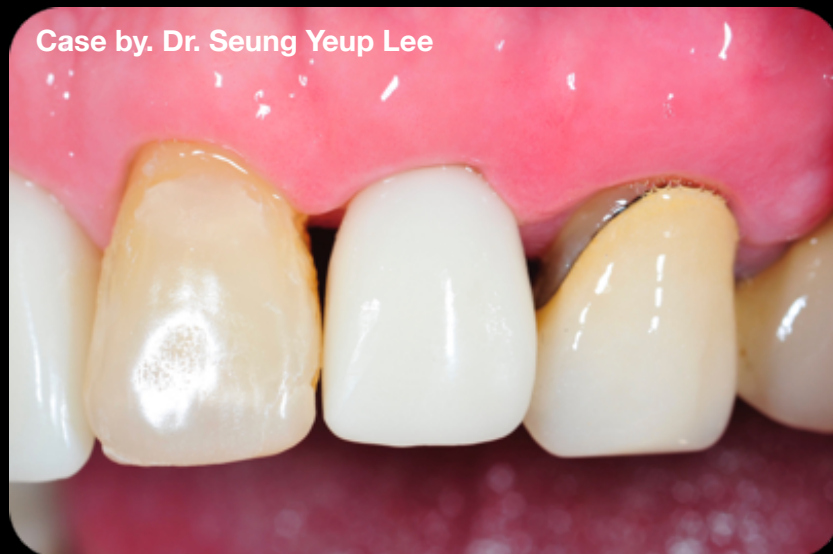

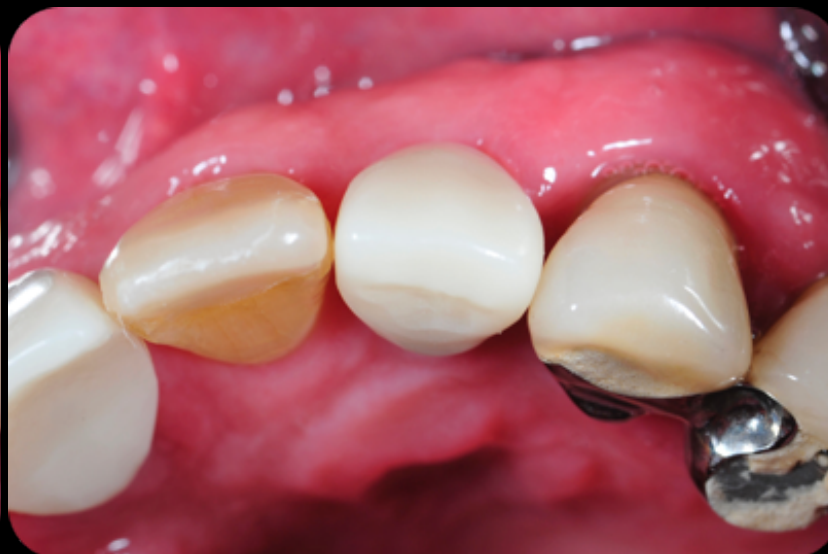

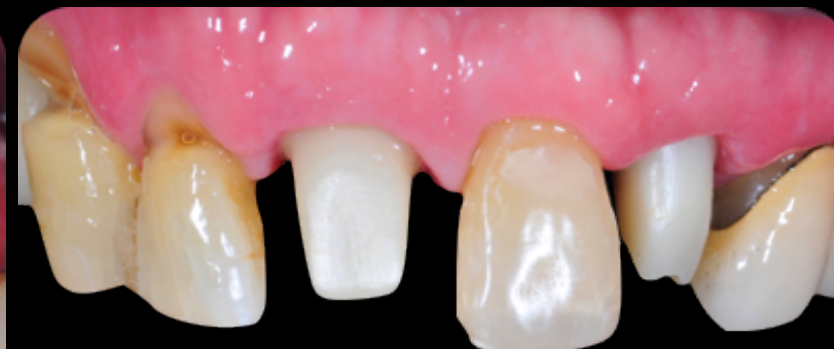

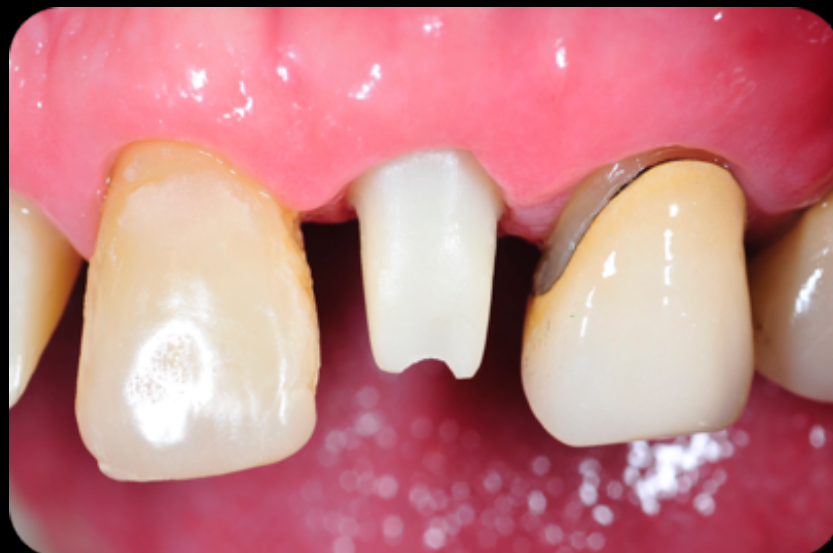

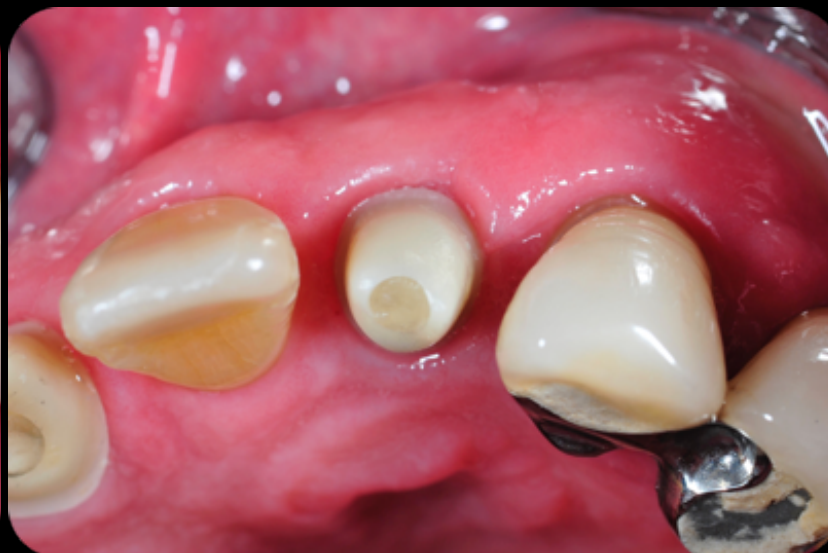

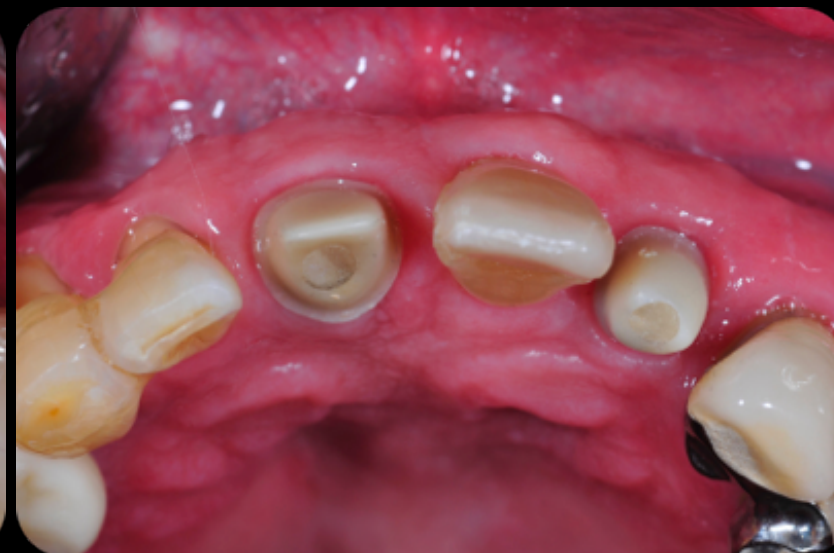

Customized abutment delivery, 2 months later

AnyRidge Octa I Implant system with Root membrane technique

Case by. Dr. Seung Yeup Lee



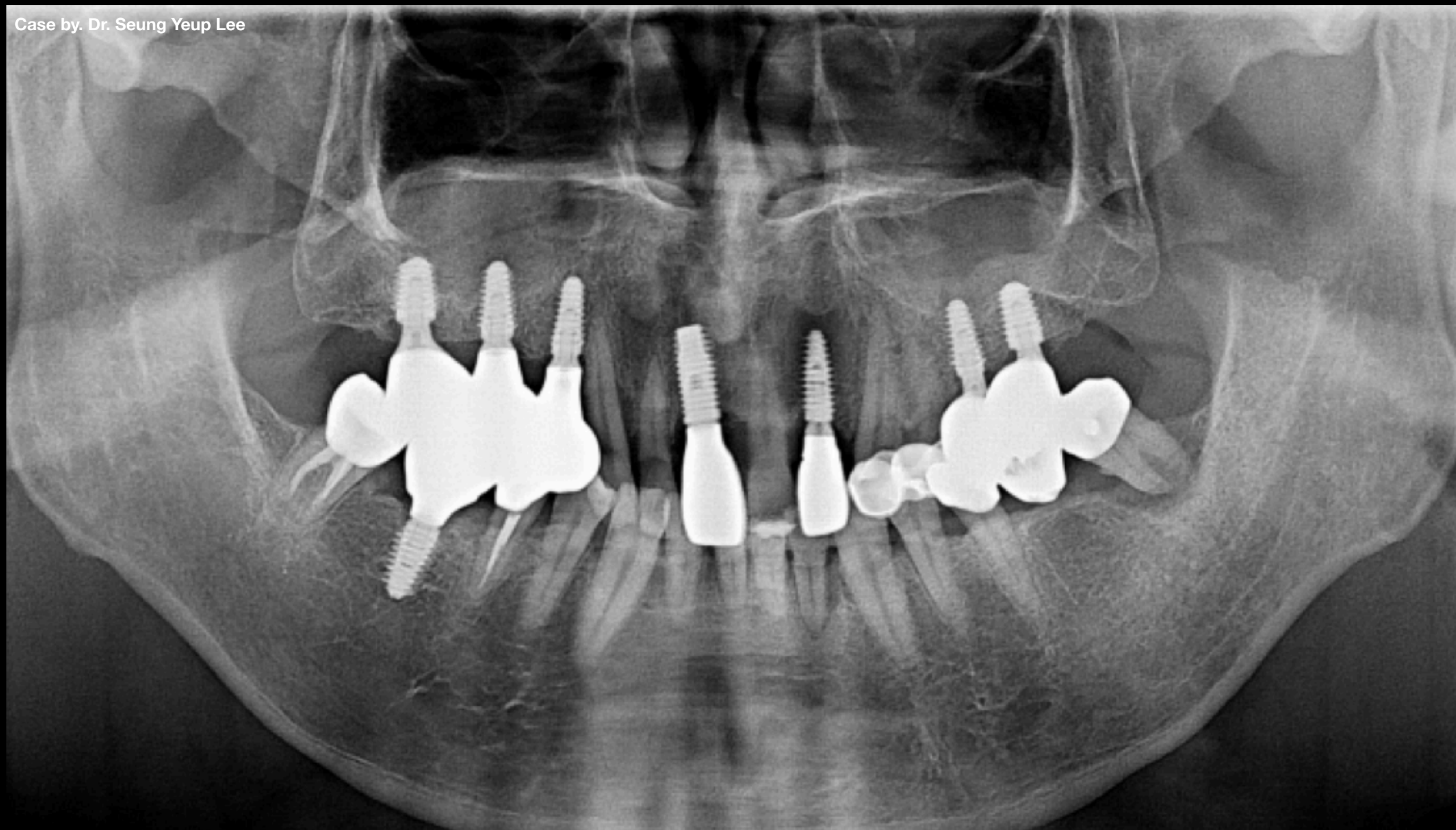

AnyRidge Octa I Implant system with Root membrane technique

3 months later, final restoration was delivered.

Case by. Dr. Seung Yeup Lee



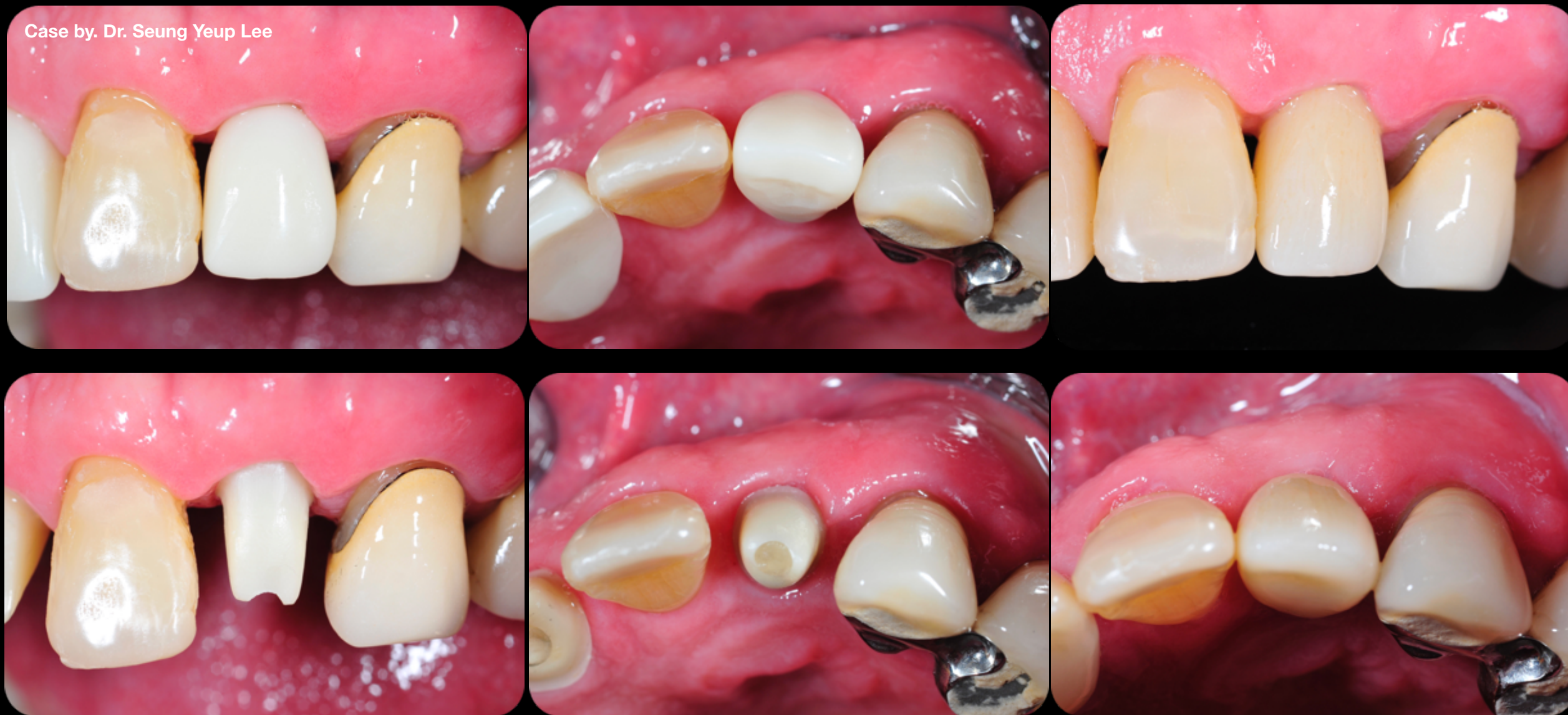

Monolithic Full Zirconia Crown with Zirconia Customized Abutment

AnyRidge Octa I Implant system with Root membrane technique

Case by. Dr. Seung Yeup Lee



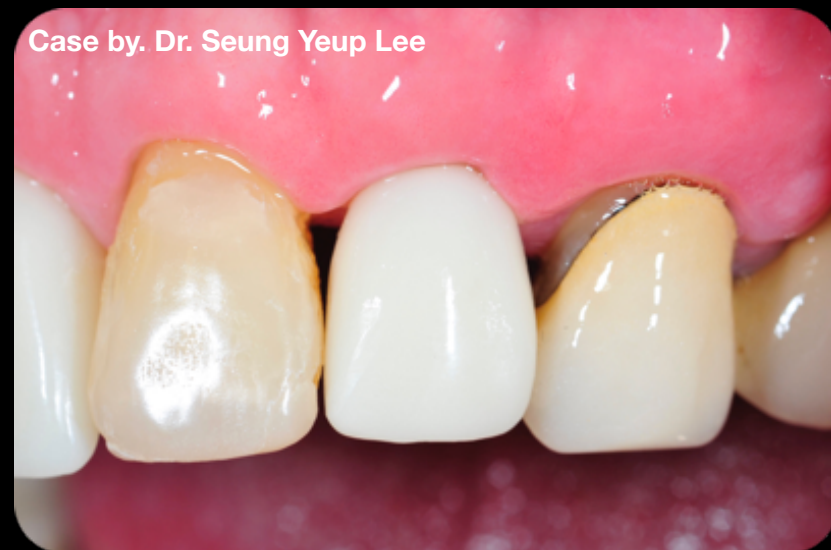

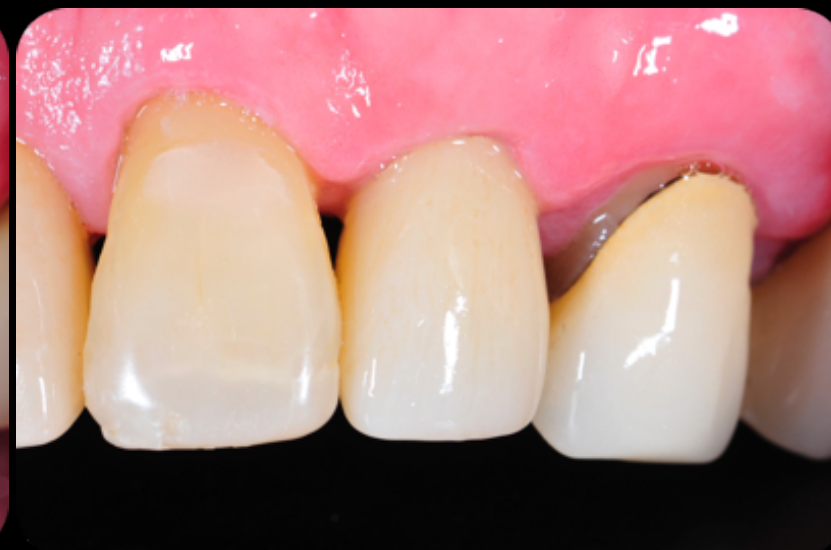

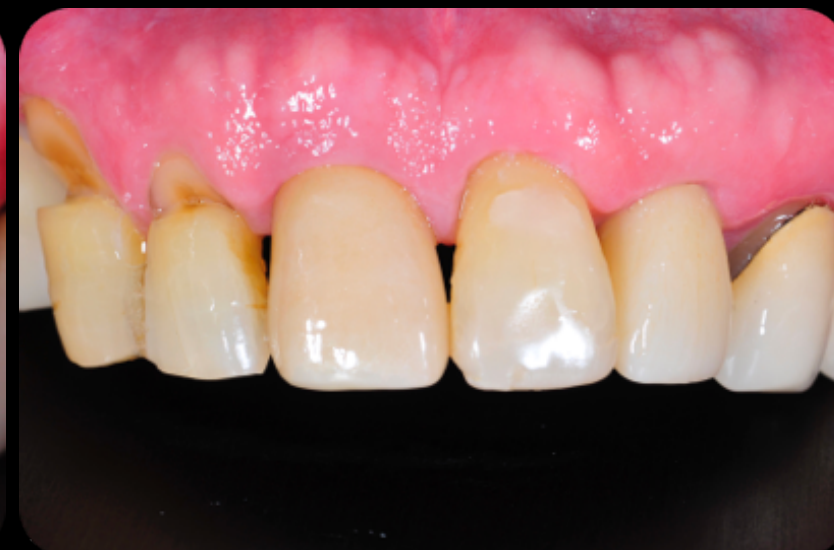

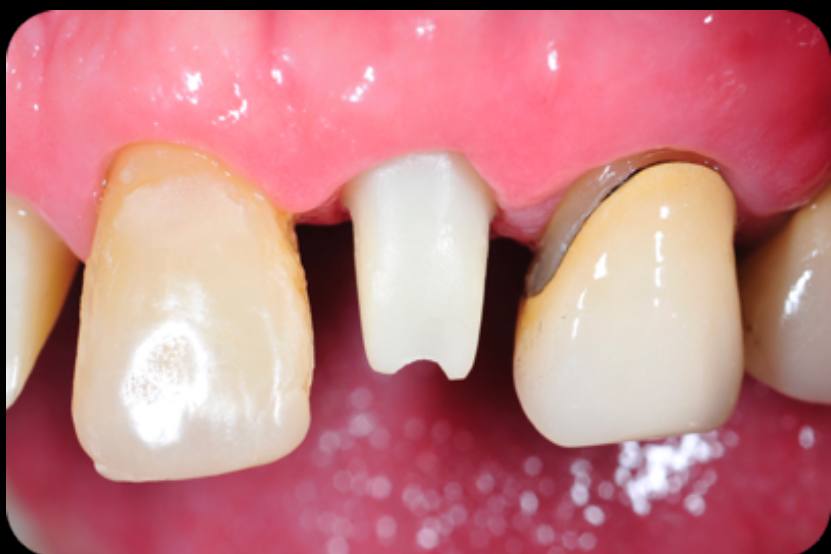

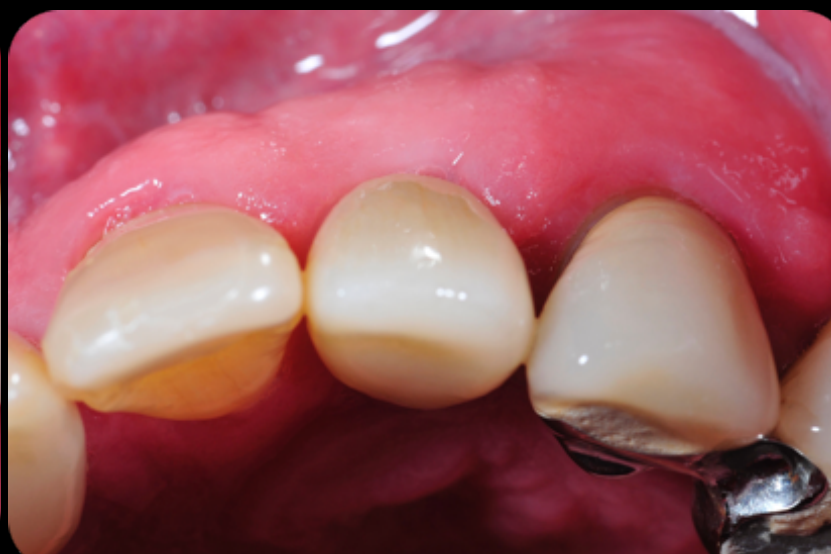

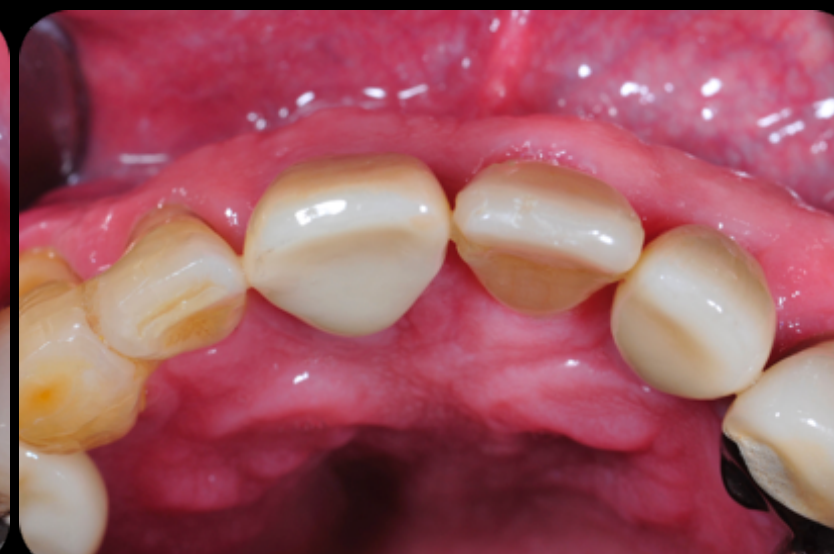

20180218

7 months f/u, 20180913

AnyRidge Octa I Implant system with Root membrane technique

Case by. Dr. Seung Yeup Lee



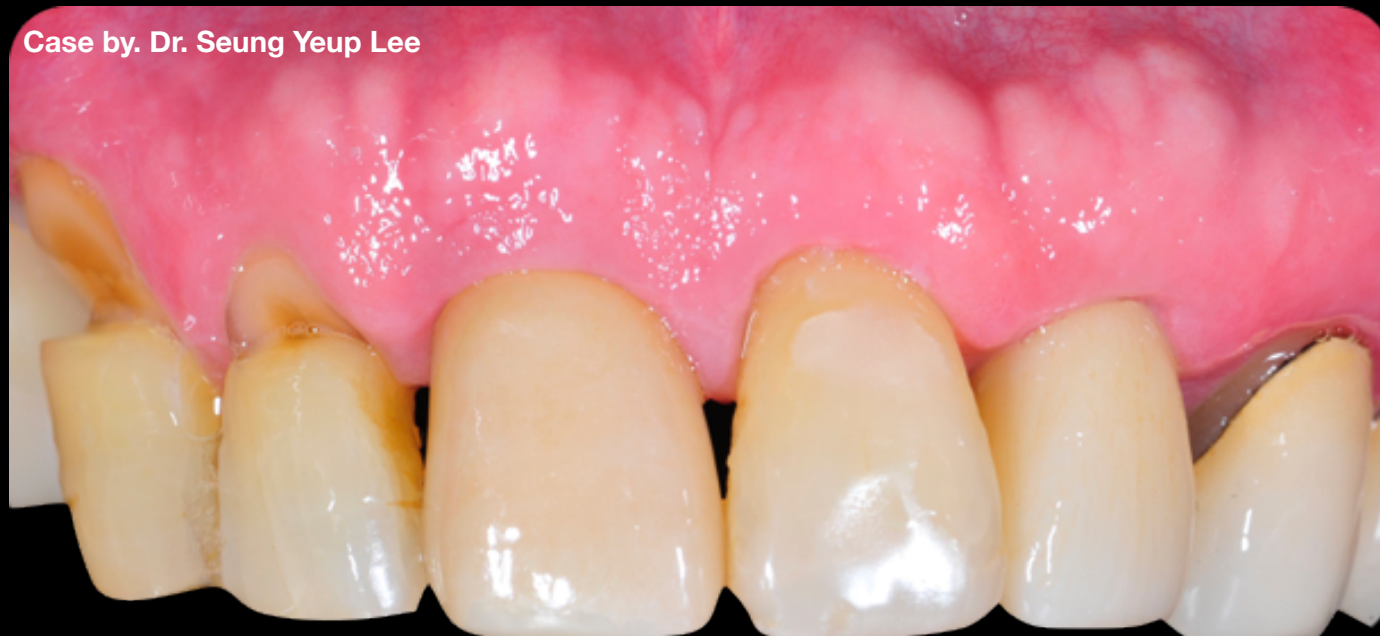

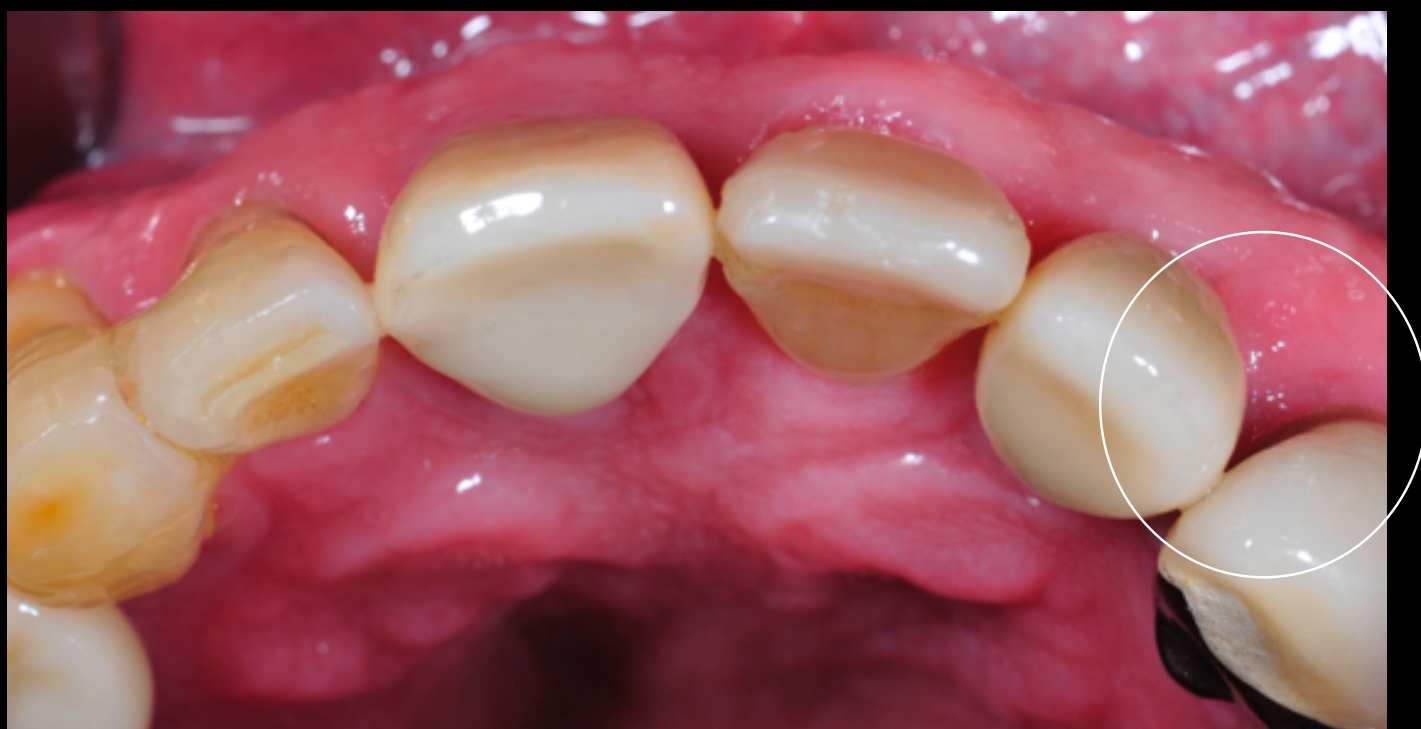

7 months f/u, 20180913

AnyRidge Octa I Implant system with Root membrane technique

Case by. Dr. Seung Yeup Lee



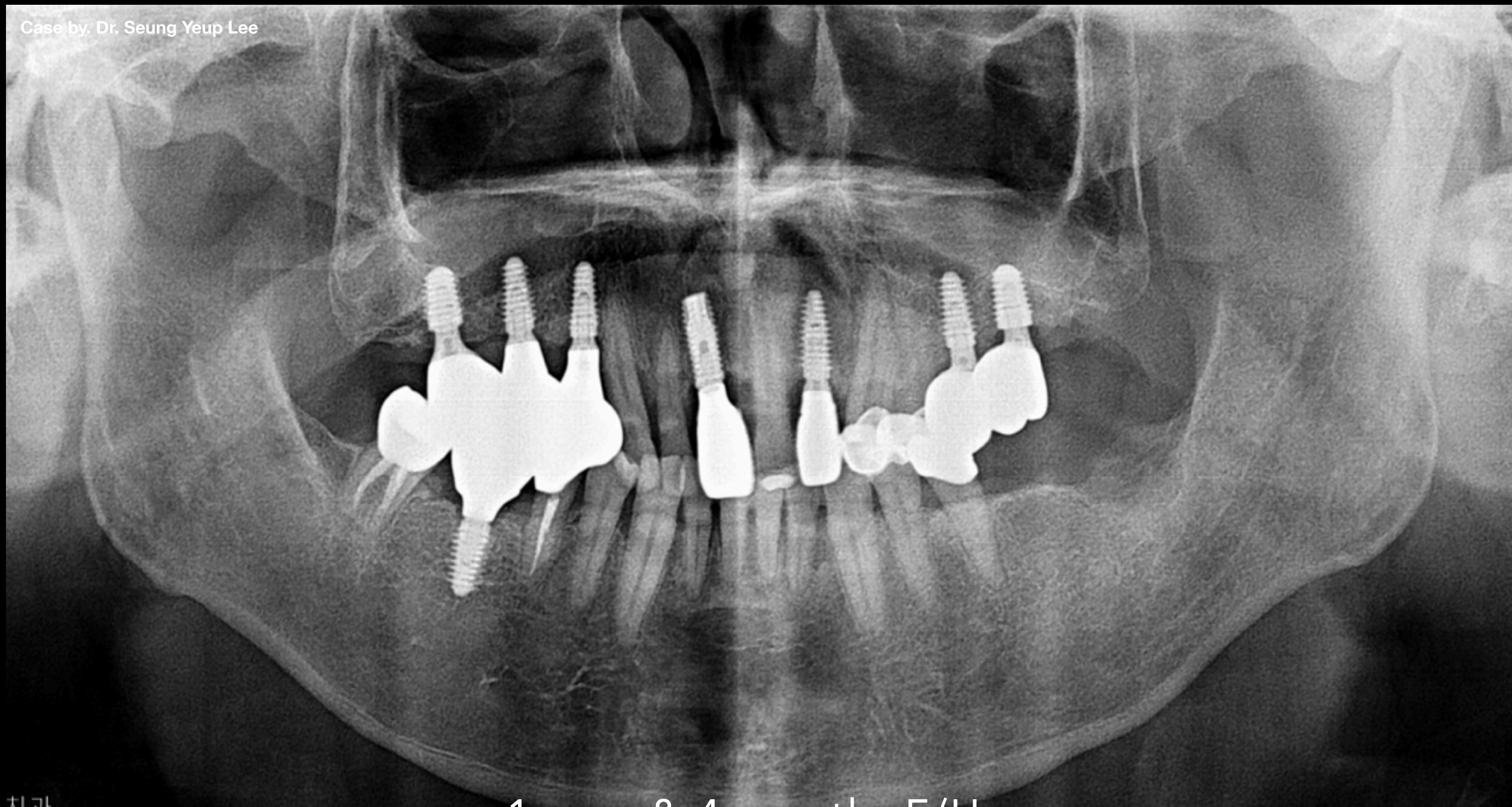

1 year & 4 months F/U

AnyRidge Octa I Implant system with Root membrane technique

Case by. Dr. Seung Yeup Lee



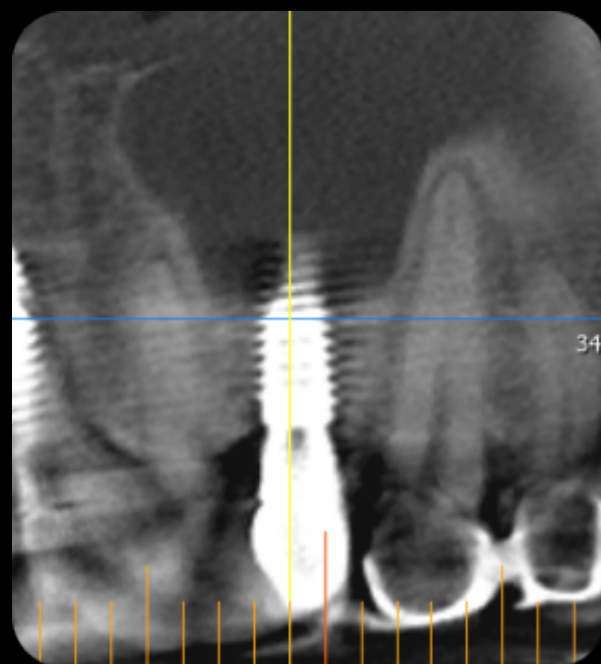

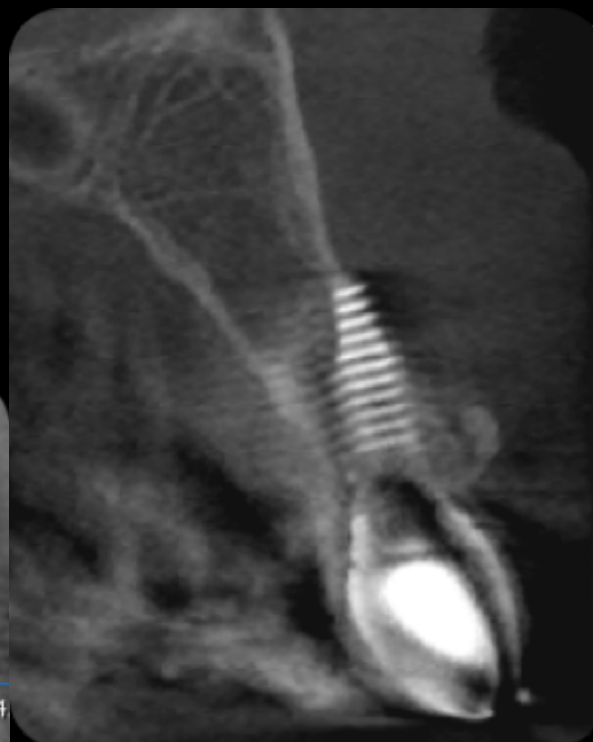

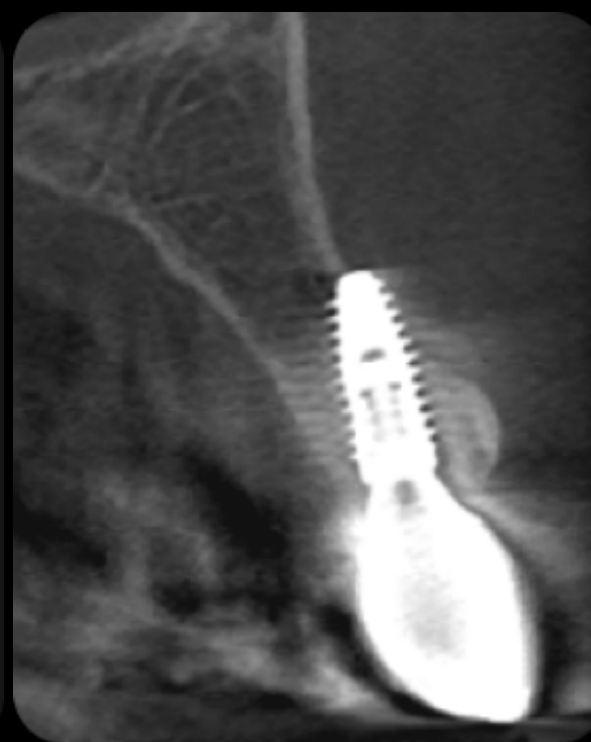

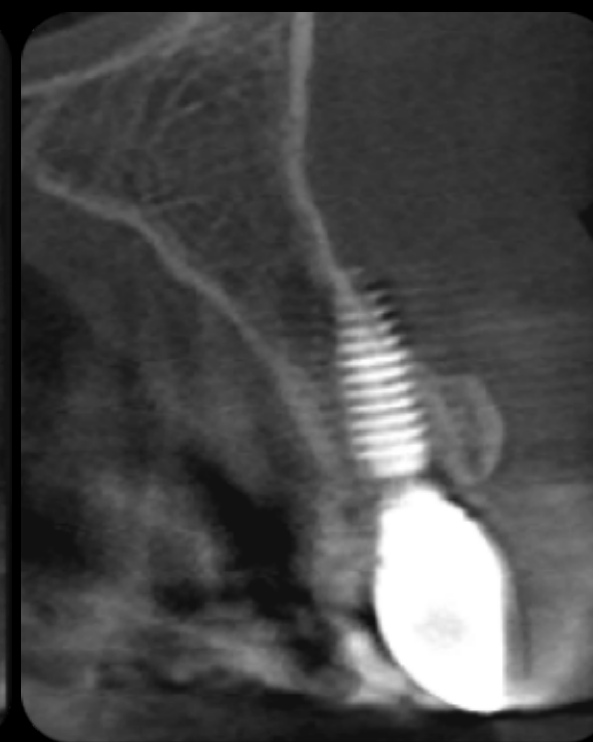

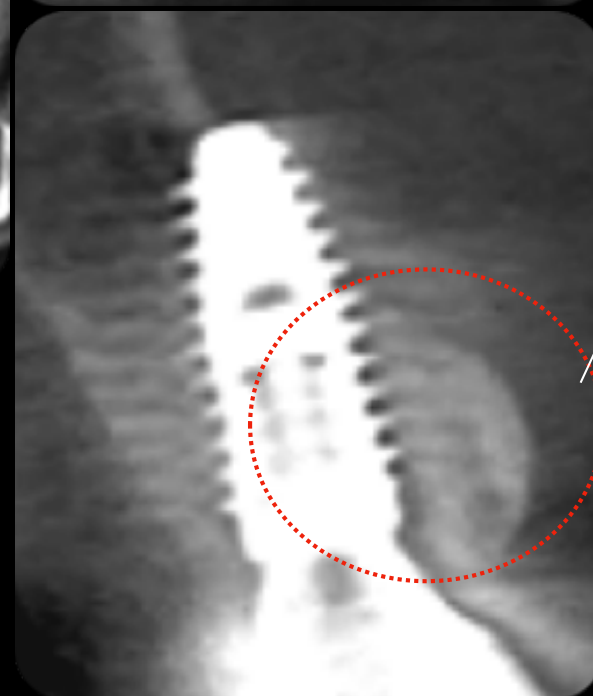

"Root Membrane technique"

1 year & 4 months F/U

AnyRidge Octa I Implant system with Root membrane technique

