

**GBR with i-Gen membrane on
aesthetic area**

Dr. Laurent Sers

Case by. Dr. Laurent Sers

Case by. Dr. Laurent Sers



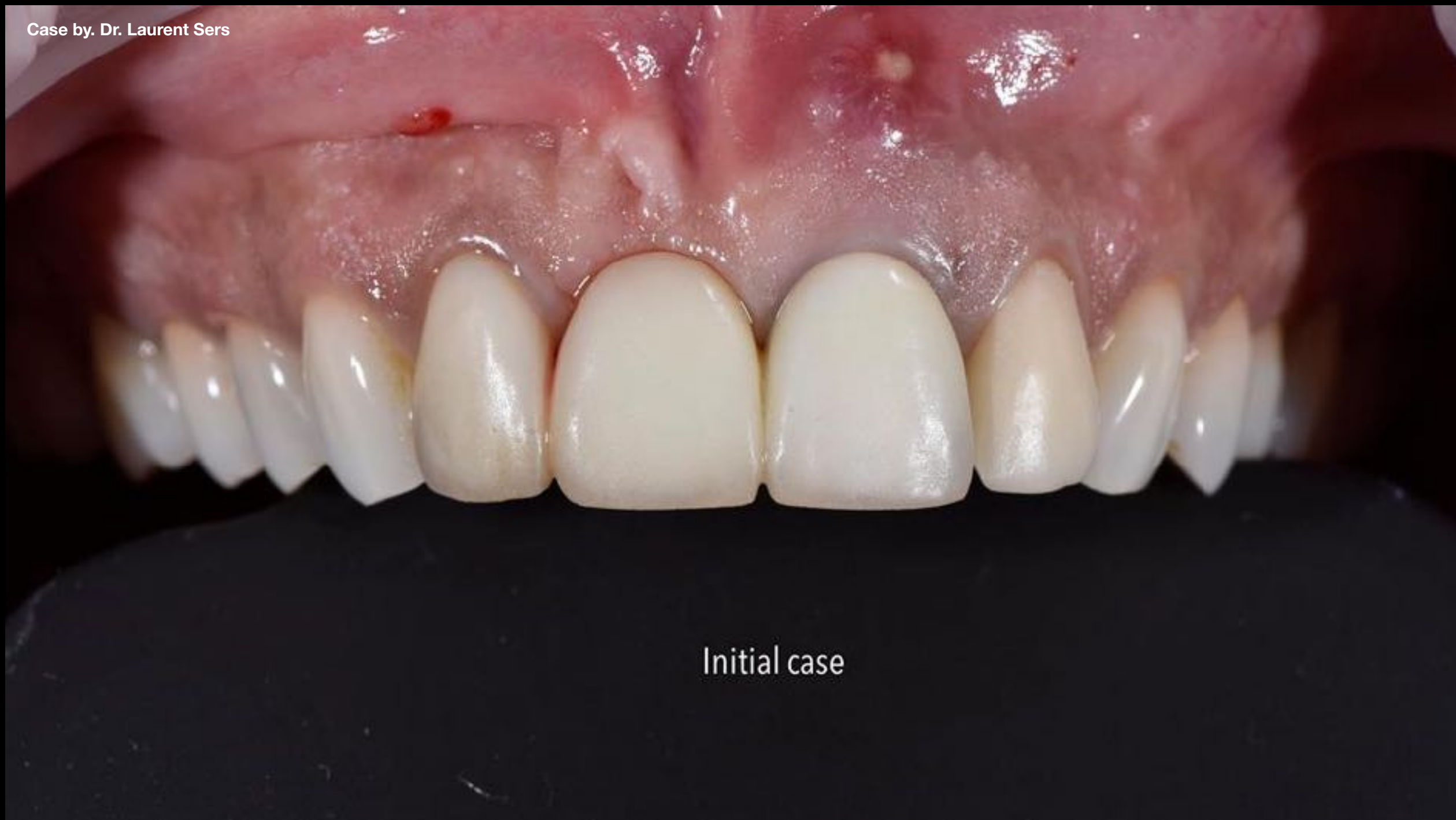

Initial case

**Case of GBR with I Gen membran on aesthetic area. Remove the Igen membran after 4 months replaced by CTG with tunnel technic and minimal invasive approach. Noted the increase ISQ value after 4 months.
Definitive restoration arrives soon.
Great tool...**

Case by. Dr. Laurent Sers



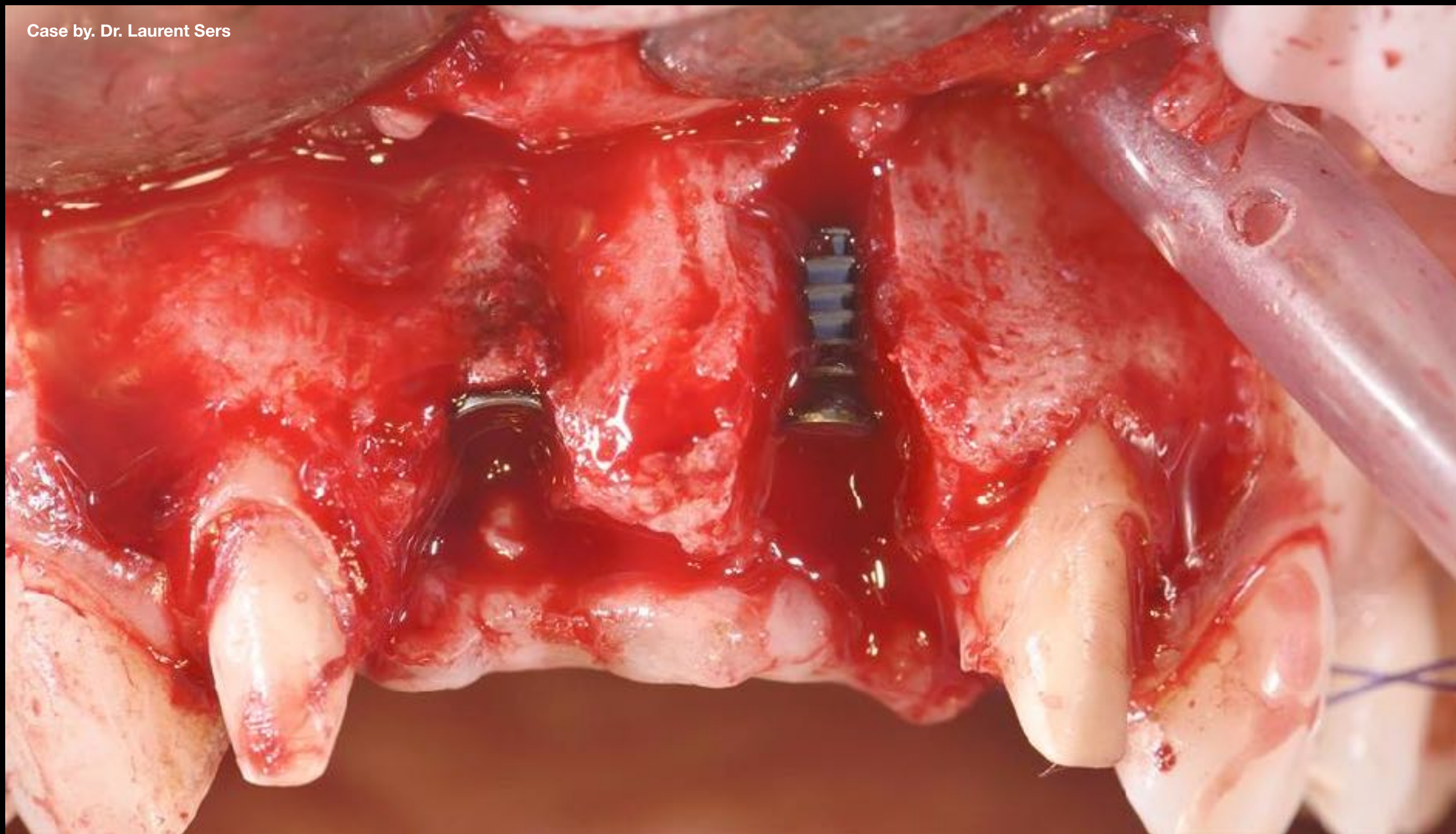

Case of GBR with I Gen membran on aesthetic area. Remove the Igen membran after 4 months replaced by CTG with tunnel technic and minimal invasive approach. Noted the increase ISQ value after 4 months. Definitive restoration arrives soon. Great tool...

Case by. Dr. Laurent Sers



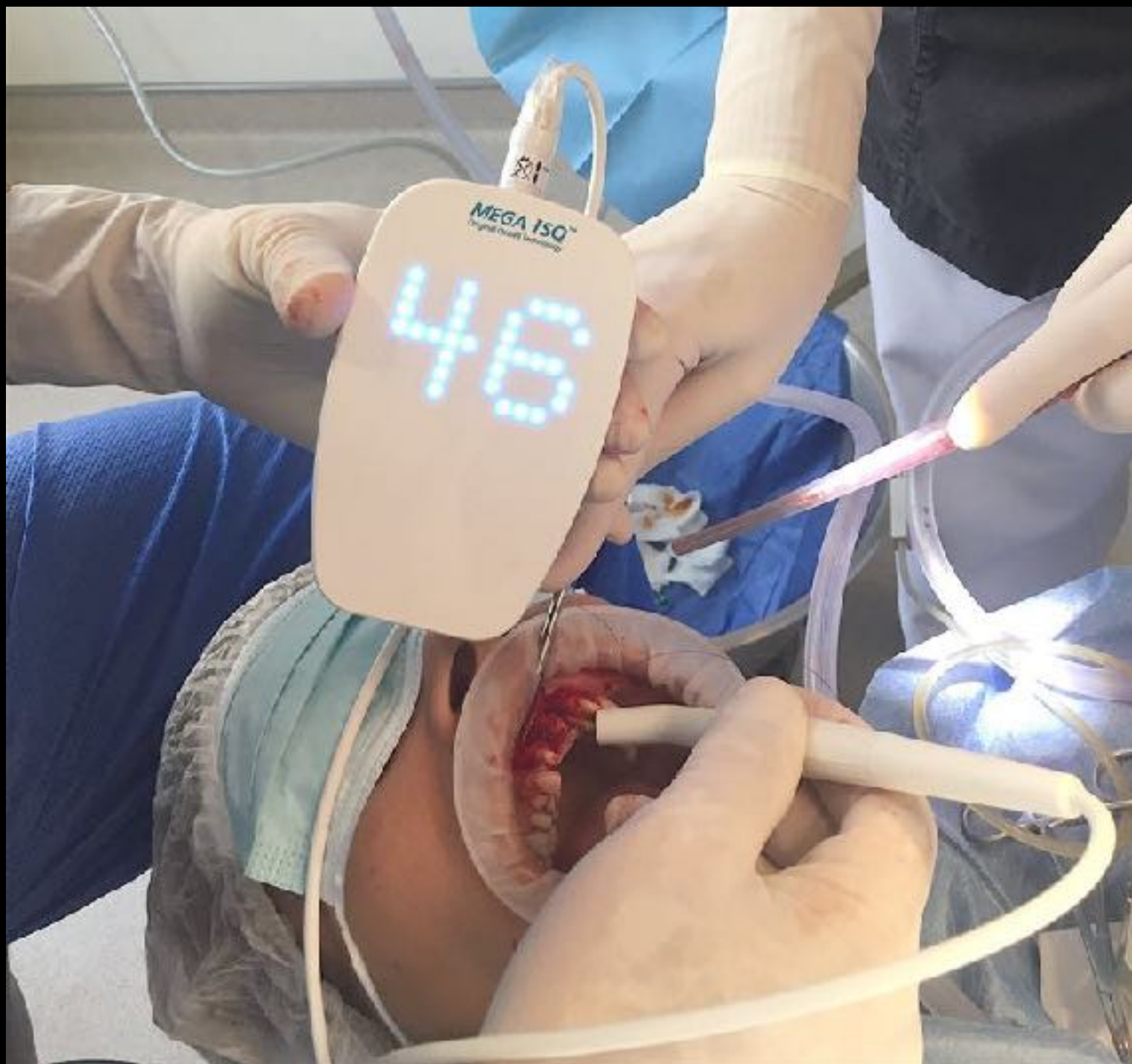

Case of GBR with I Gen membran on aesthetic area. Remove the Igen membran after 4 months replaced by CTG with tunnel technic and minimal invasive approach. Noted the increase ISQ value after 4 months. Definitive restoration arrives soon. Great tool...

Case by. Dr. Laurent Sers



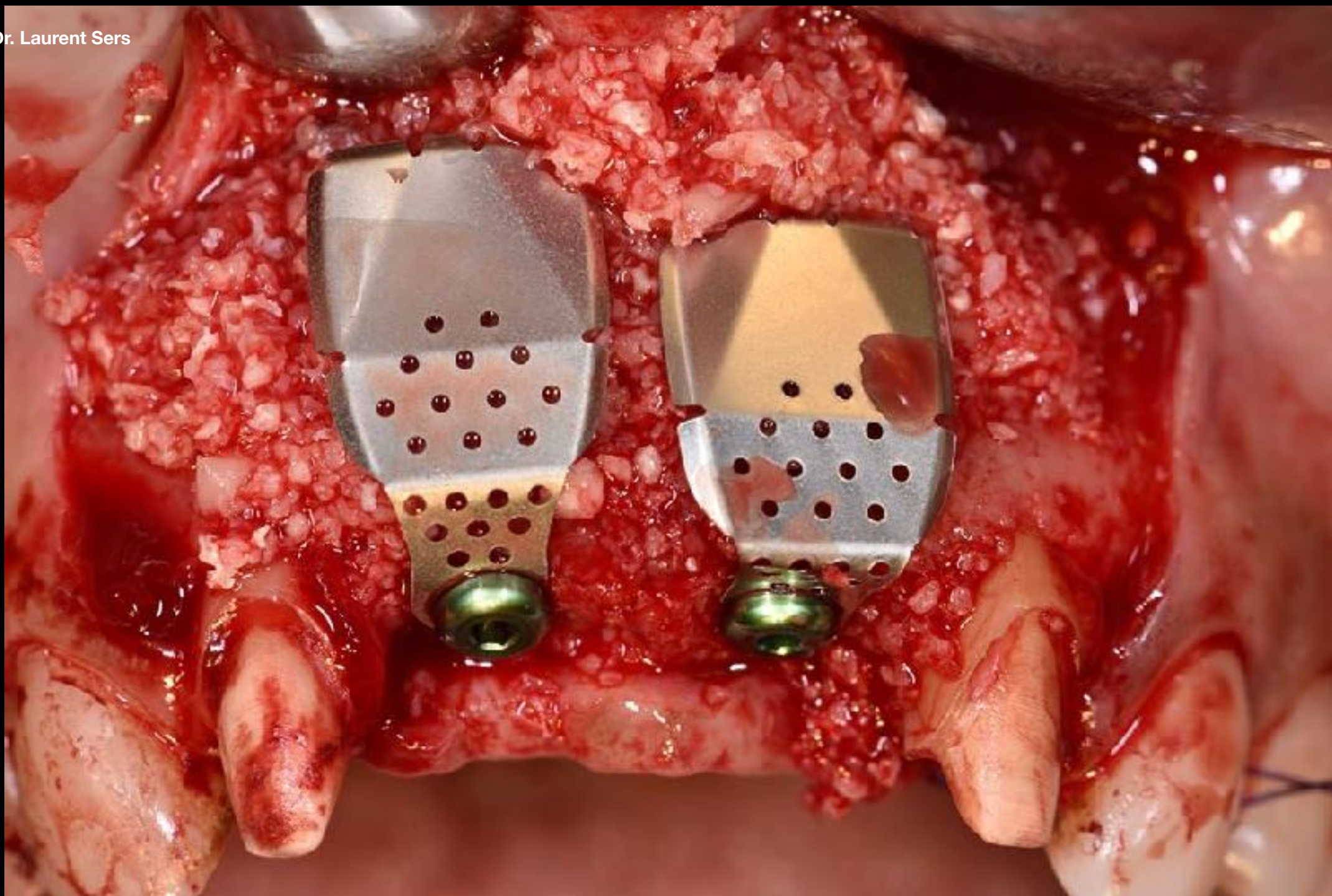

Case of GBR with I Gen membran on aesthetic area. Remove the Igen membran after 4 months replaced by CTG with tunnel technic and minimal invasive approach. Noted the increase ISQ value after 4 months. Definitive restoration arrives soon. Great tool...

Case by. Dr. Laurent Sers



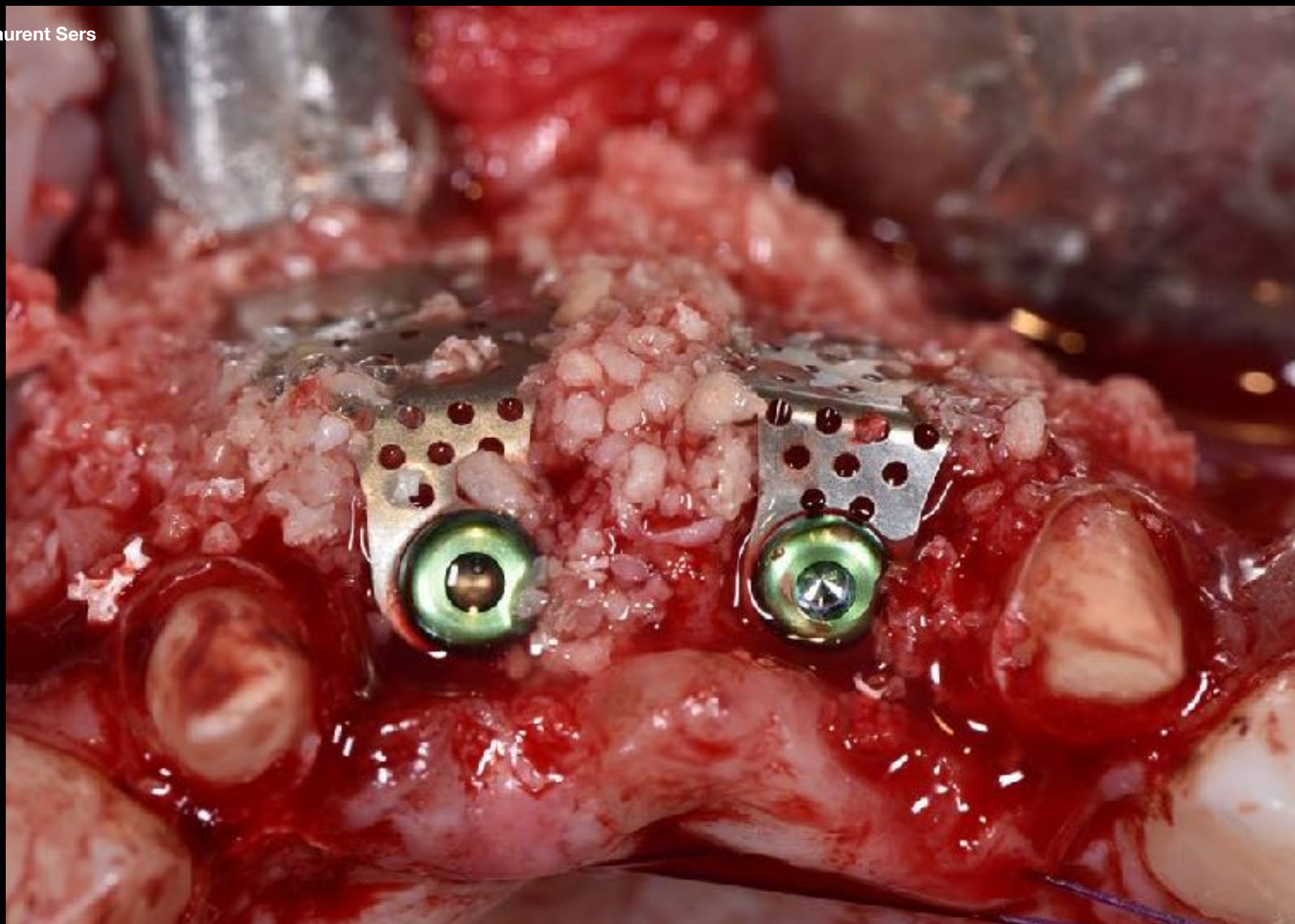

**Case of GBR with I Gen membran on aesthetic area. Remove the Igen membran after 4 months replaced by CTG with tunnel technic and minimal invasive approach. Noted the increase ISQ value after 4 months.
Definitive restoration arrives soon.
Great tool...**

Case by. Dr. Laurent Sers



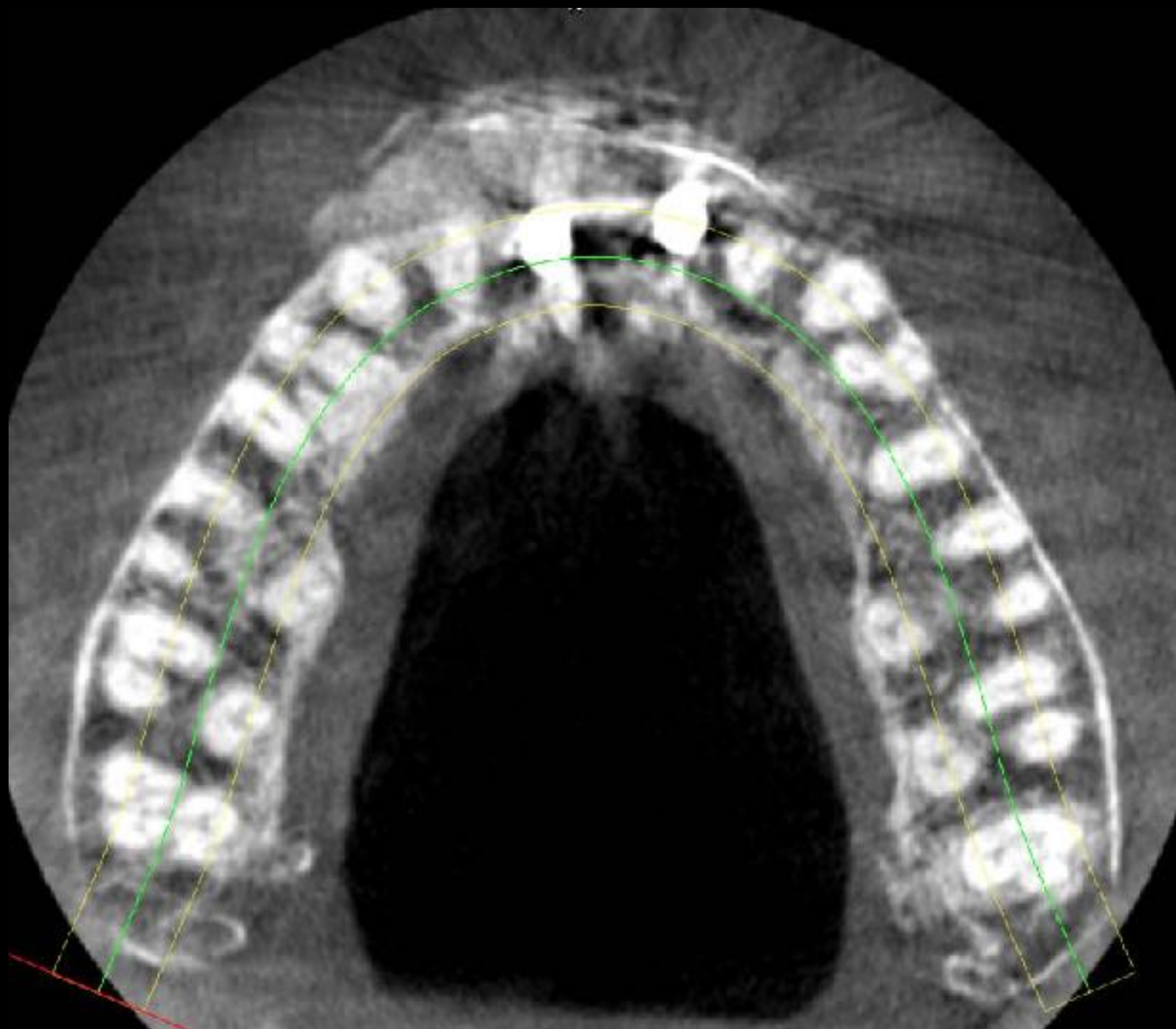

**Case of GBR with I Gen membran on aesthetic area. Remove the Igen membran after 4 months replaced by CTG with tunnel technic and minimal invasive approach. Noted the increase ISQ value after 4 months.
Definitive restoration arrives soon.
Great tool...**

Case by. Dr. Laurent Sers



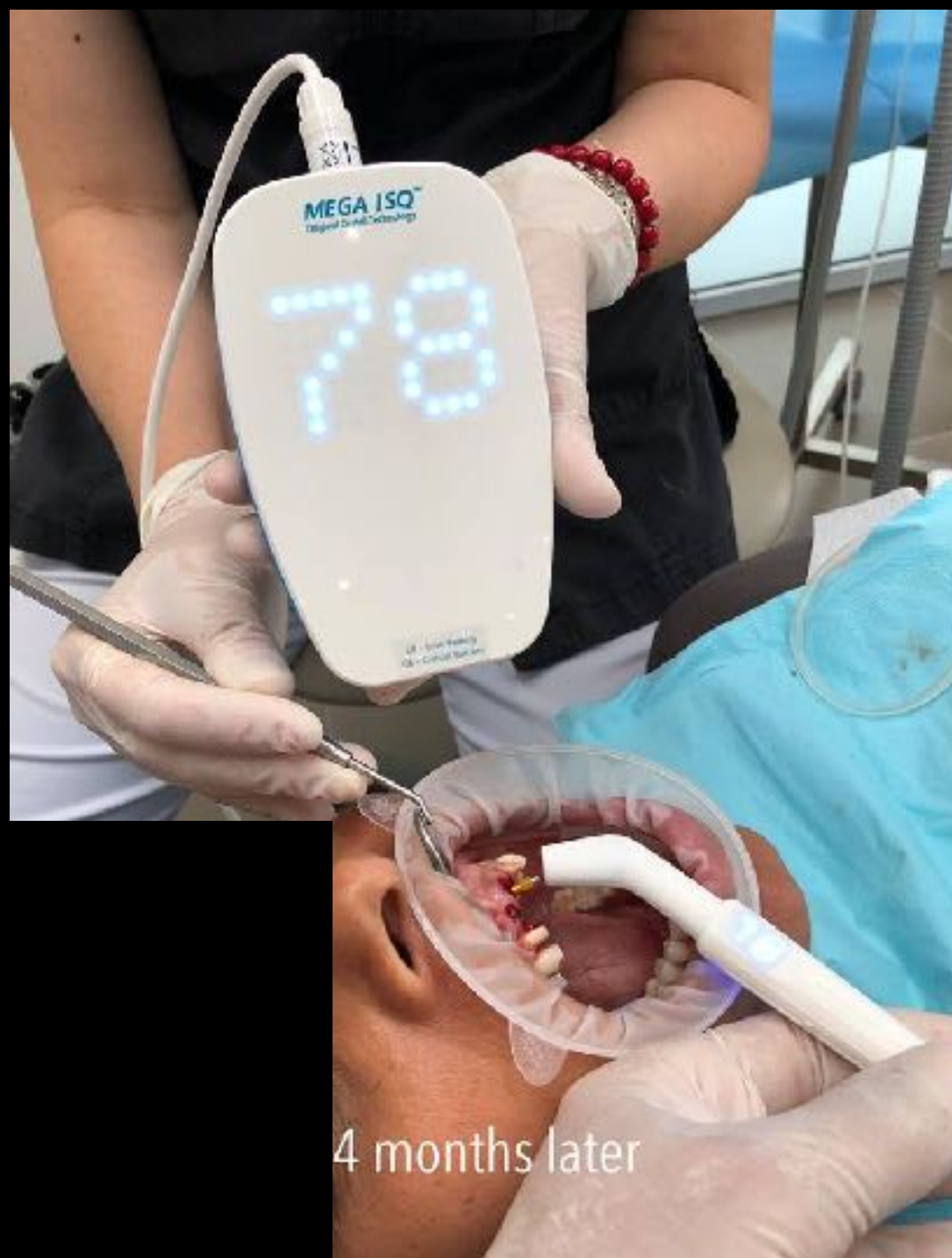

Case of GBR with I Gen membran on aesthetic area. Remove the Igen membran after 4 months replaced by CTG with tunnel technic and minimal invasive approach. Noted the increase ISQ value after 4 months. Definitive restoration arrives soon. Great tool...

Case by. Dr. Laurent Sers



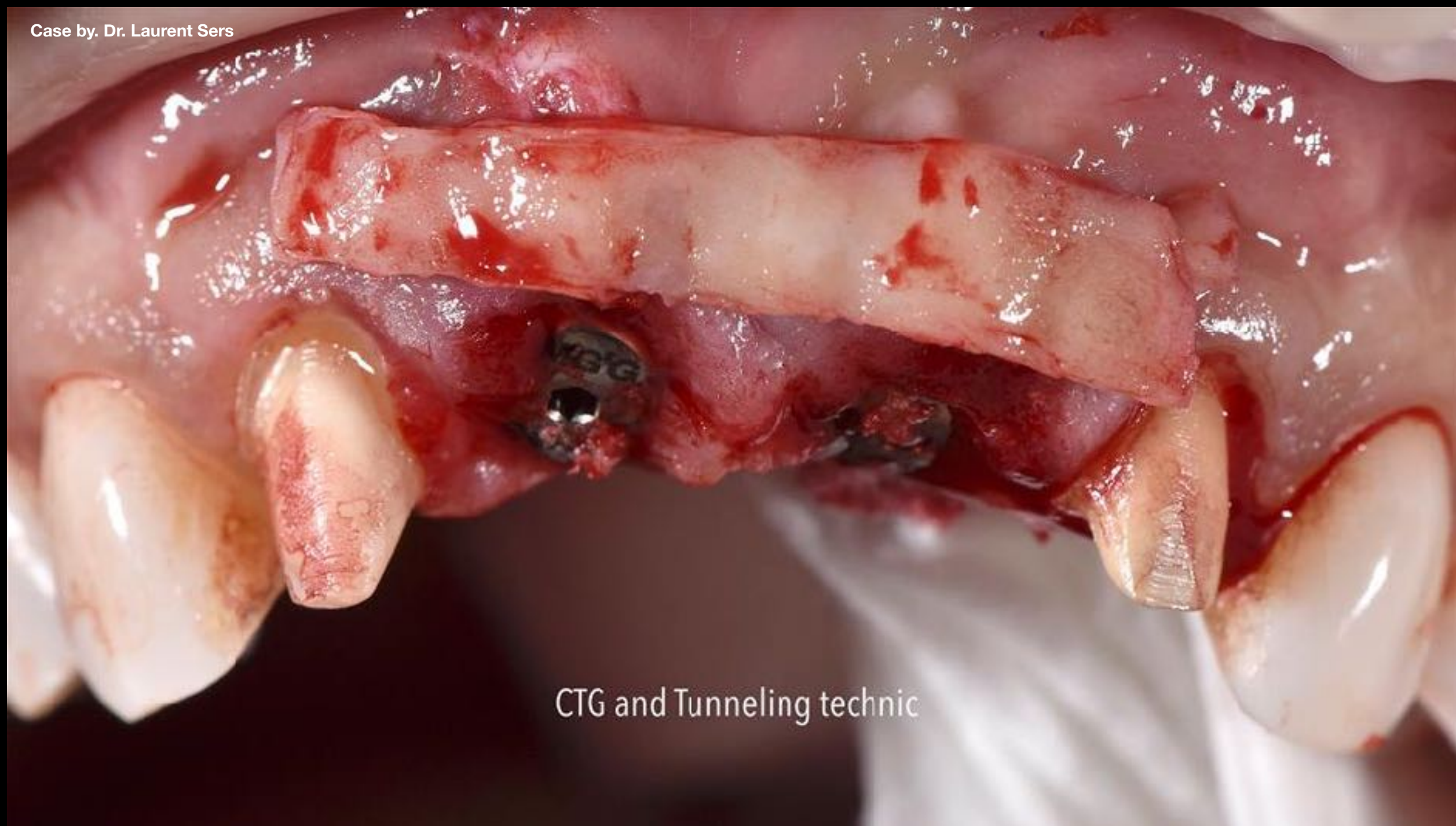

CTG and Tunneling technic

Case of GBR with I Gen membran on aesthetic area. Remove the Igen membran after 4 months replaced by CTG with tunnel technic and minimal invasive approach. Noted the increase ISQ value after 4 months. Definitive restoration arrives soon. Great tool...

Case by. Dr. Laurent Sers



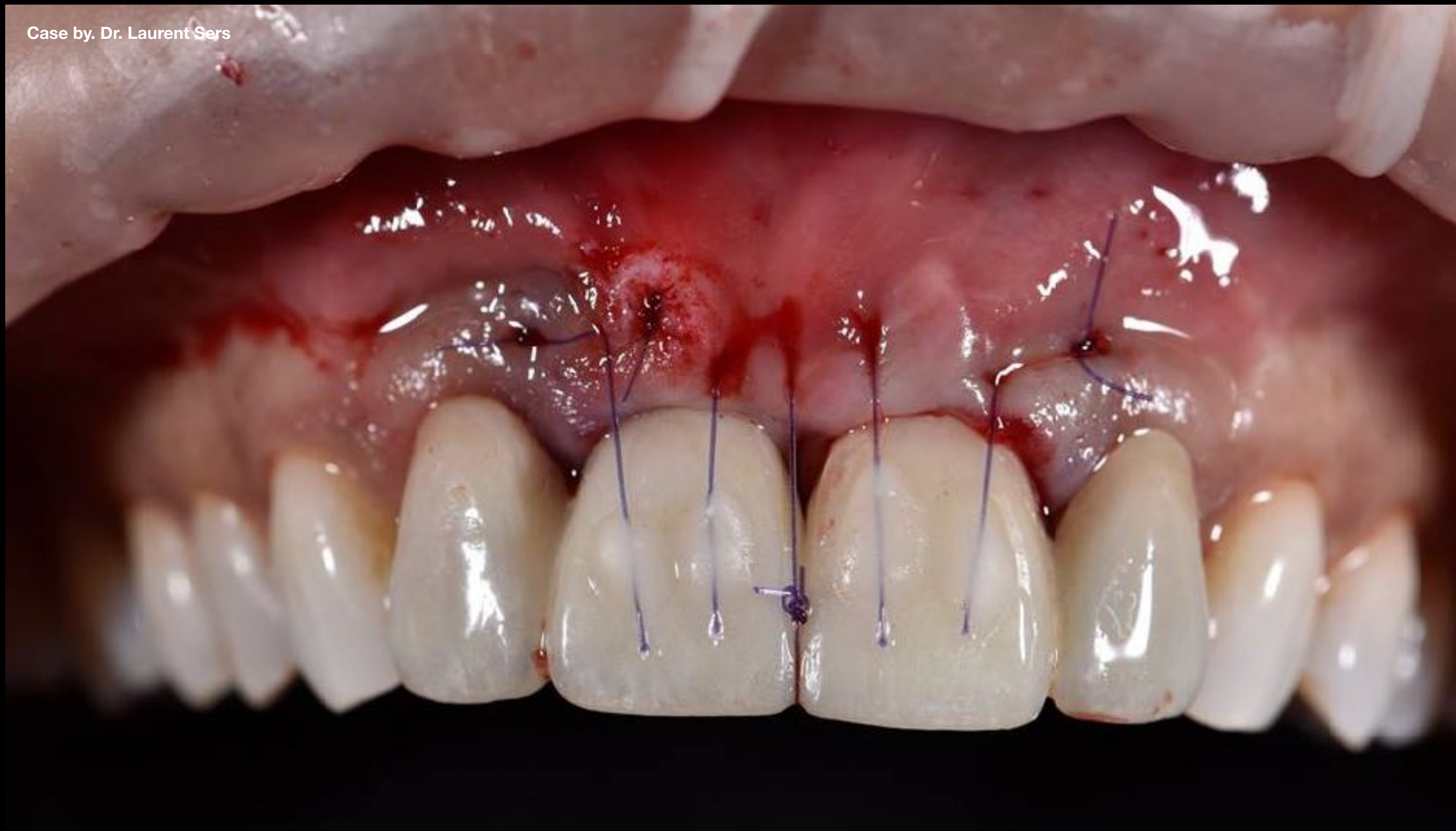

Case of GBR with I Gen membran on aesthetic area. Remove the Igen membran after 4 months replaced by CTG with tunnel technic and minimal invasive approach. Noted the increase ISQ value after 4 months. Definitive restoration arrives soon. Great tool...

Case by. Dr. Laurent Sers

The healing works in progress (2 weeks)

**Case of GBR with I Gen membran on aesthetic area. Remove the Igen membran after 4 months replaced by CTG with tunnel technic and minimal invasive approach. Noted the increase ISQ value after 4 months.
Definitive restoration arrives soon.
Great tool...**

