

***Immediate placement in
maxillary anterior narrow
space using Advanced
Intermezzo***

Dr. Jung Sam Lee



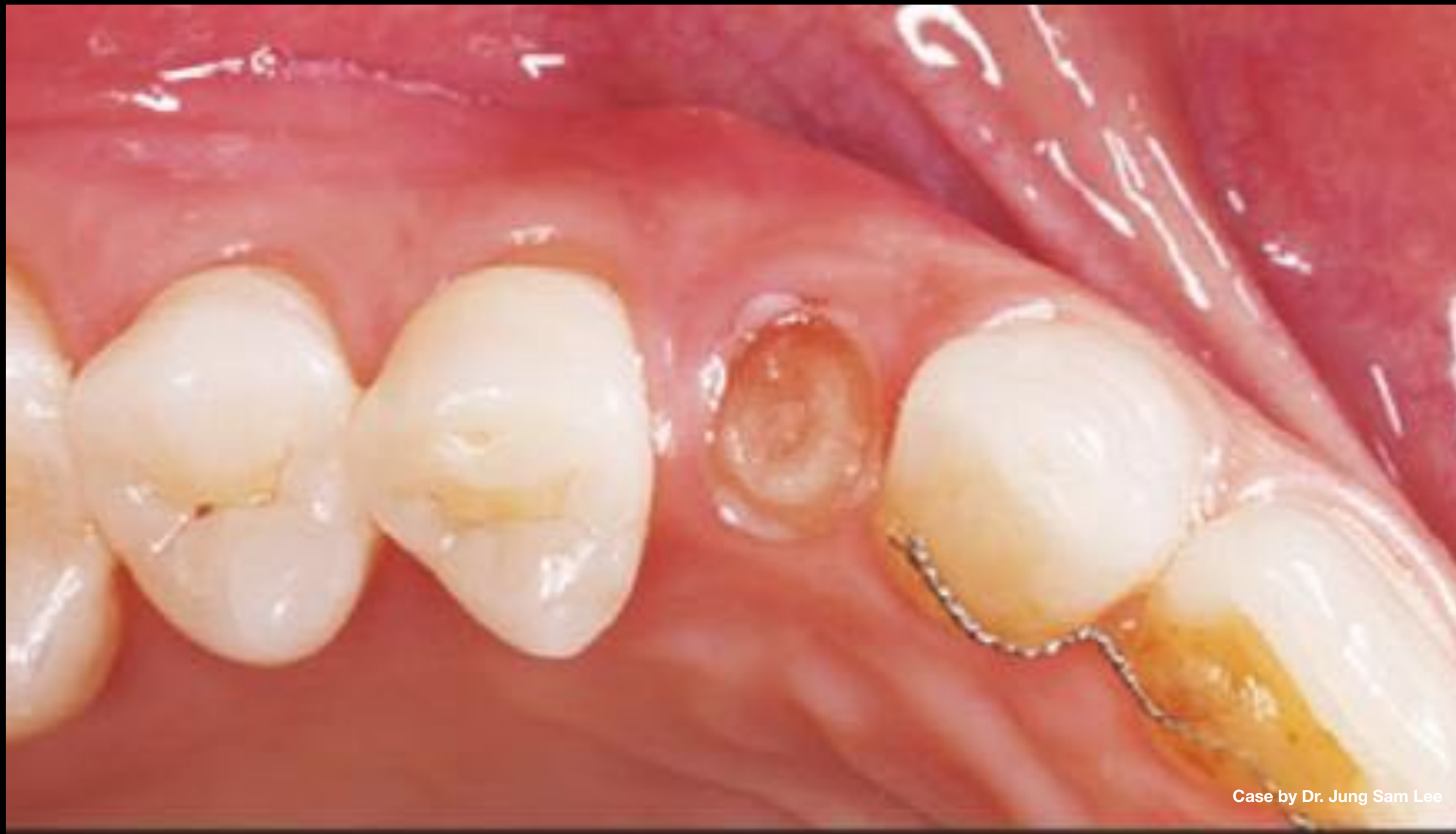

Case by Dr. Jung Sam Lee

Clinical Case: Initial occlusal view



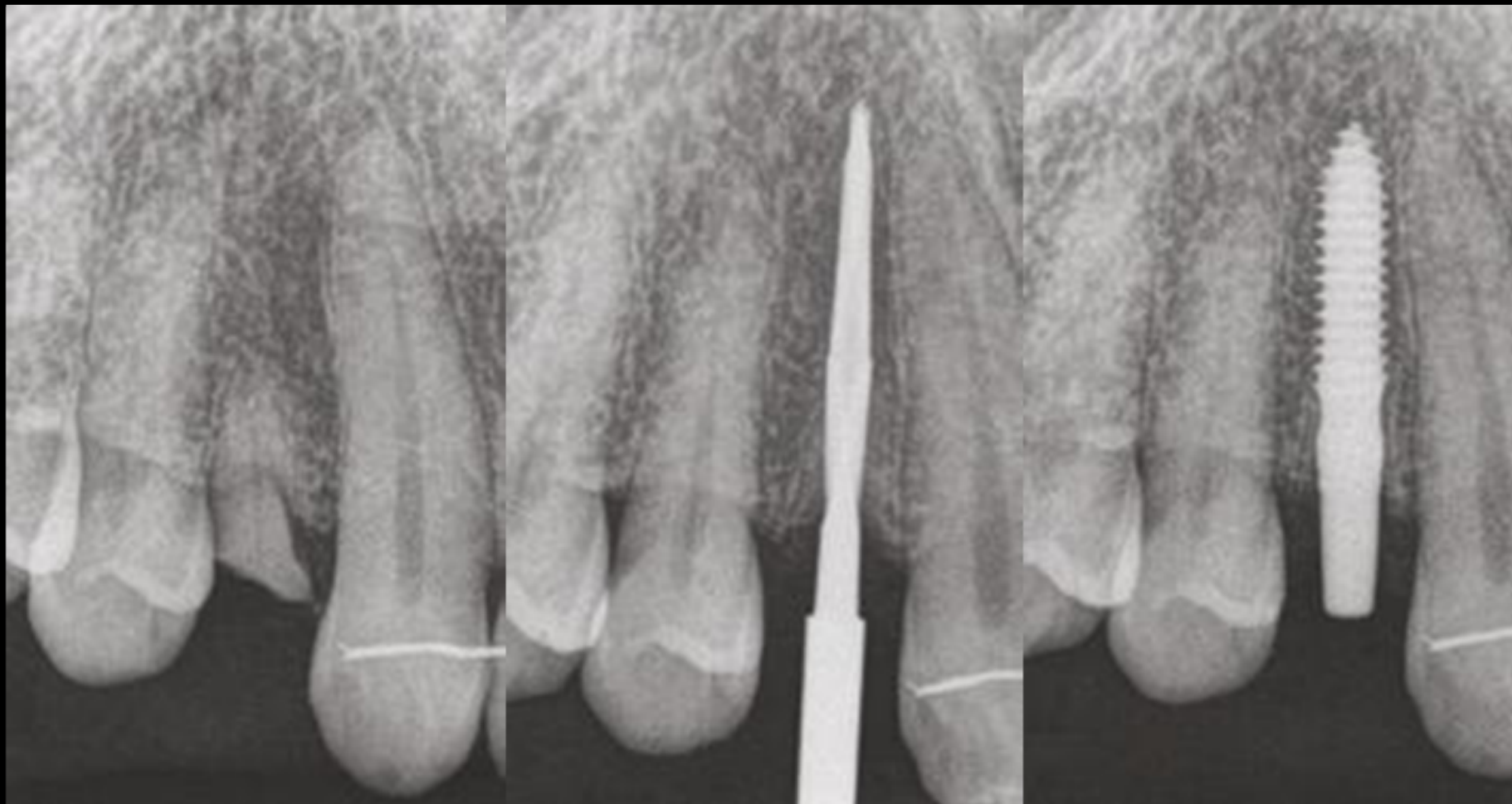

Case by Dr. Jung Sam Lee

Clinical Case: Initial drilling & implant placement (peri-apical radiographs)



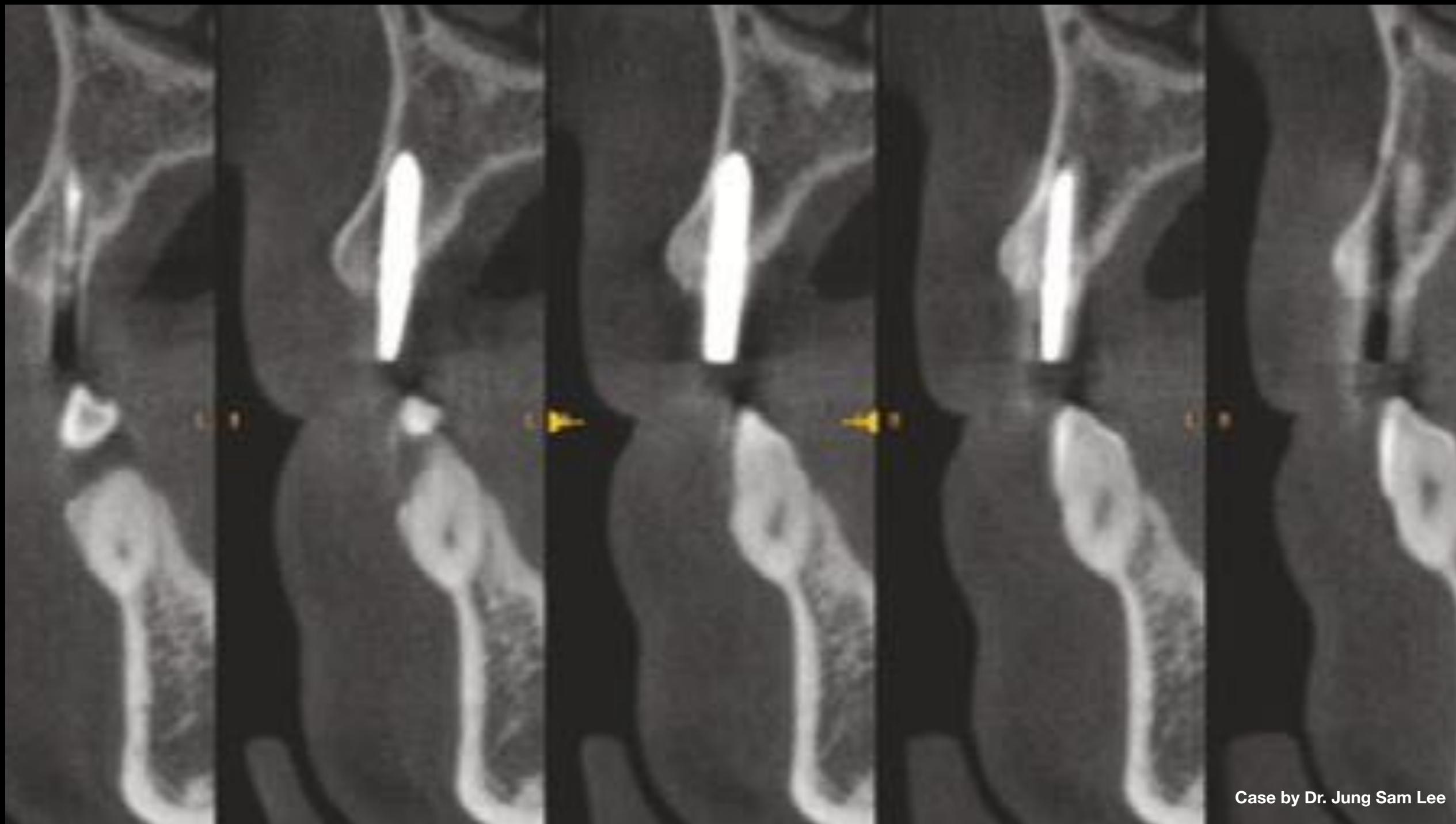

Case by Dr. Jung Sam Lee

Clinical Case: Sectional CBCT views following implant placement



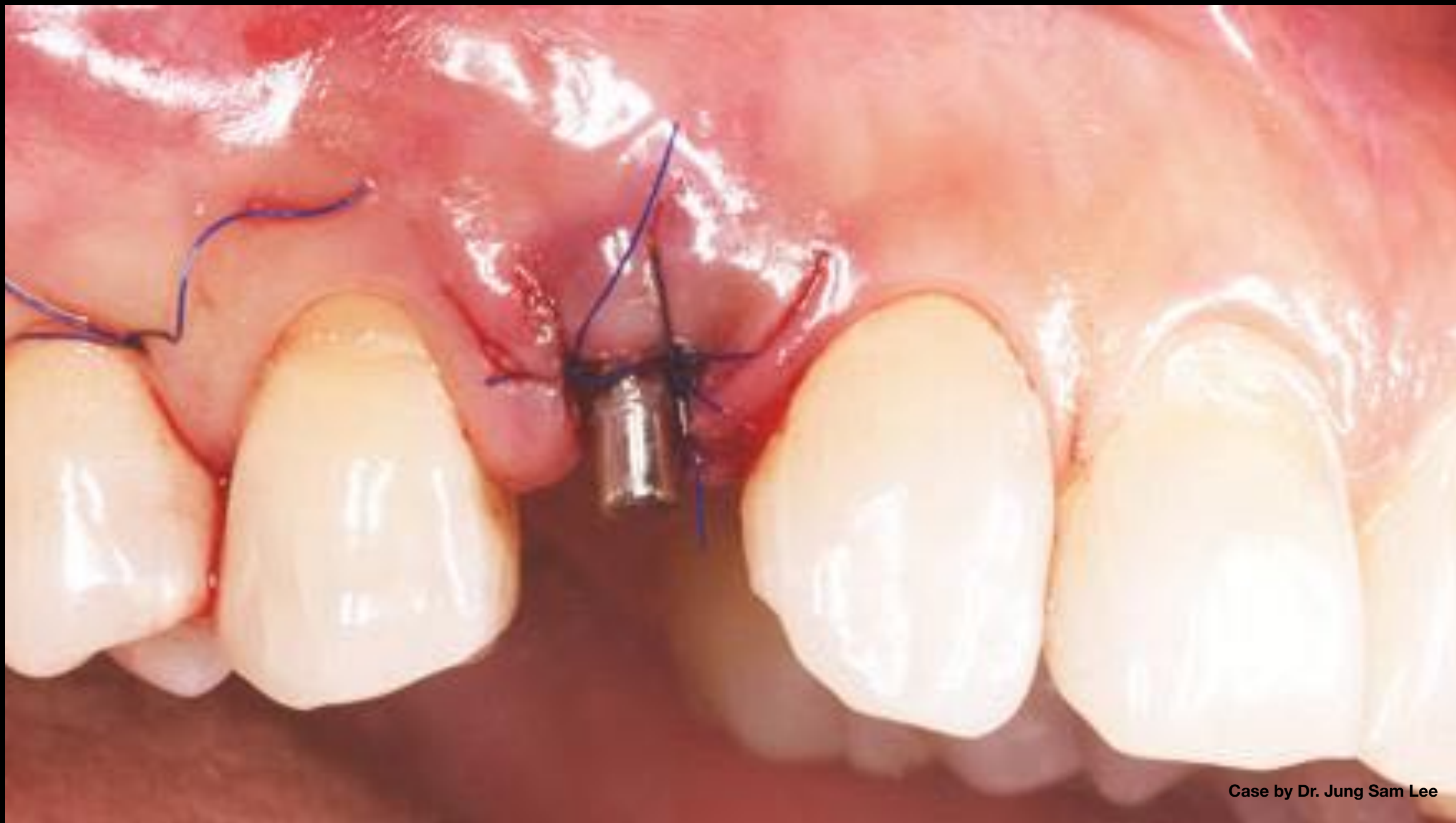

Case by Dr. Jung Sam Lee

Clinical Case: Implant placement



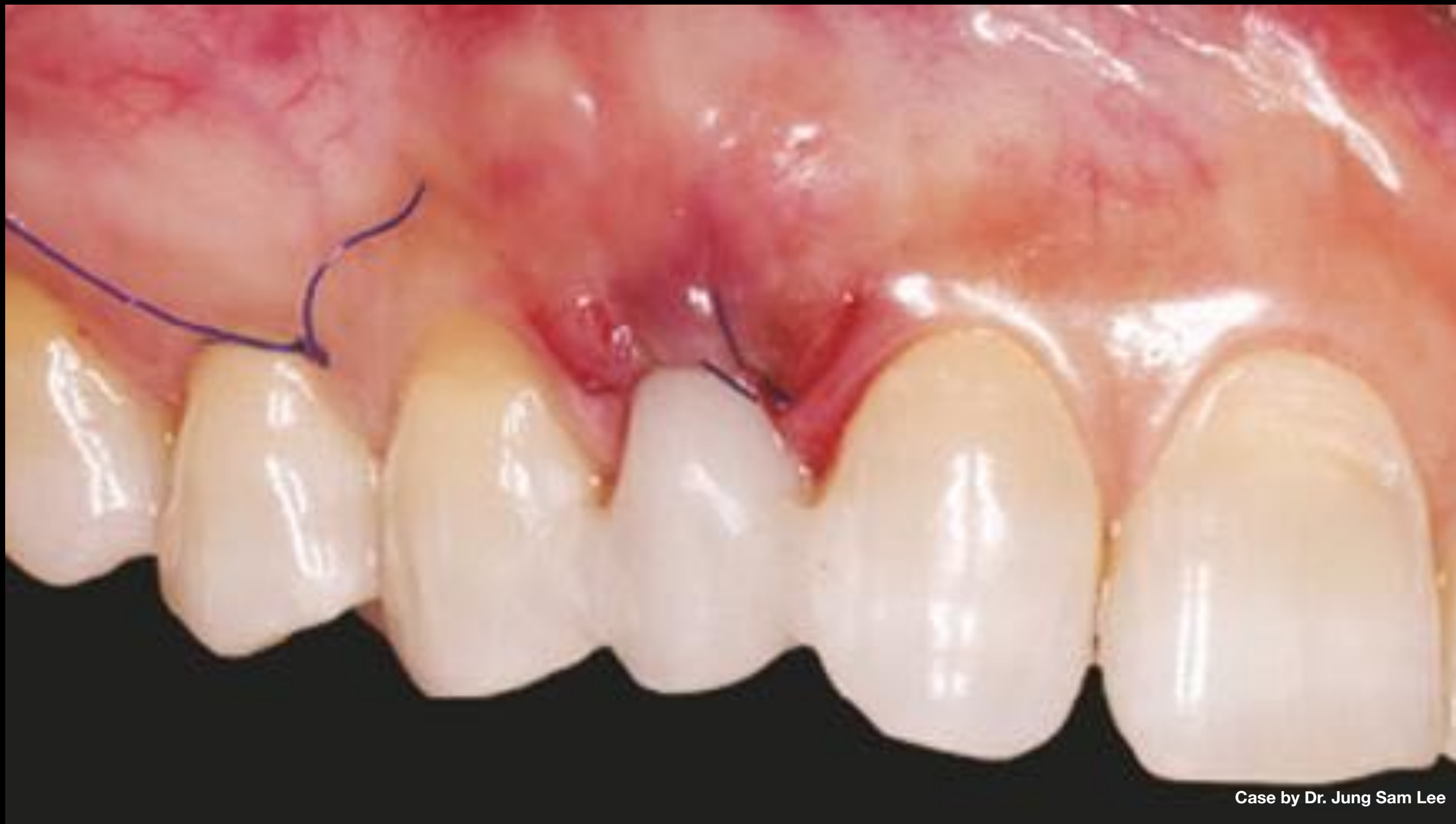

Case by Dr. Jung Sam Lee

Clinical Case: Pontic bonded to adjacent teeth as provisional implant restoration



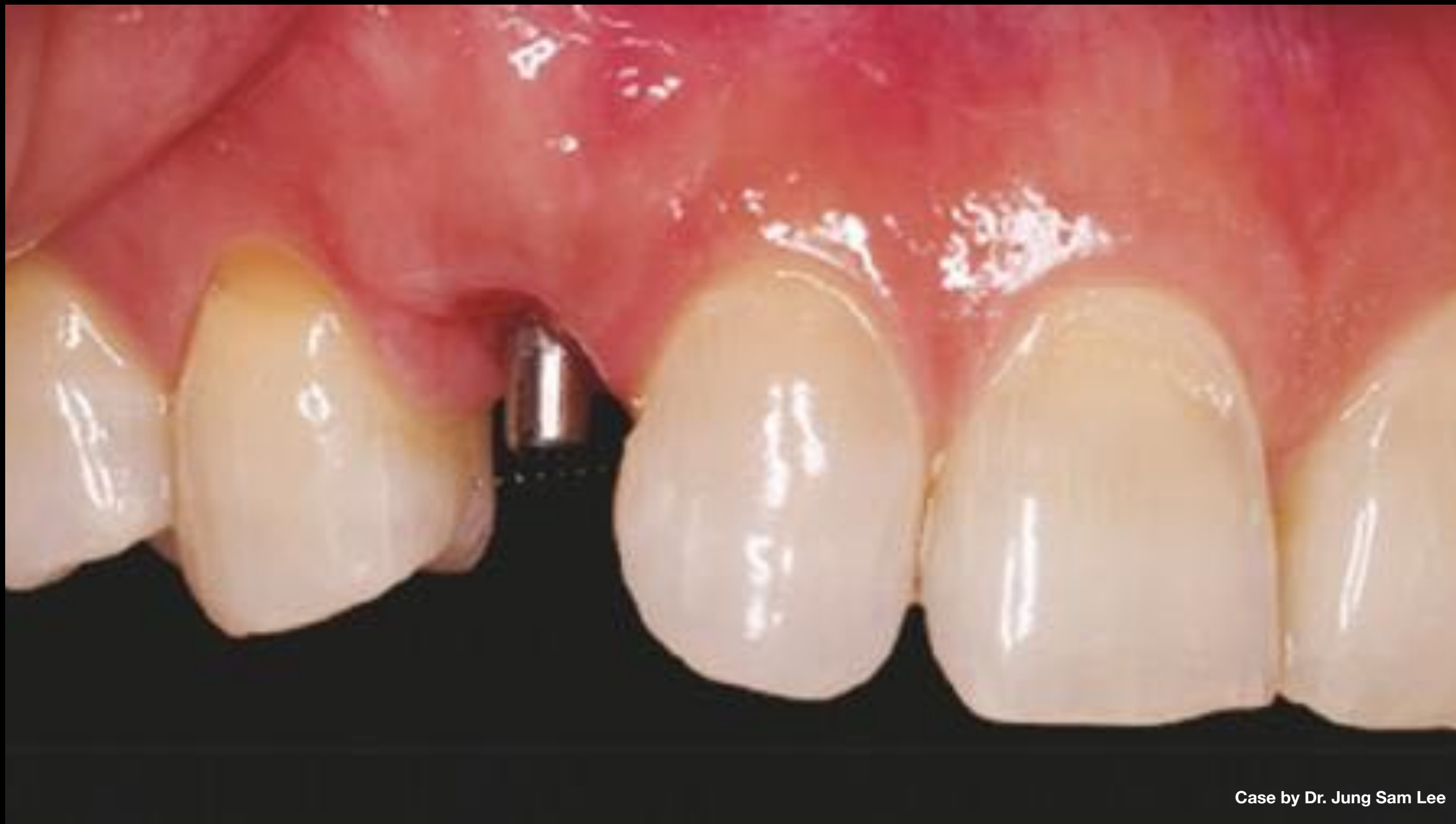

Case by Dr. Jung Sam Lee

Clinical Case: Emergence profile after 3 mths & prior to final impression



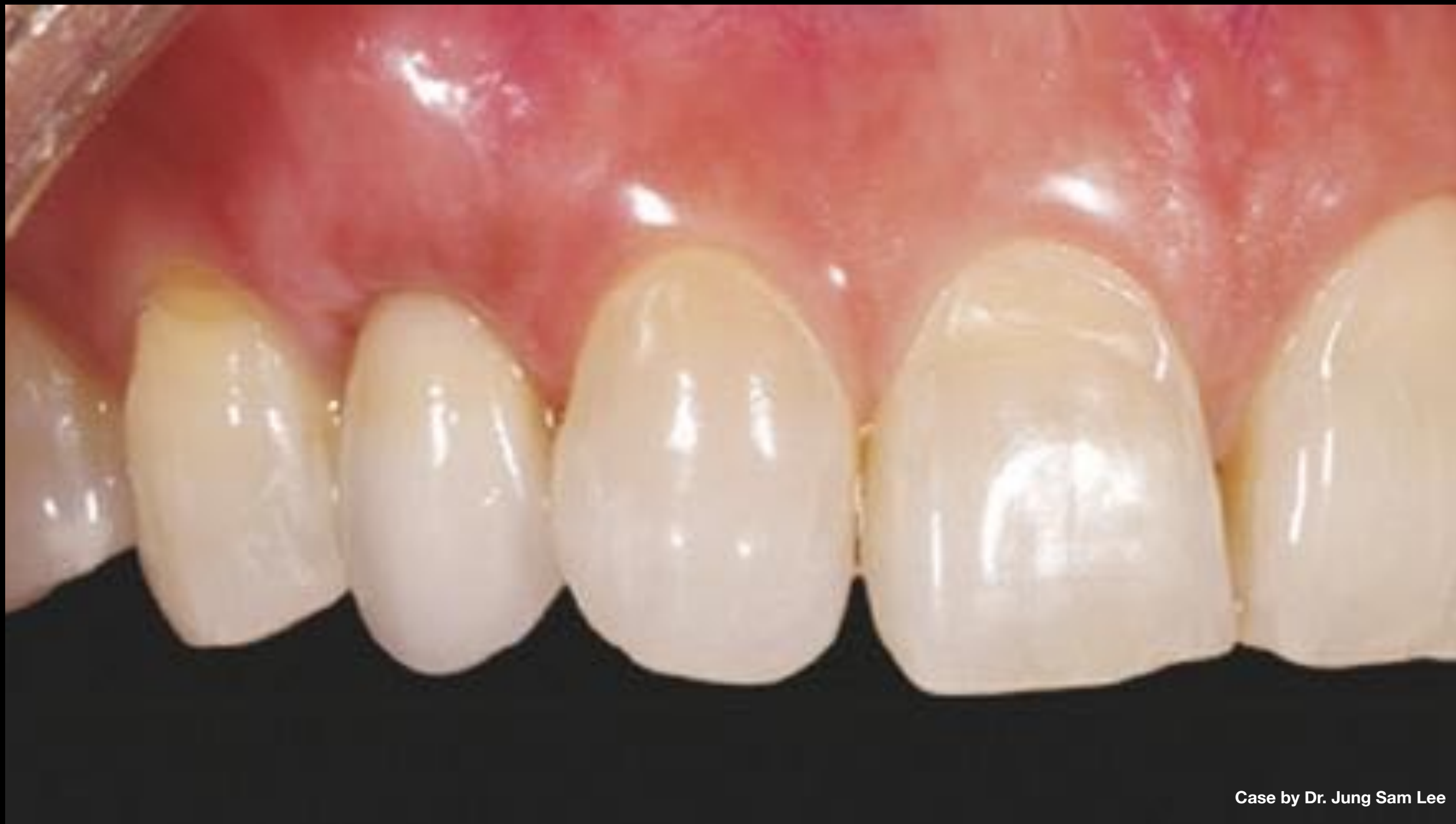

Case by Dr. Jung Sam Lee

Clinical Case: Final prosthesis after 4.5 mths (lateral view)



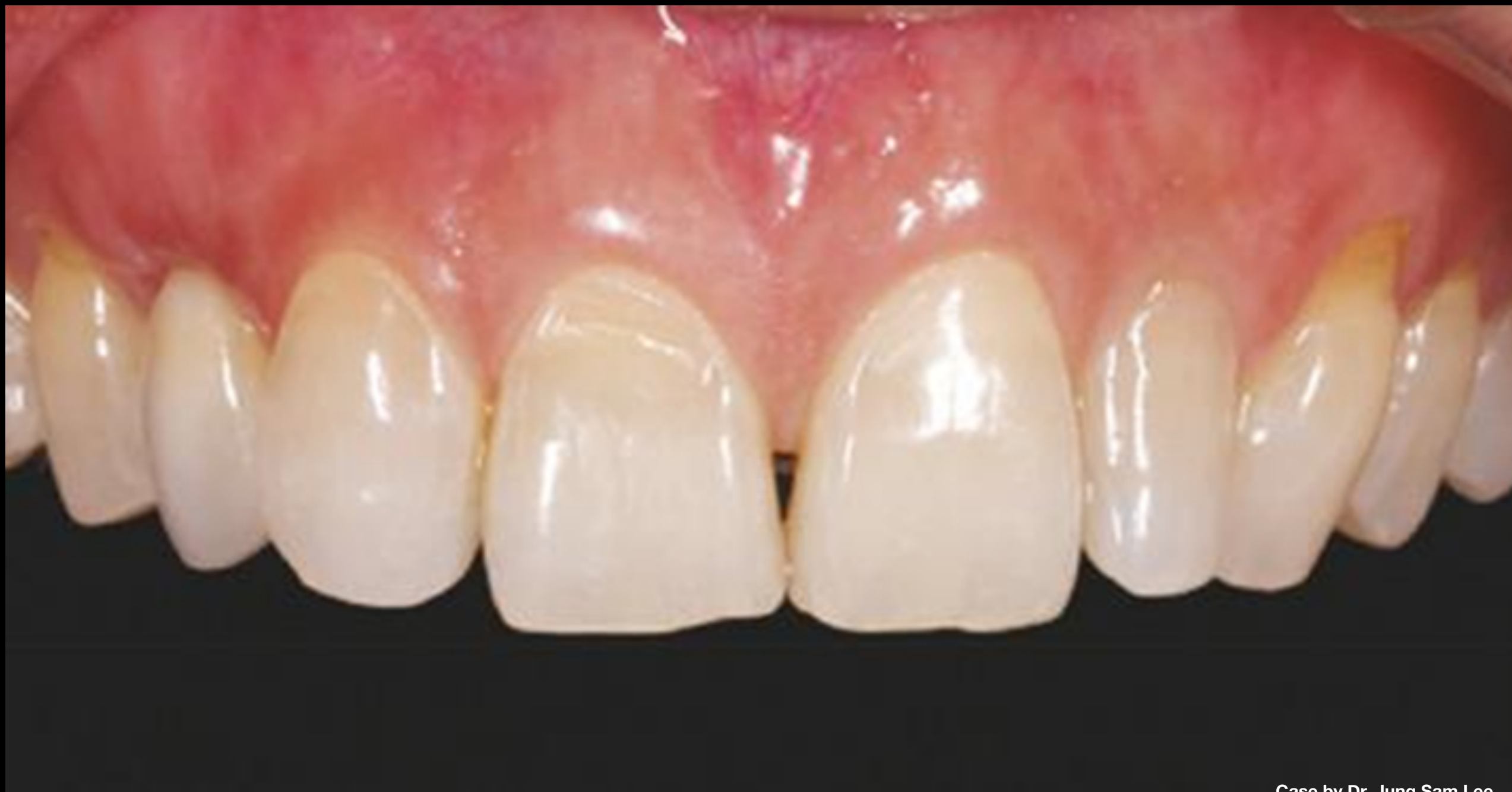

Case by Dr. Jung Sam Lee

Clinical Case: Final prosthesis after 4.5 mths (frontal view)



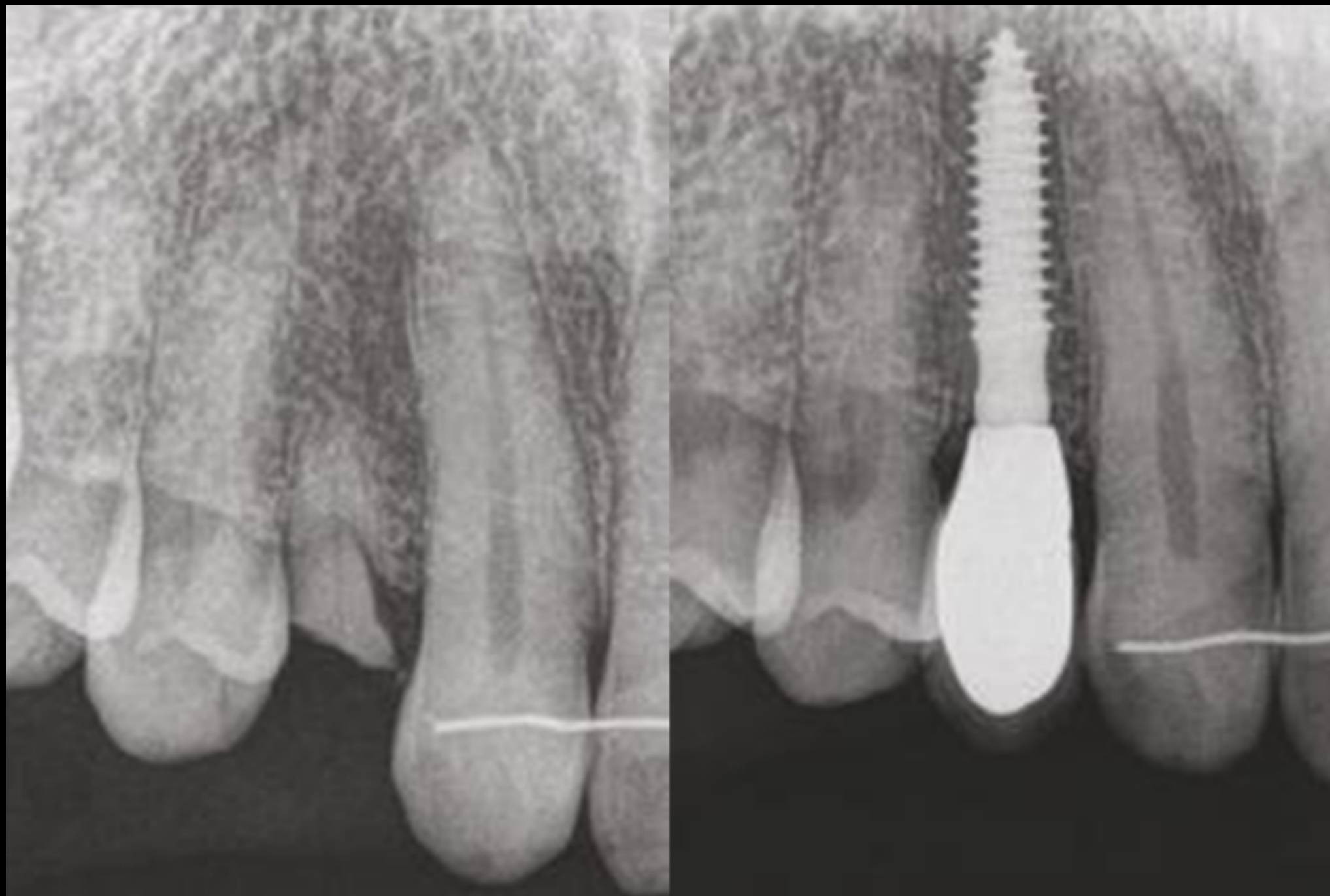

Case by Dr. Jung Sam Lee

Clinical Case: Peri-apical radiograph after final prosthesis



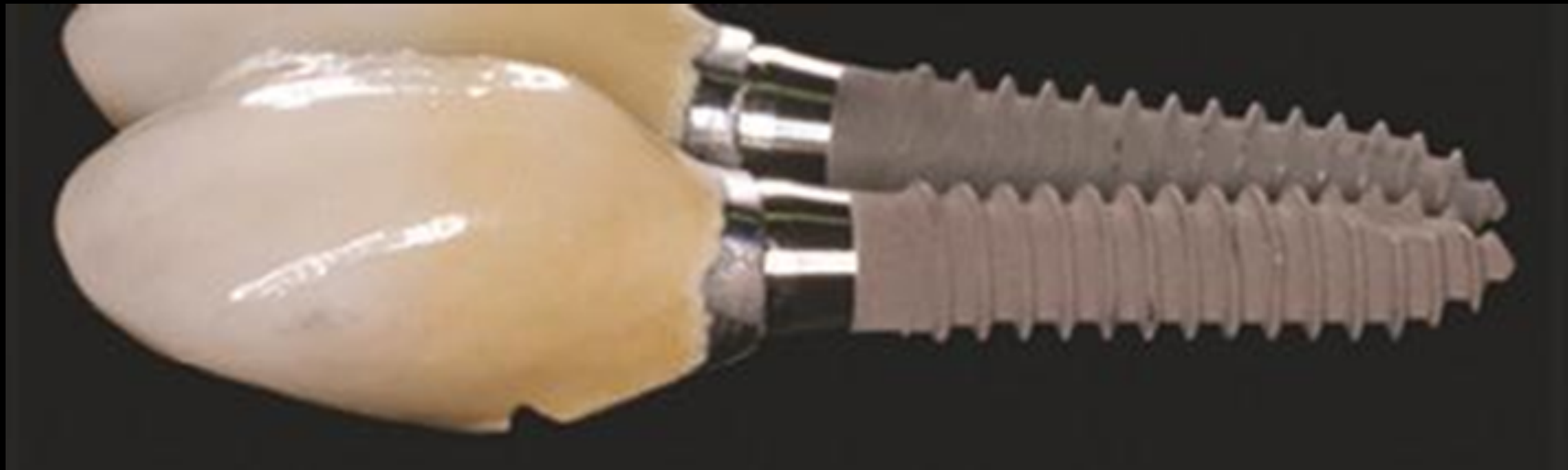

Case by Dr. Jung Sam Lee

Clinical Case: Final prosthesis after 4.5 mths (lateral view)

