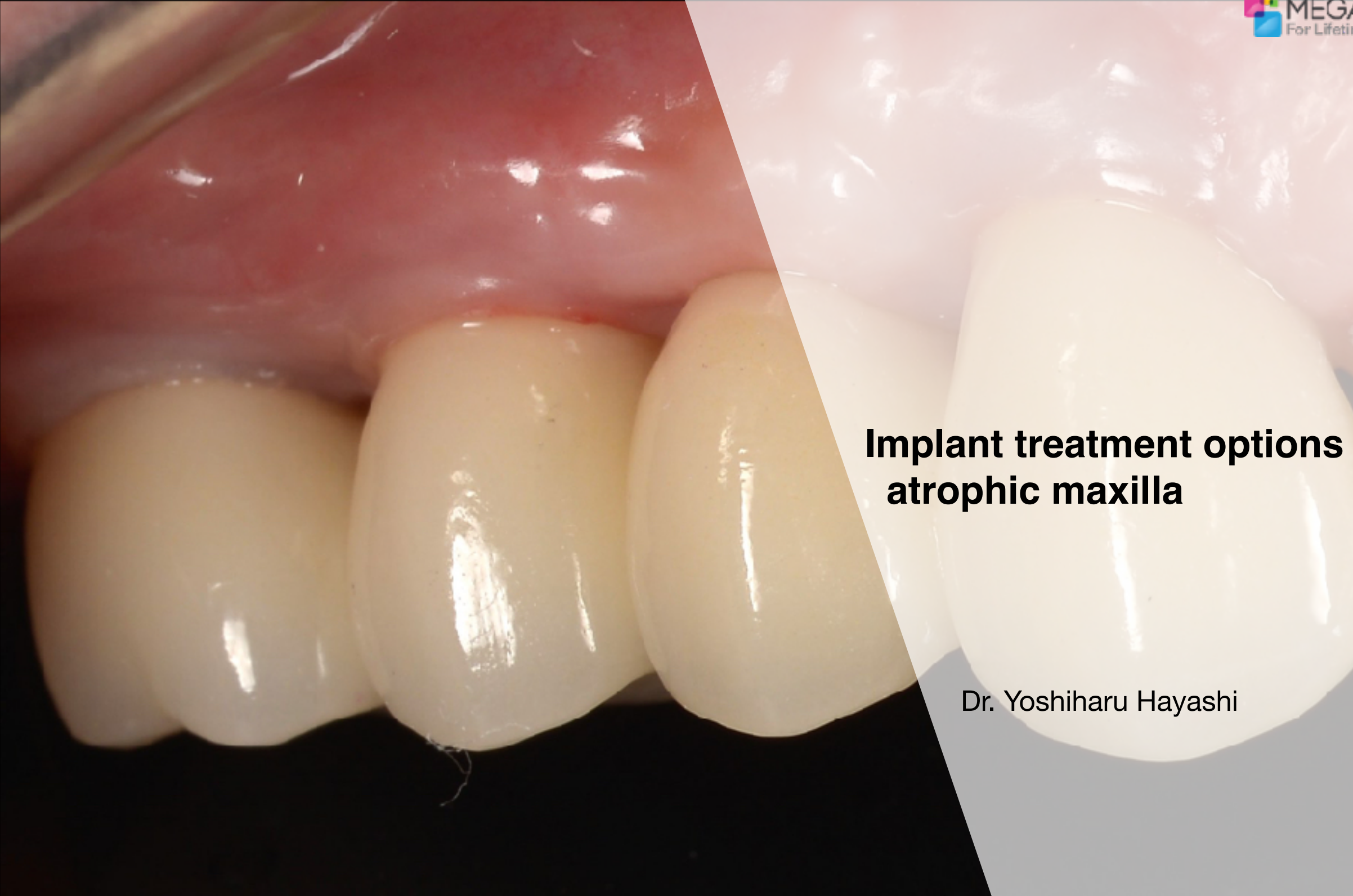




Implant treatment options for atrophic maxilla

Dr. Yoshiharu Hayashi

Case by. Dr. Yoshiharu Hayashi

Implant treatment options for atrophic maxilla

68 year-old Female

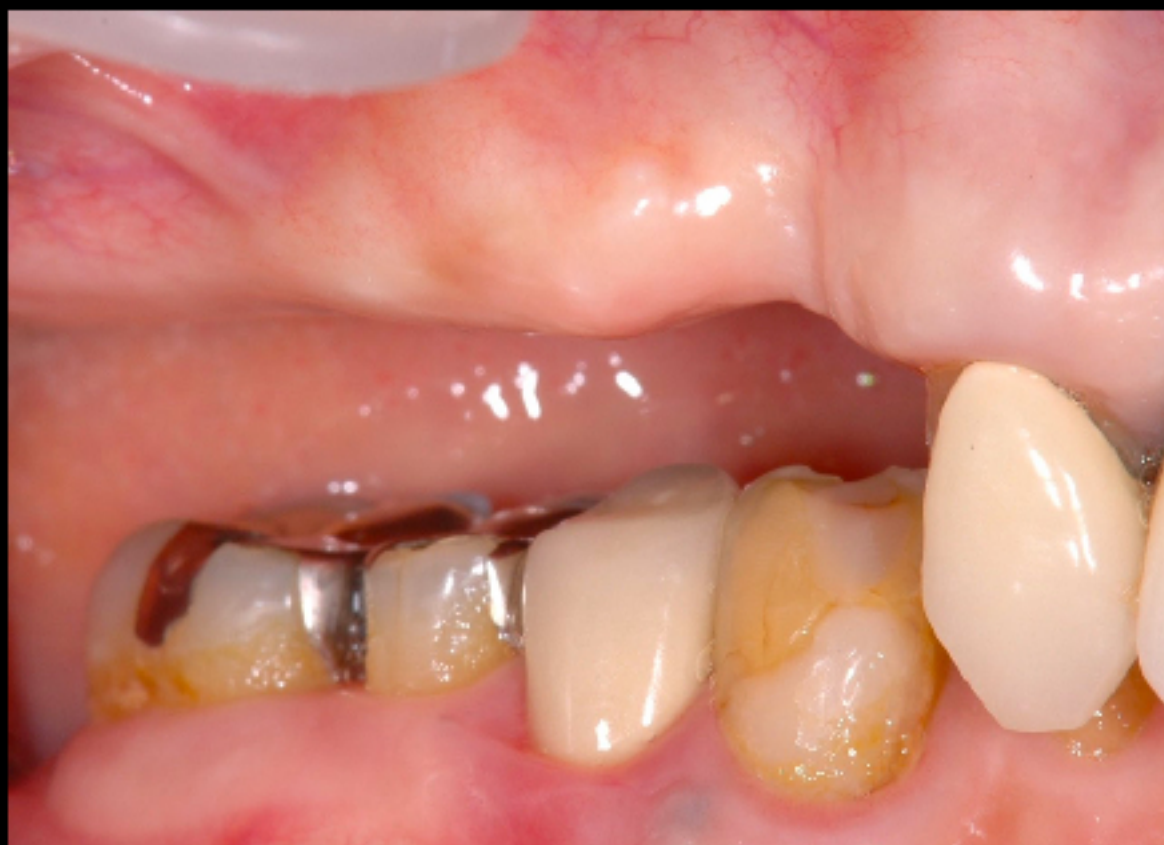

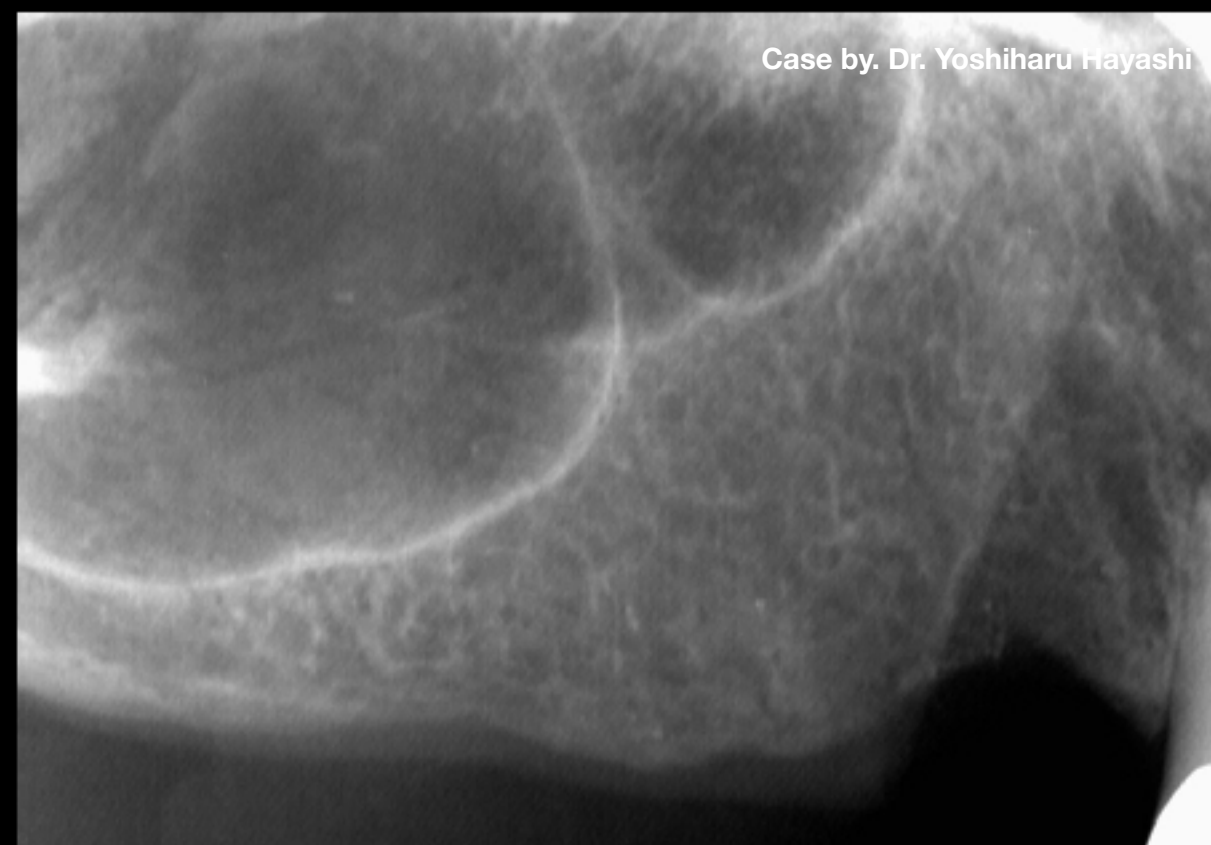

Implant treatment options for atrophic maxilla

Case by. Dr. Yoshiharu Hayashi



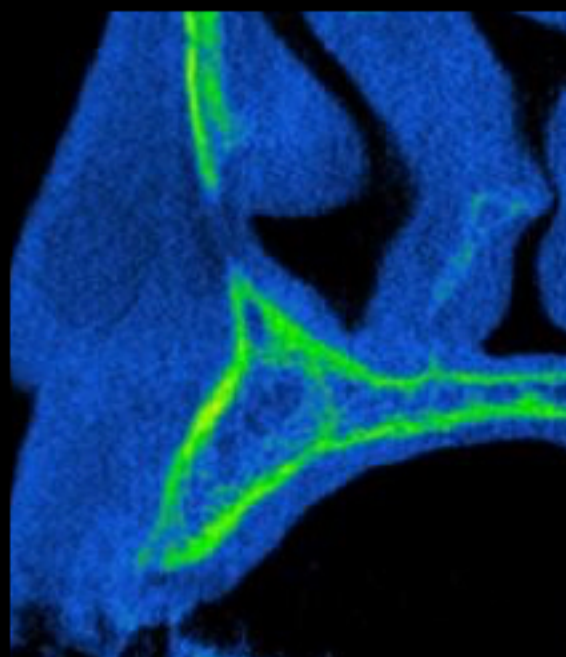

Narrow ridge

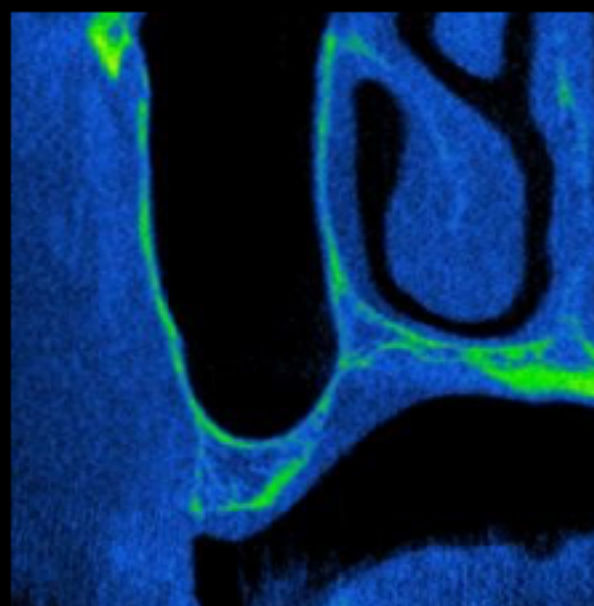

vertical height
< 5mm



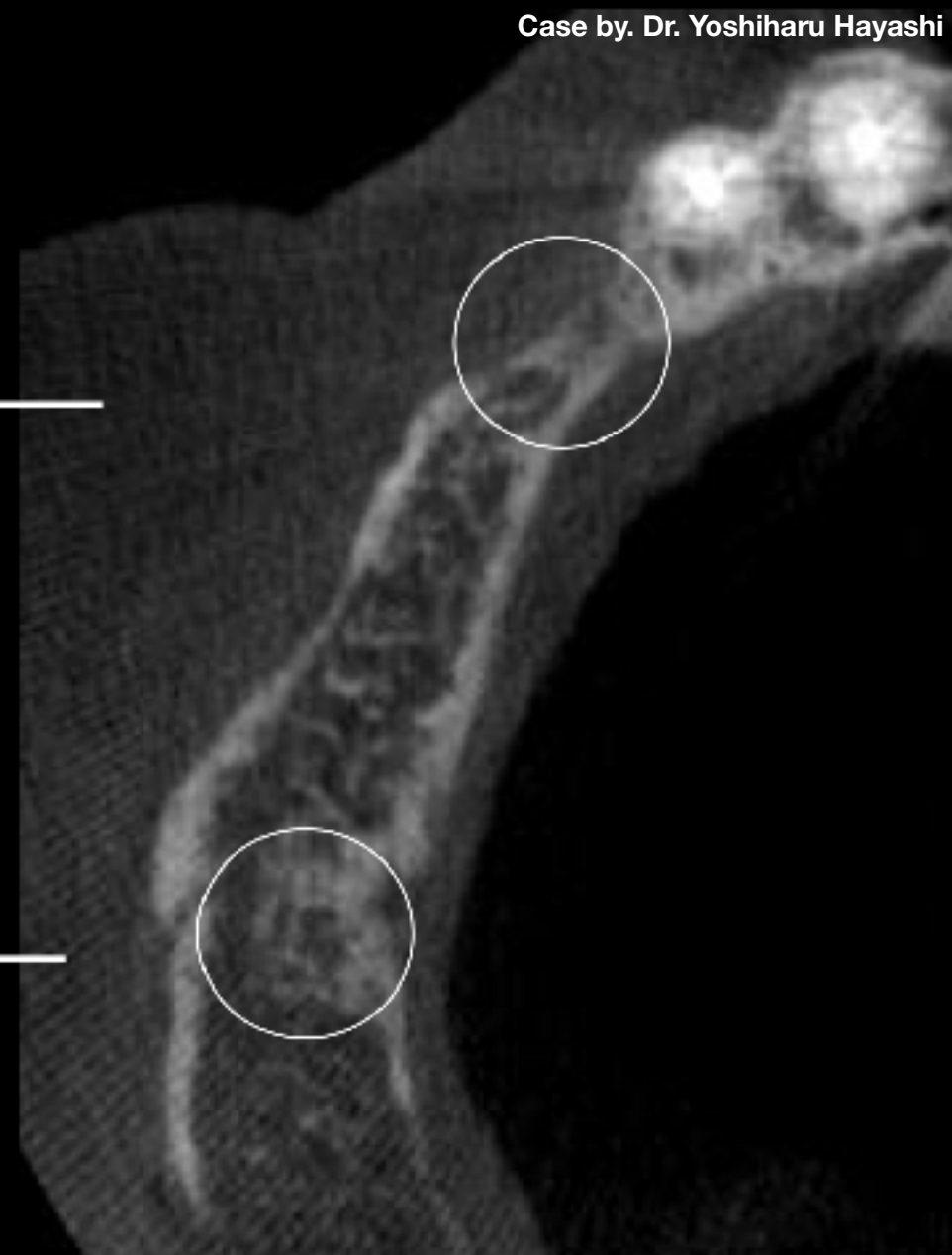

Implant treatment options for atrophic maxilla

Split crest osteotomy with piezoelectric device



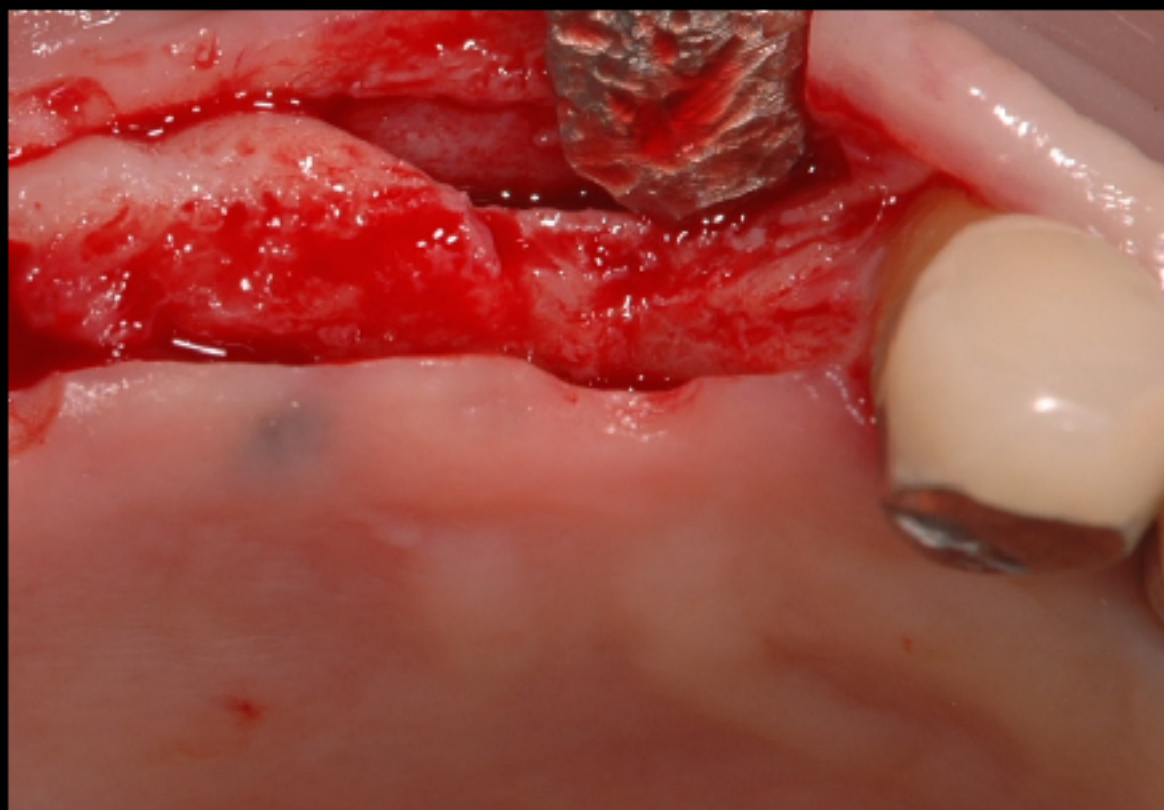

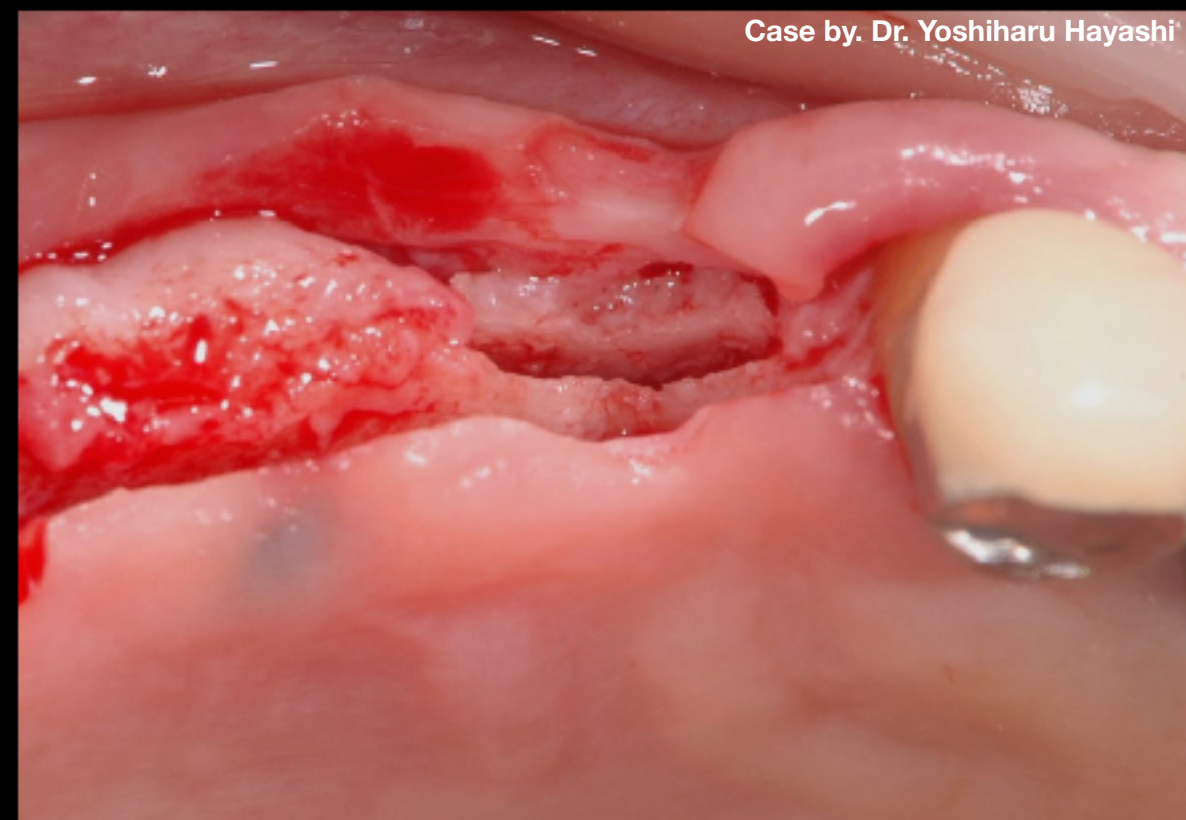

Implant treatment options for atrophic maxilla

Split crest osteotomy with piezoelectric device



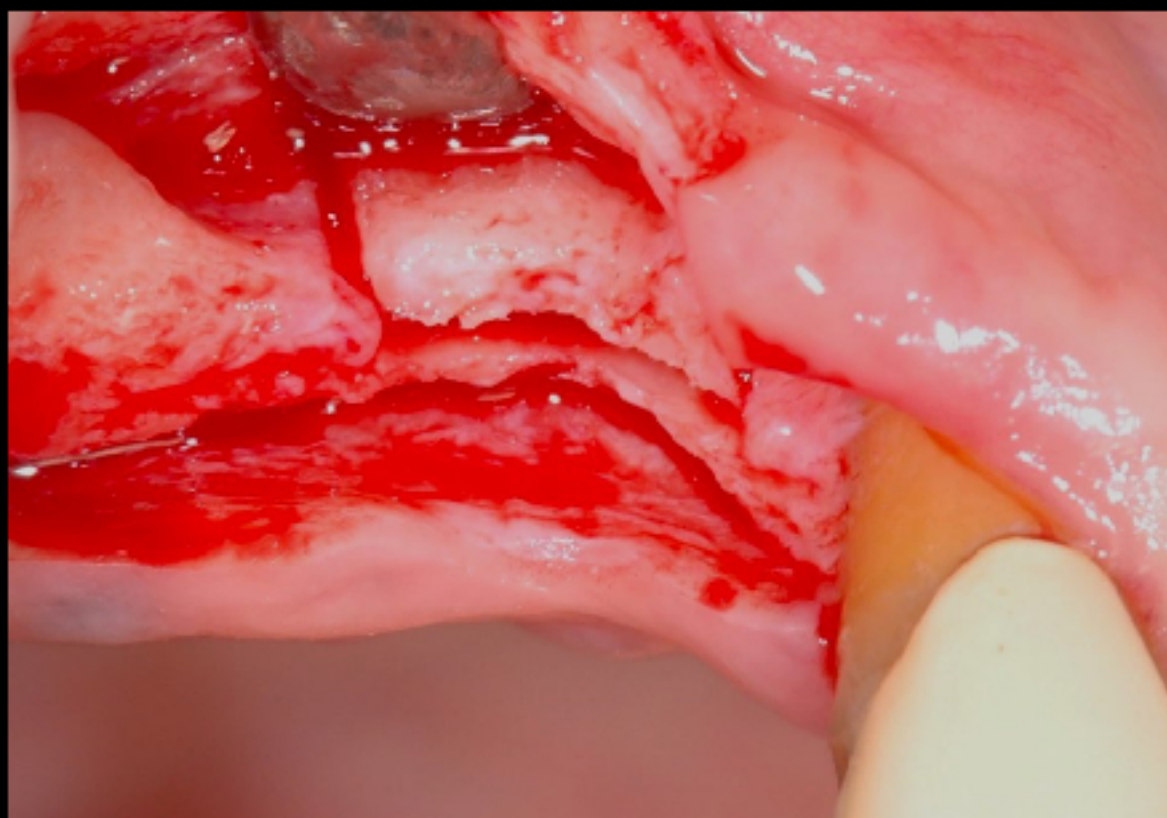

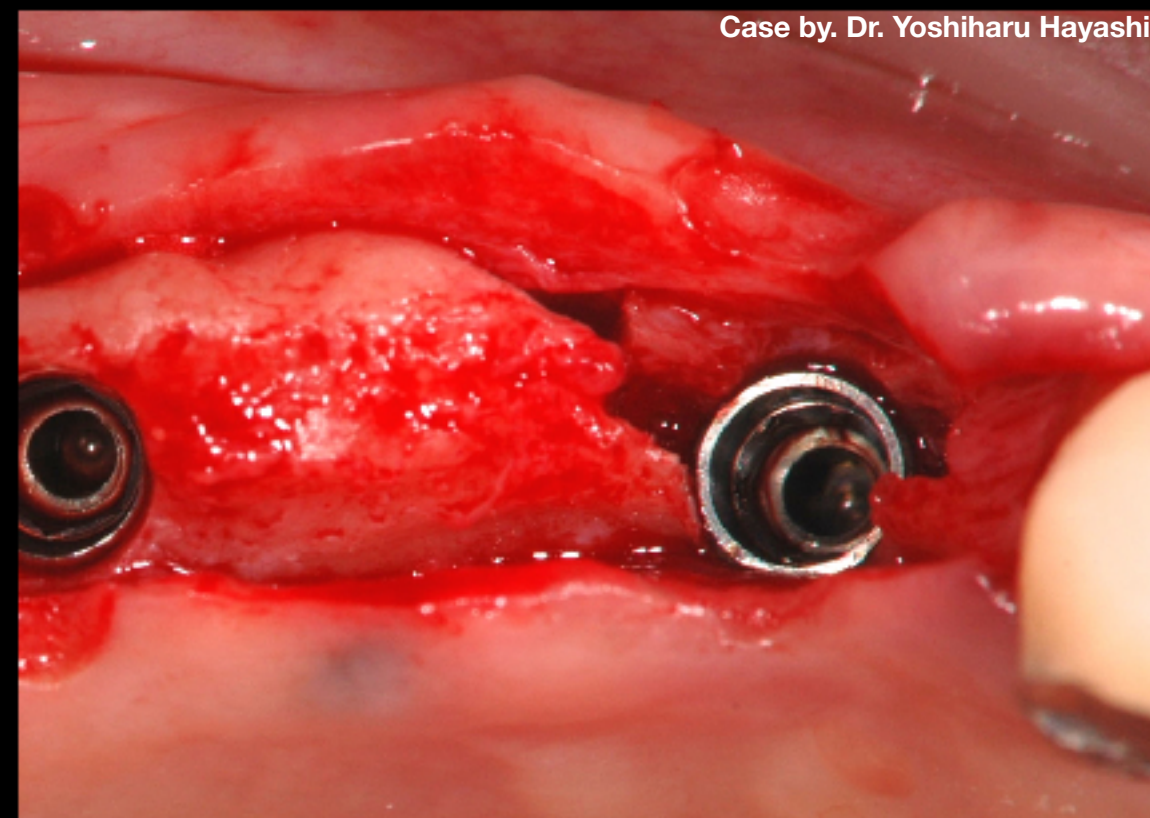

Implant treatment options for atrophic maxilla

Sinus floor elevation with crestal approach



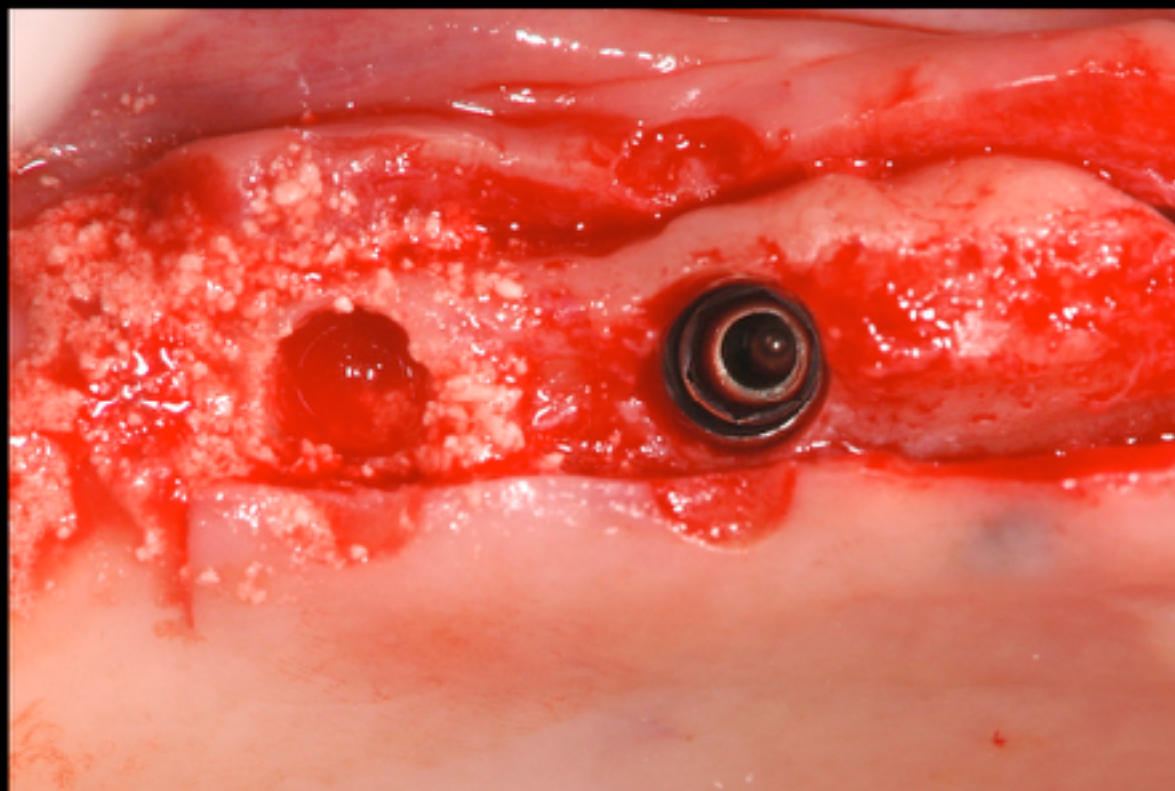

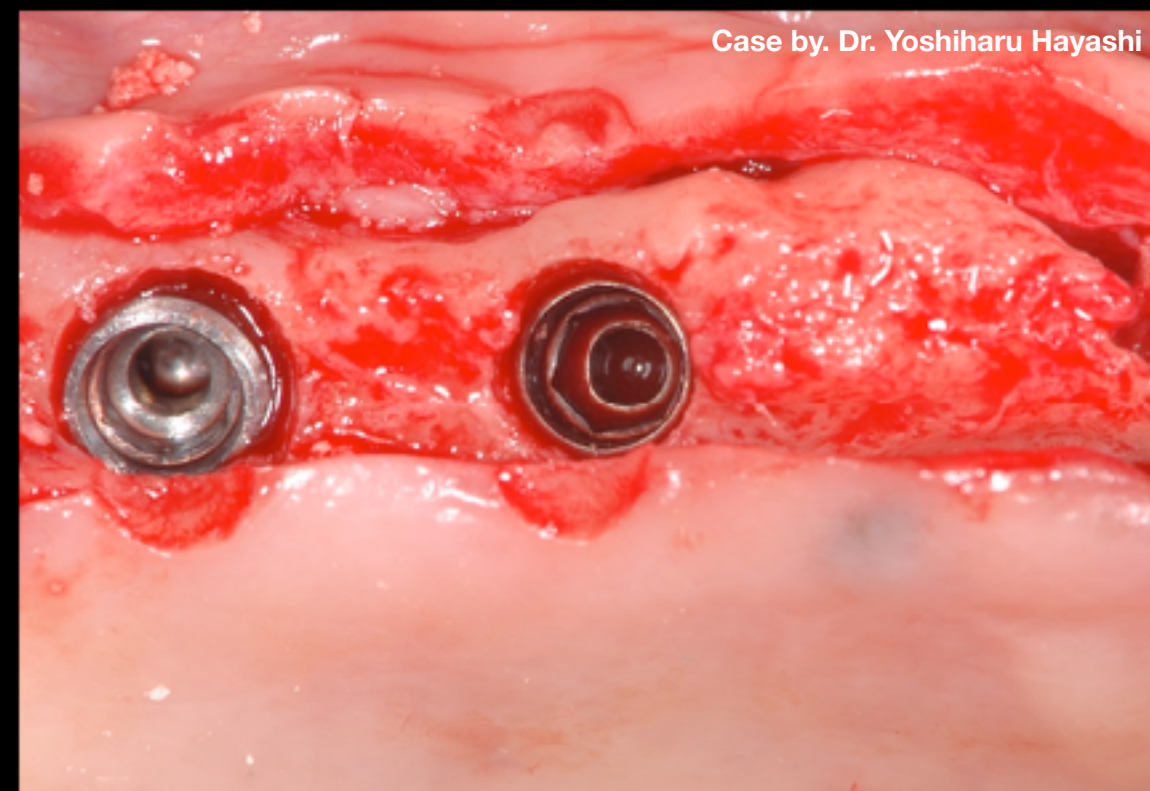

Implant treatment options for atrophic maxilla

Immediately after surgery

Case by. Dr. Yoshiharu Hayashi



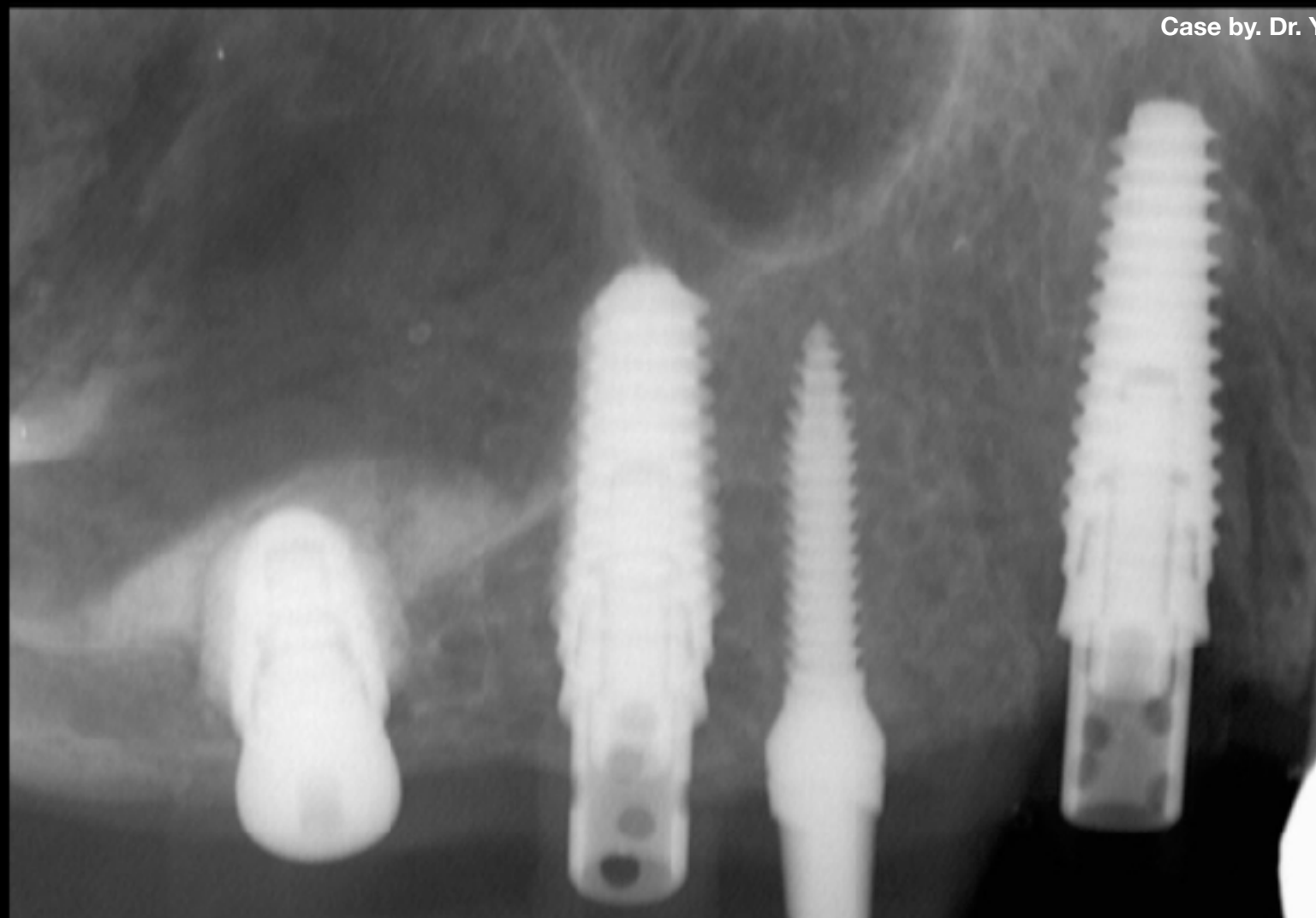

AnyRidge 5/L=7 4/L=11.5 IPI 3.5/L=13

Implant treatment options for atrophic maxilla

4weeks post-op

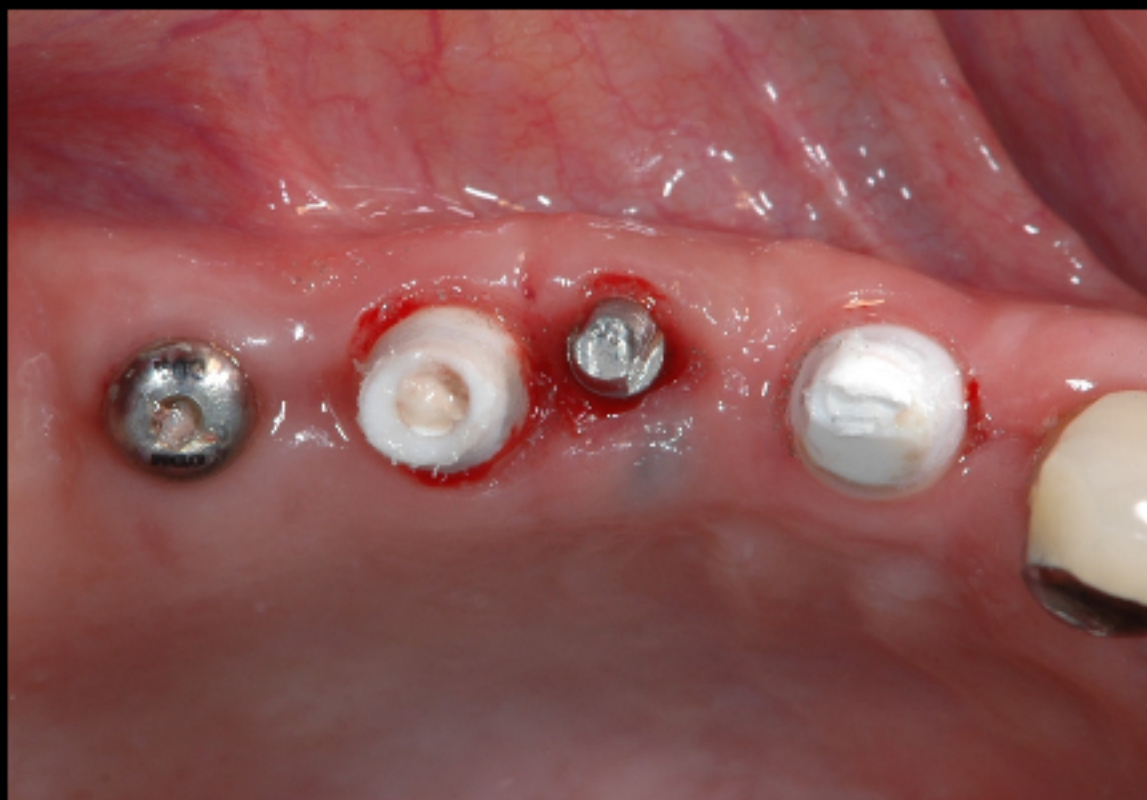

Case by. Dr. Yoshiharu Hayashi



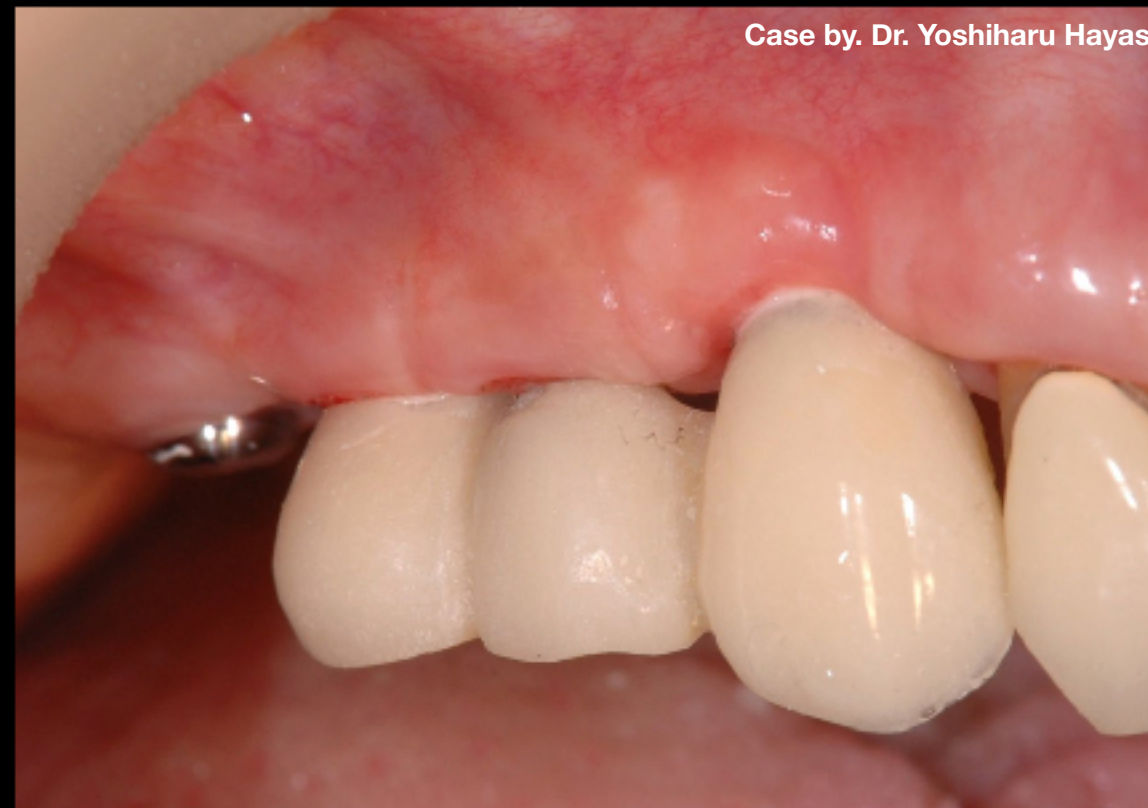

Implant treatment options for atrophic maxilla

16 weeks post-op



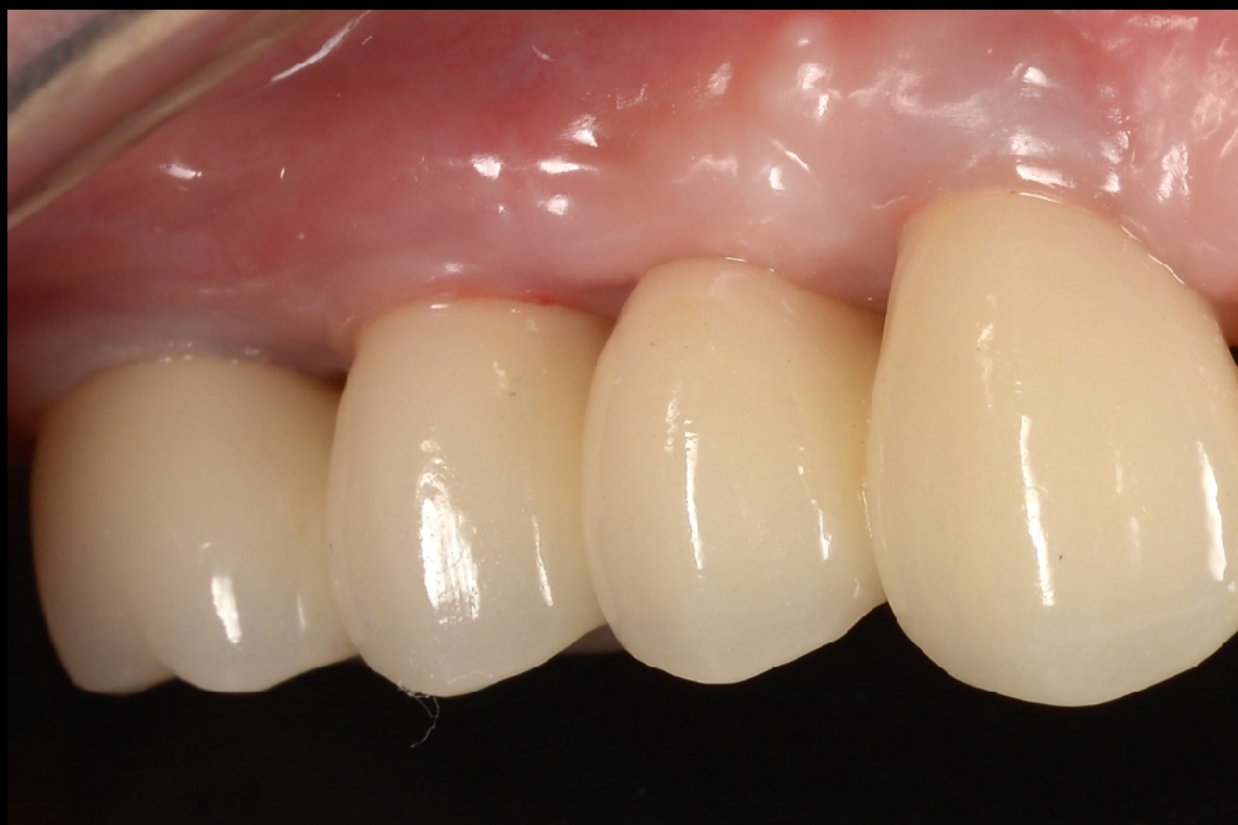

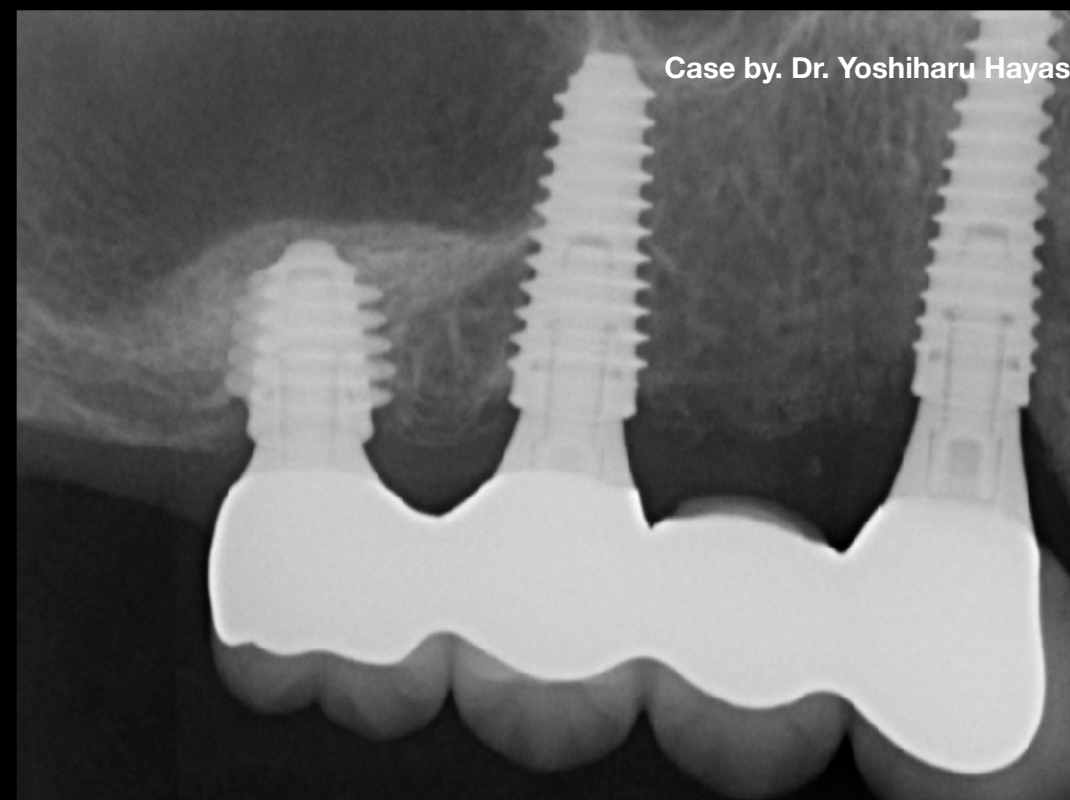

Implant treatment options for atrophic maxilla

