

THIS CASE SHOWS CLEARLY AND WITHOUT
A DOUBT THAT SOCKET SHIELD AND PET ARE
HERE TO STAY AND WILL IN THE FUTURE BE THE
MOST UTIELISED TECHNIQUE. NO MATERIAL COST
AND ONE SURGERY.

PET PREDICTABILITY

- State of the Art SOCKET SHIELD

Dr. Howard Gluckman

Case by. Dr. Howard Gluckman

Case by. Dr. Howard Gluckman



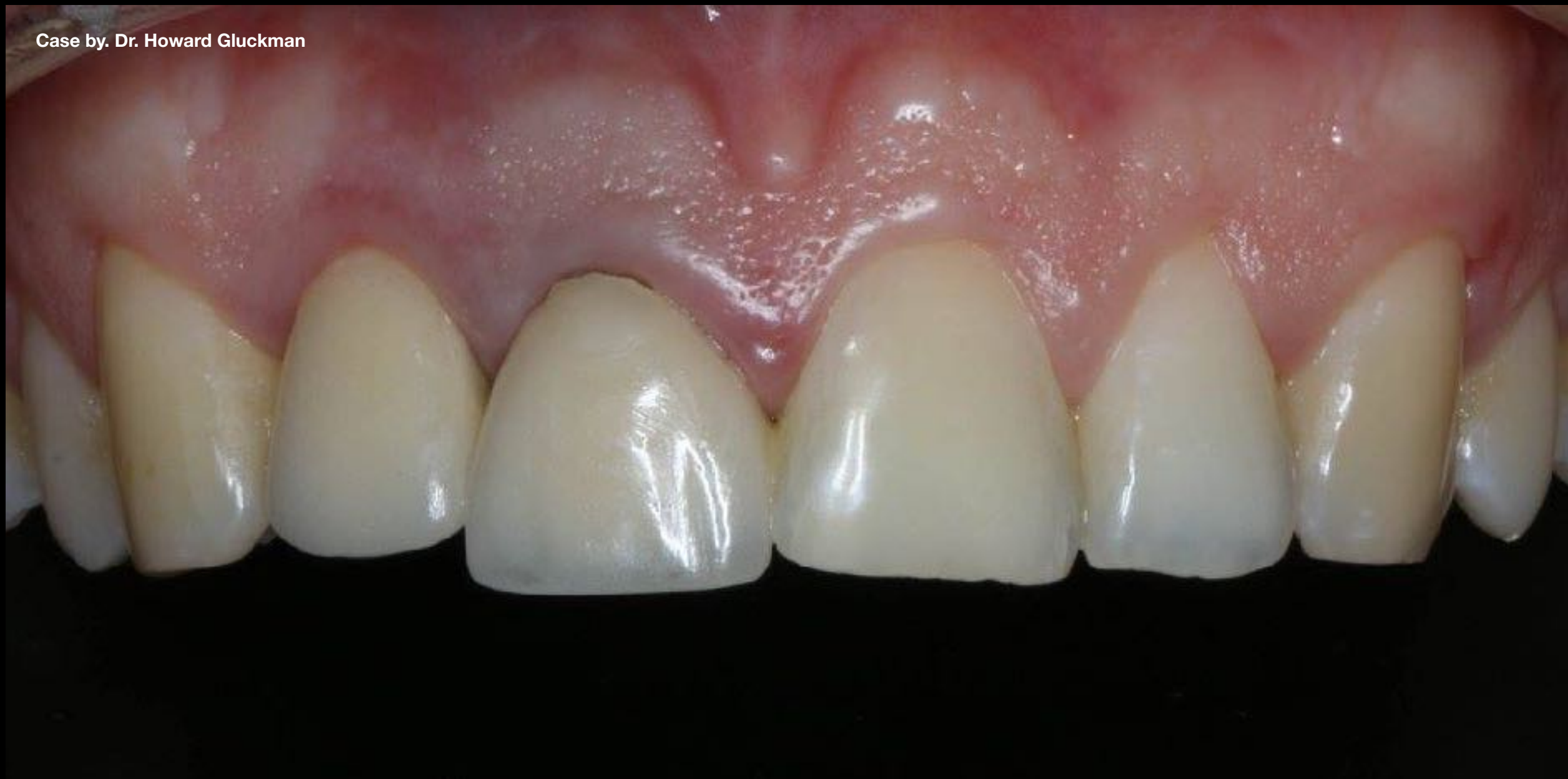

Fig 1. PRE-OP CASE WITH IMPLANT IN THE LATERAL INCISOR

Case by. Dr. Howard Gluckman



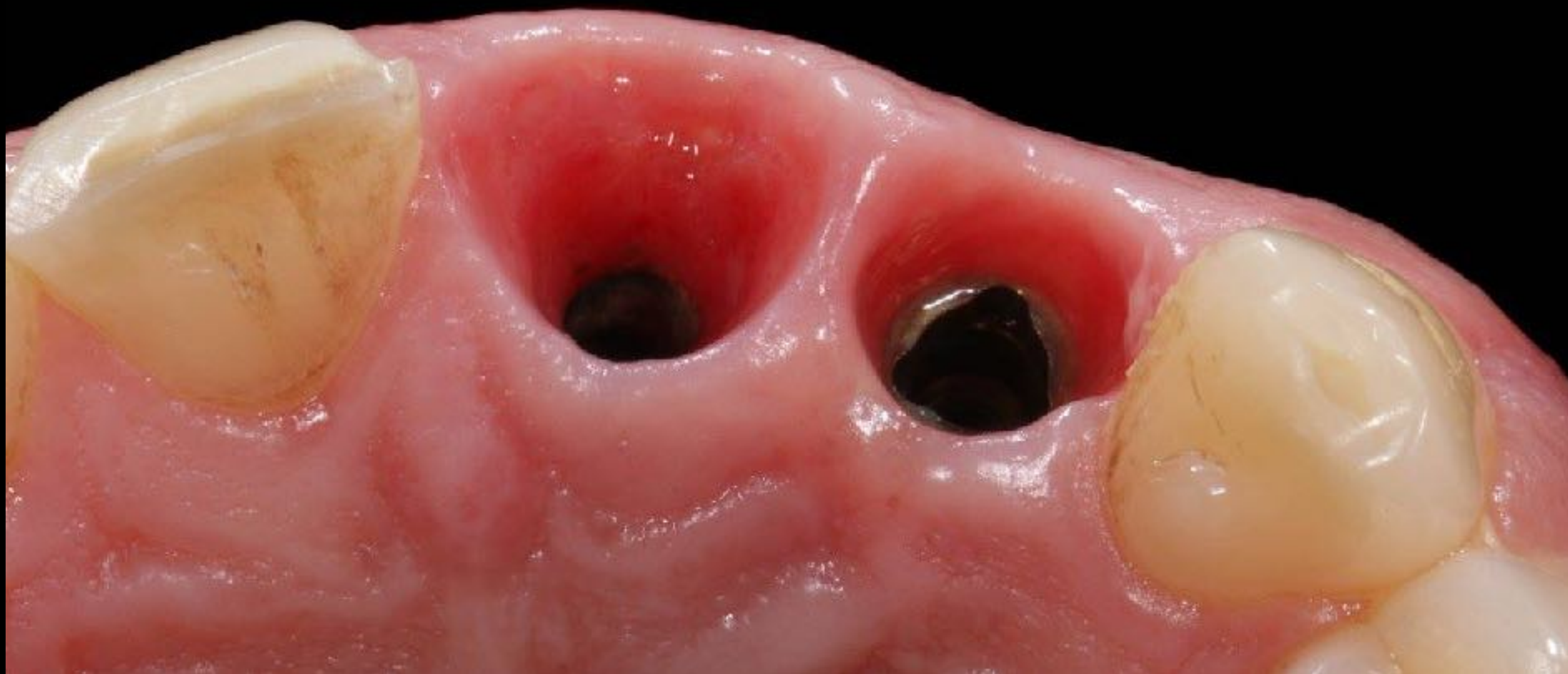

Fig 2. THIS IS WHAT ONE WANTS TO SEE WITH PET. NO INFLAMMATION, NO INTERNAL EXPOSURE

Case by. Dr. Howard Gluckman



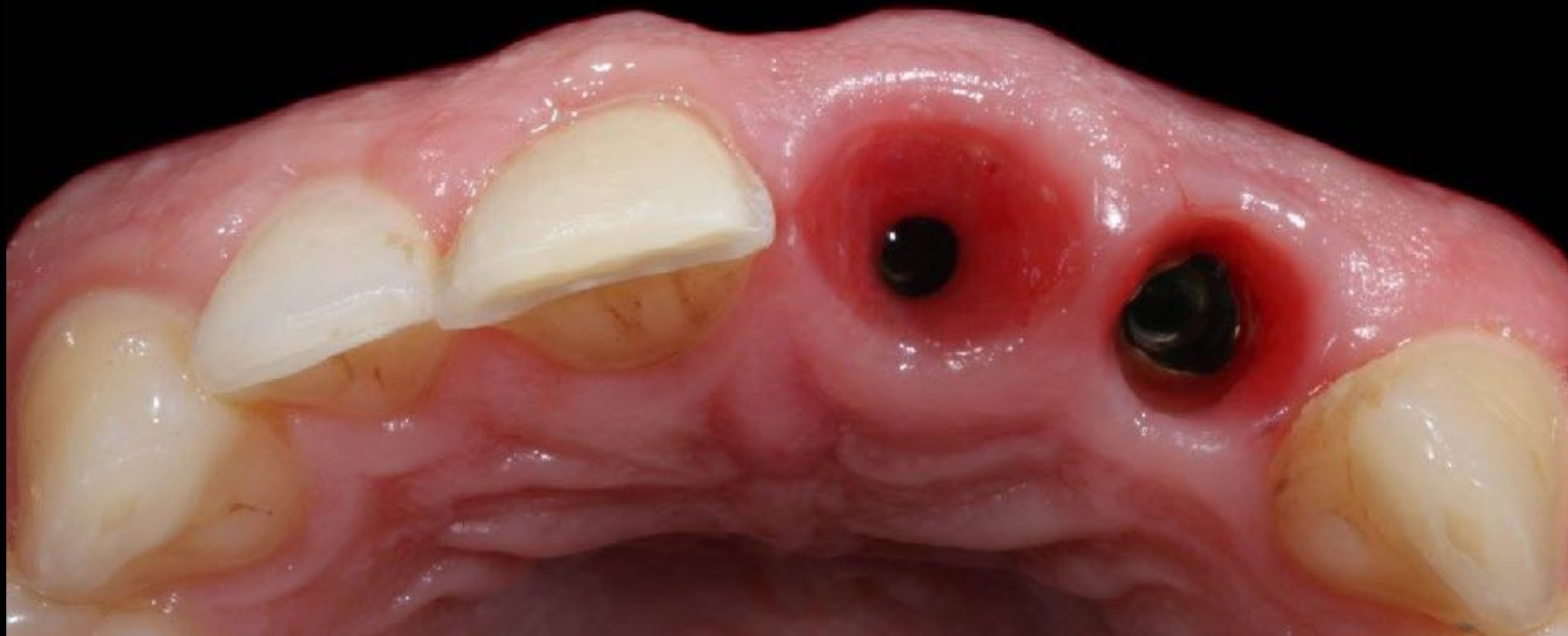

Fig 3. TOTAL MAINTENANCE OF THE BUCCAL OF THE CENTRAL INCISOR CONTOUR COMPARED TO THE COLLAPSED RIDGE OF THE ADJACENT IMPLANT

Case by. Dr. Howard Gluckman



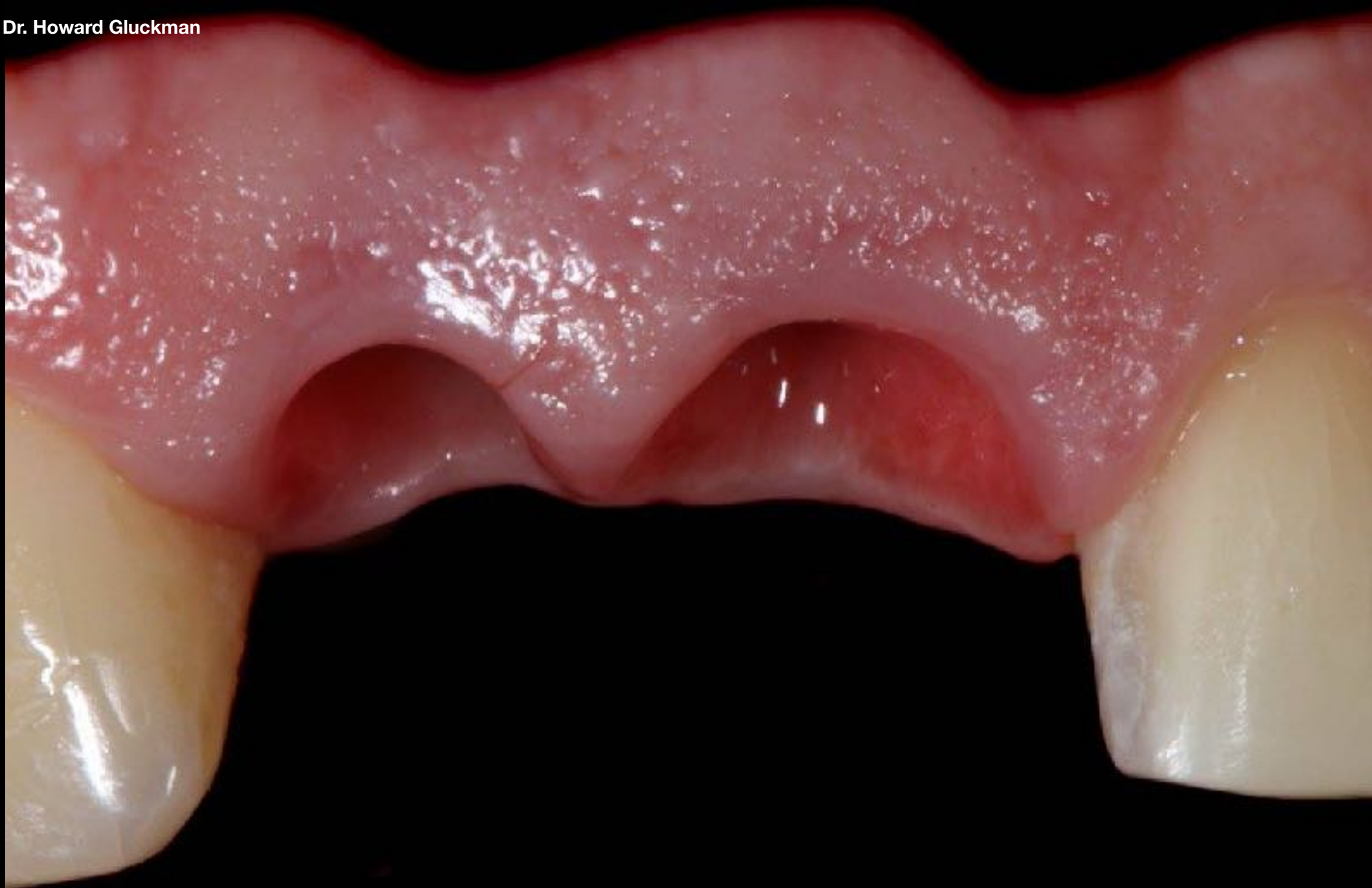

Fig 4. INTERPROXIMAL PAPILLAE MADE POSSIBLE BY THE SOCKET SHIELD

Case by. Dr. Howard Gluckman

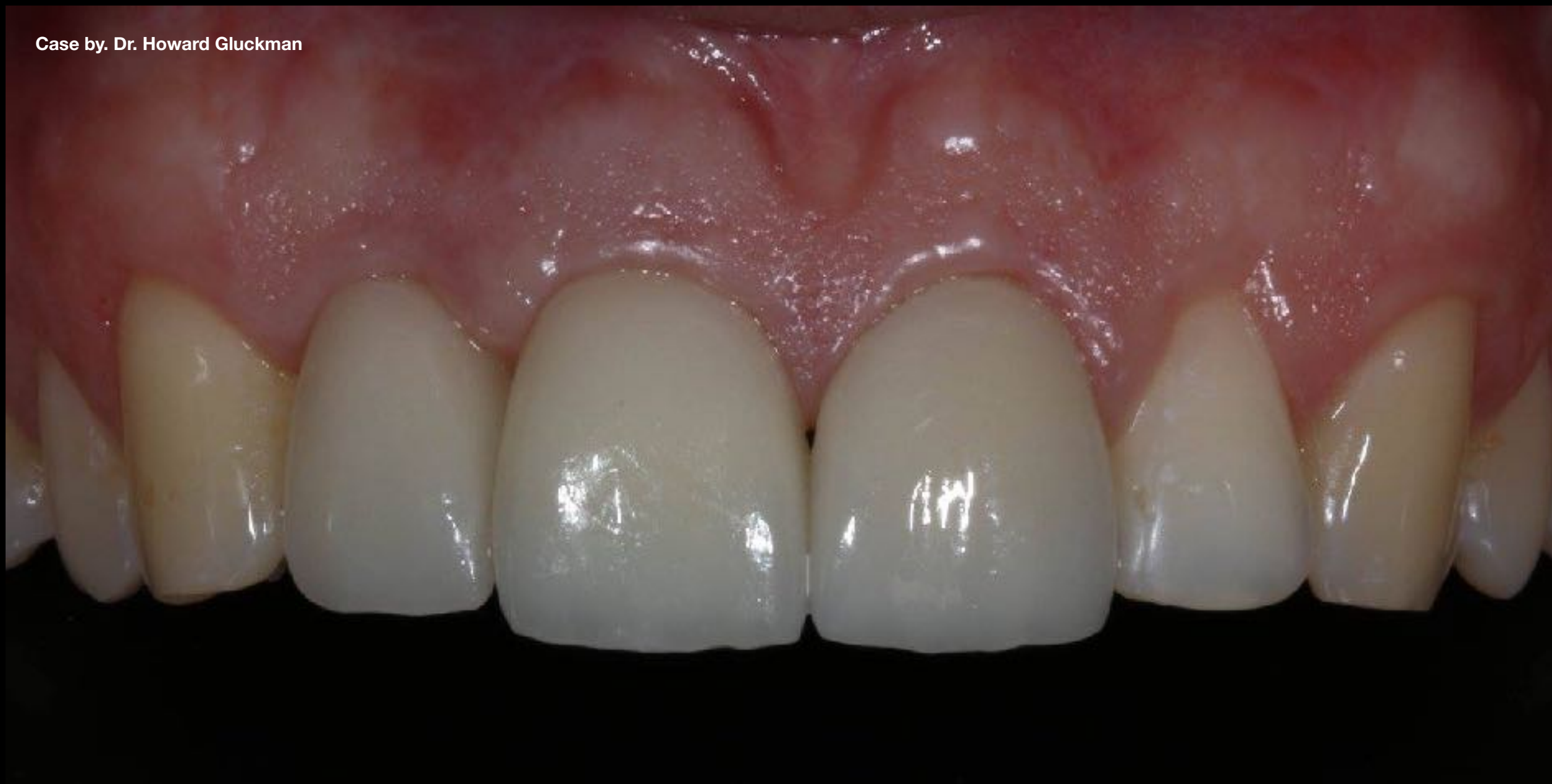

Fig 5. FINAL CROWNS BY DR MARK BOWES AND TECHNICIAN SHANE HANSEN FROM DICERAM

Case by. Dr. Howard Gluckman



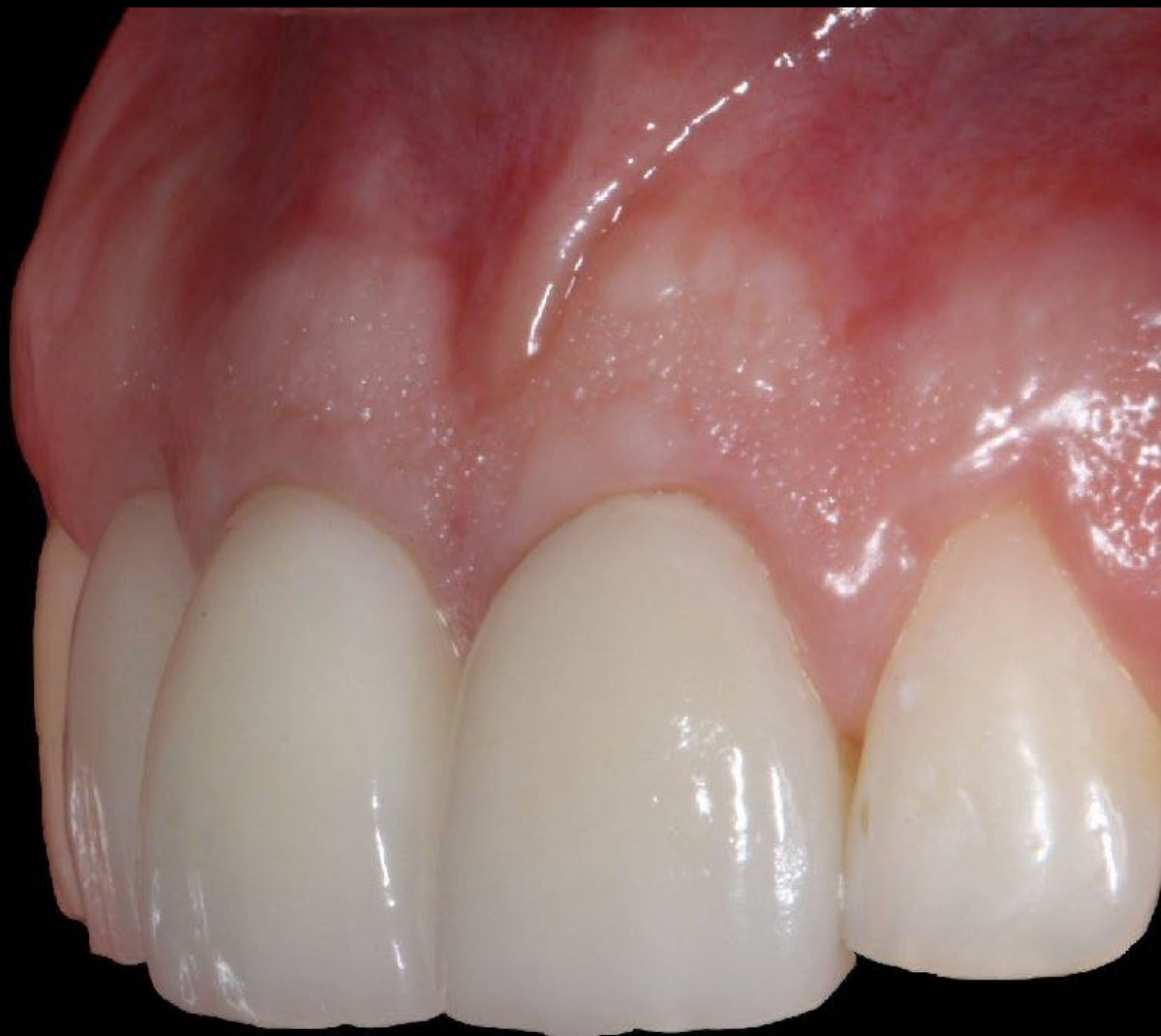

Fig 6. The socket shield versus the older implant is clear to see. The collapse of the ridge although minor in this case is clearly visible.



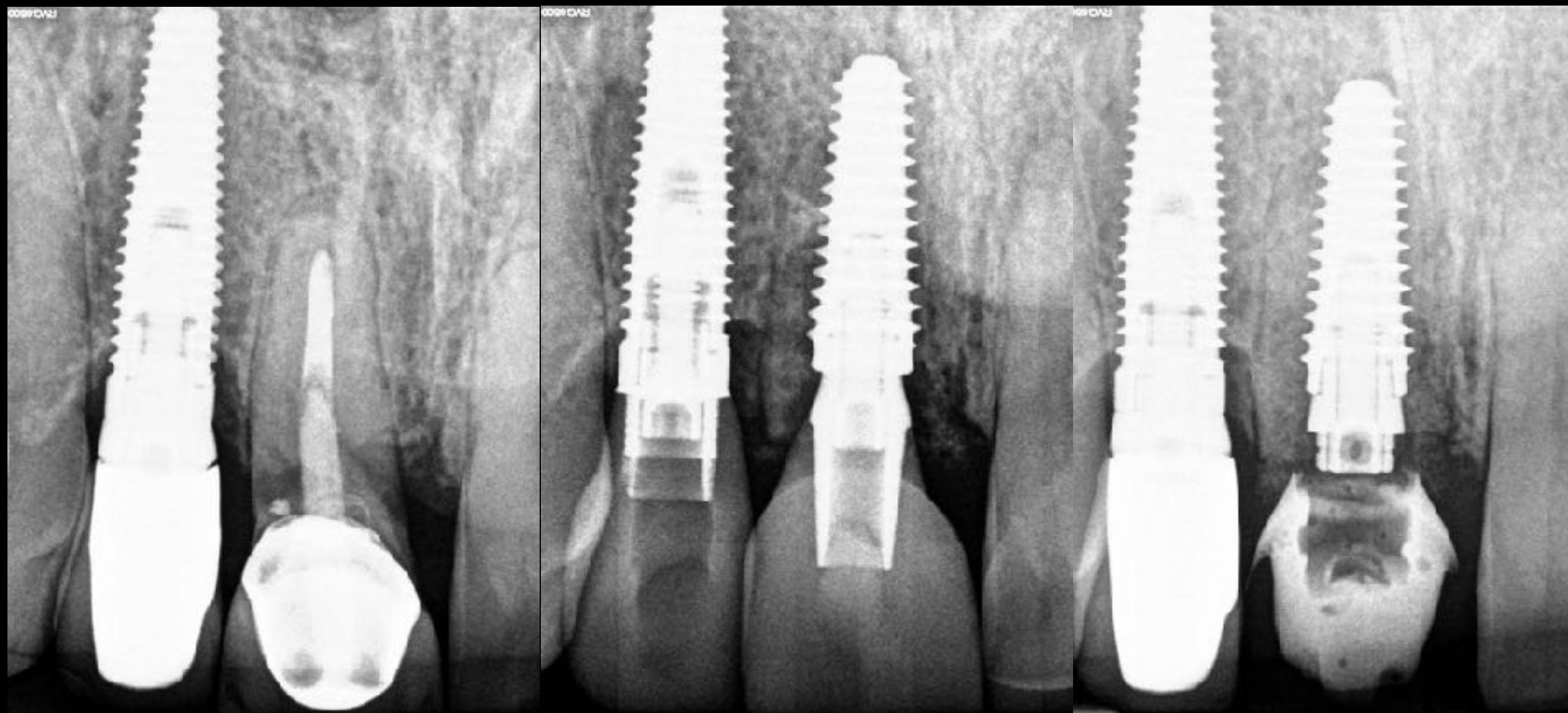

Case by. Dr. Howard Gluckman

Fig 7-9. Radiographs

