



“Turning imagination into reality

Preview the final goal first and make a
ideal treatment plan then realize it using
appropriate tools. s

Dr. Sang Tack Lee

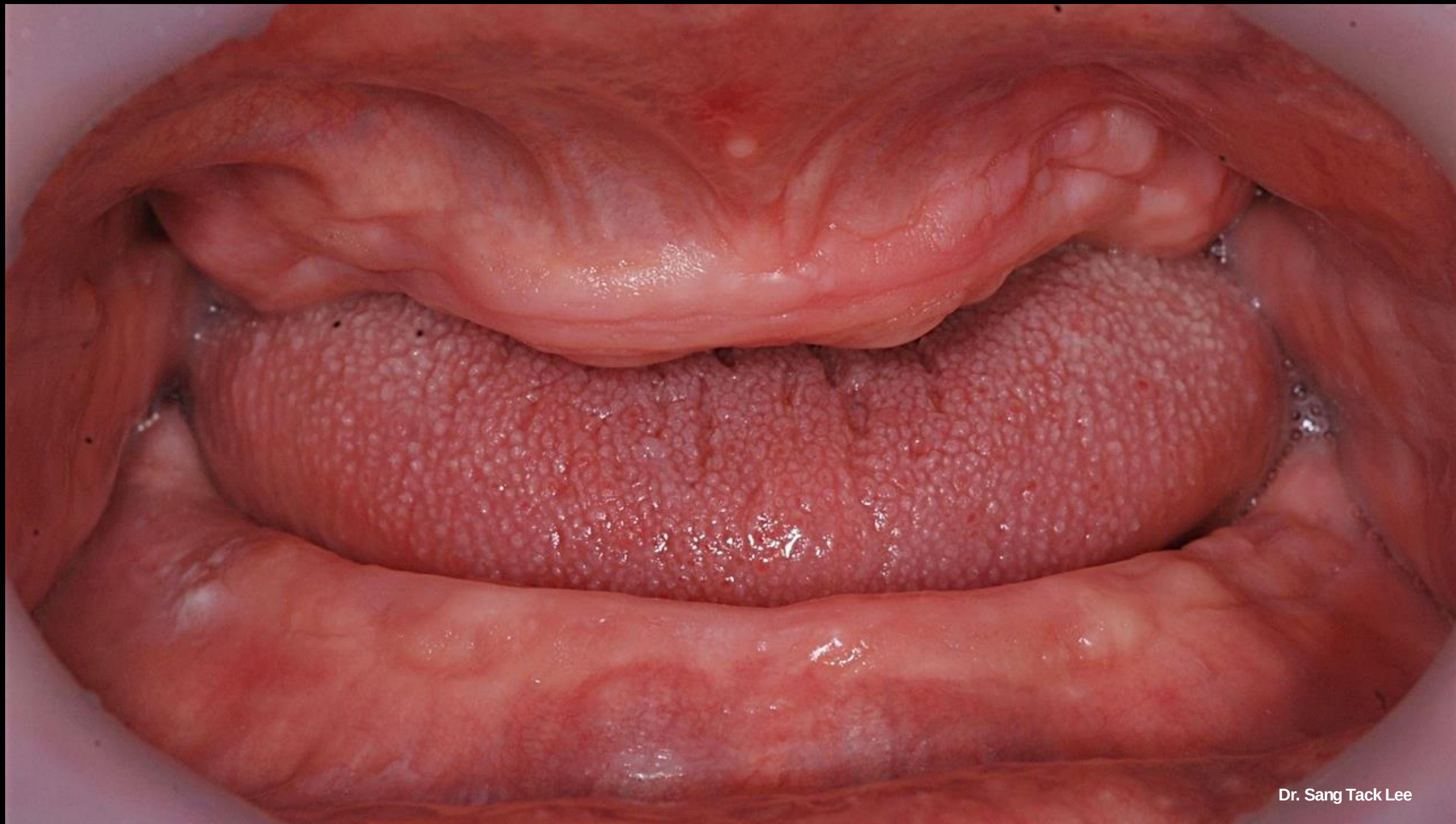

Dr. Sang Tack Lee

Clinical case: Preview the final goal first and make a ideal treatment plan then realize it using appropriate tools.

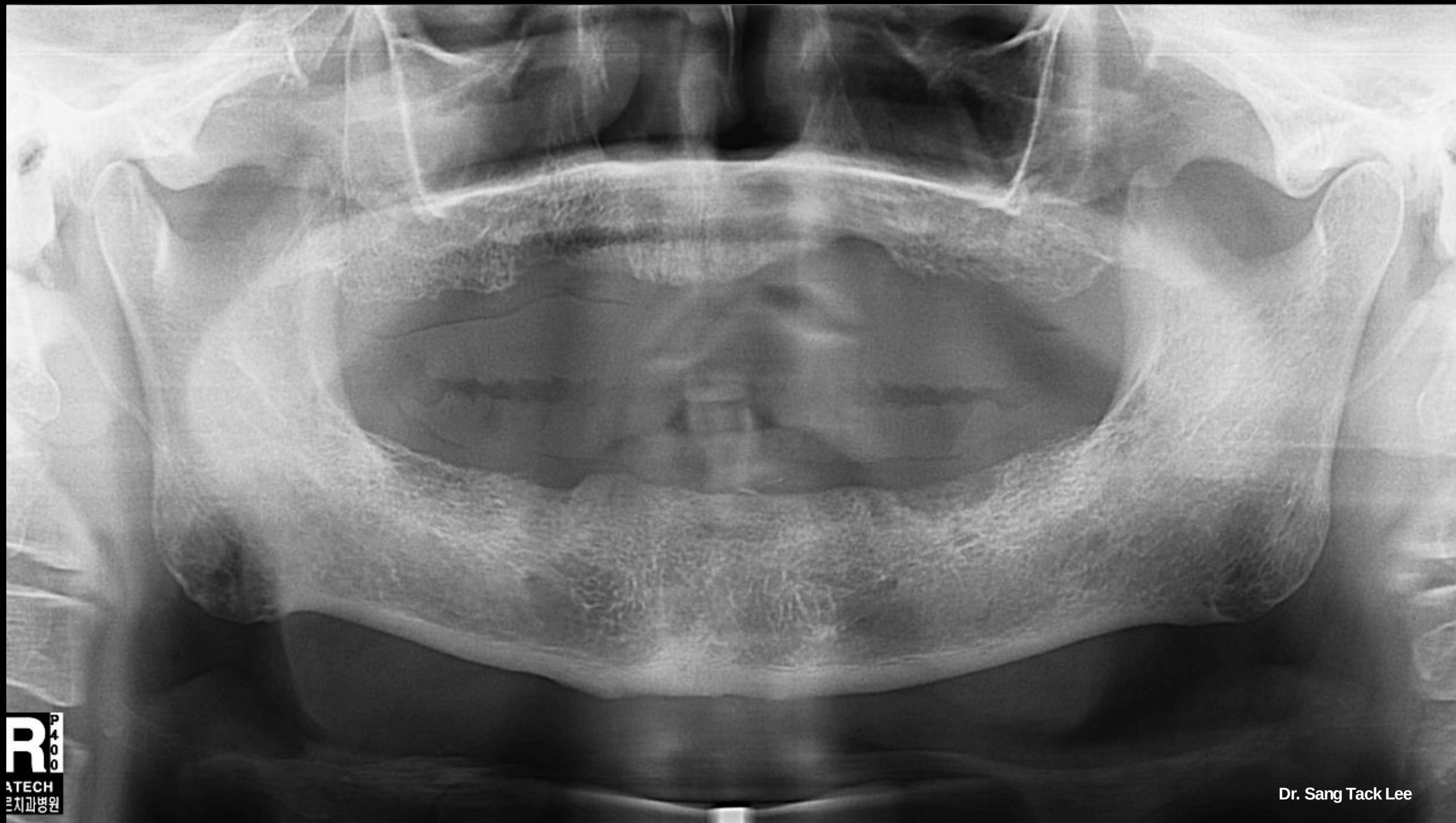

Clinical Case : Panorama view before surgery



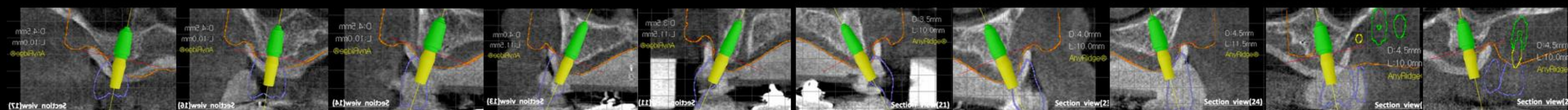

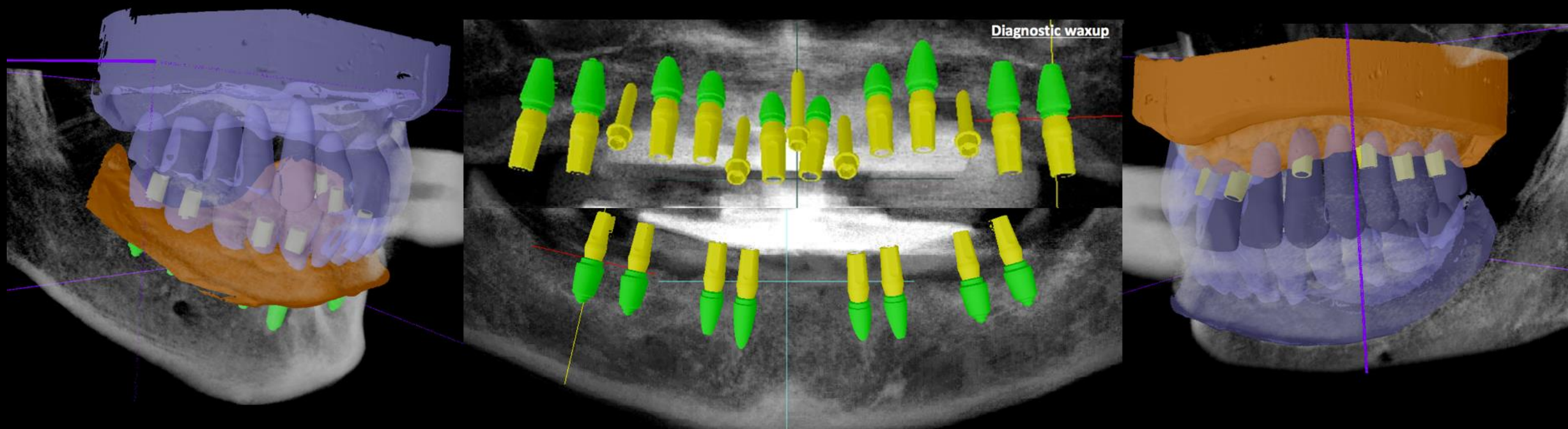

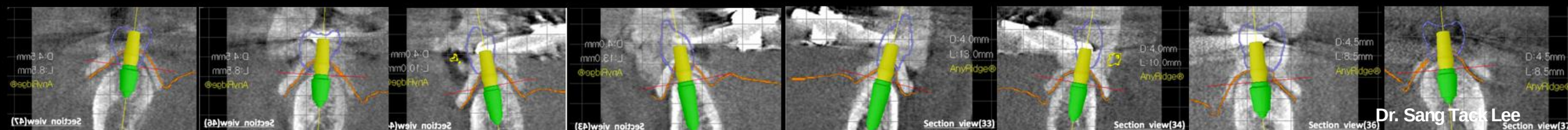

Dr. Sang Tack Lee

Clinical Case : Using CBCT and STL file, make a hybrid data form implant planning. Add a diagnostic waxup and decide an ideal implant postion.



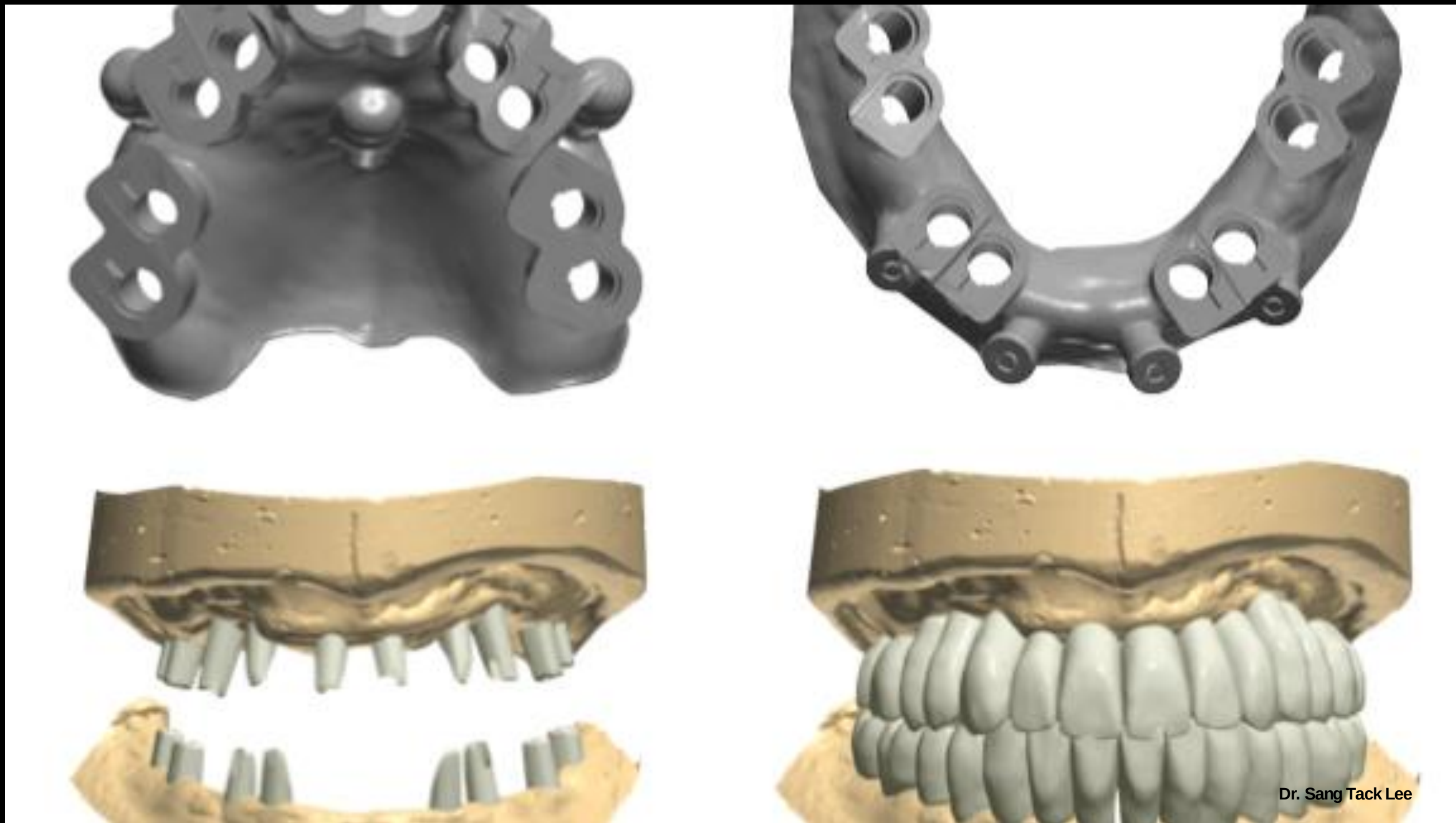

Dr. Sang Tack Lee

Clinical Case: R2GATE Guide, zirconia customized abutment and provisional restoration was designed to recover immediate function and esthetics at same time.



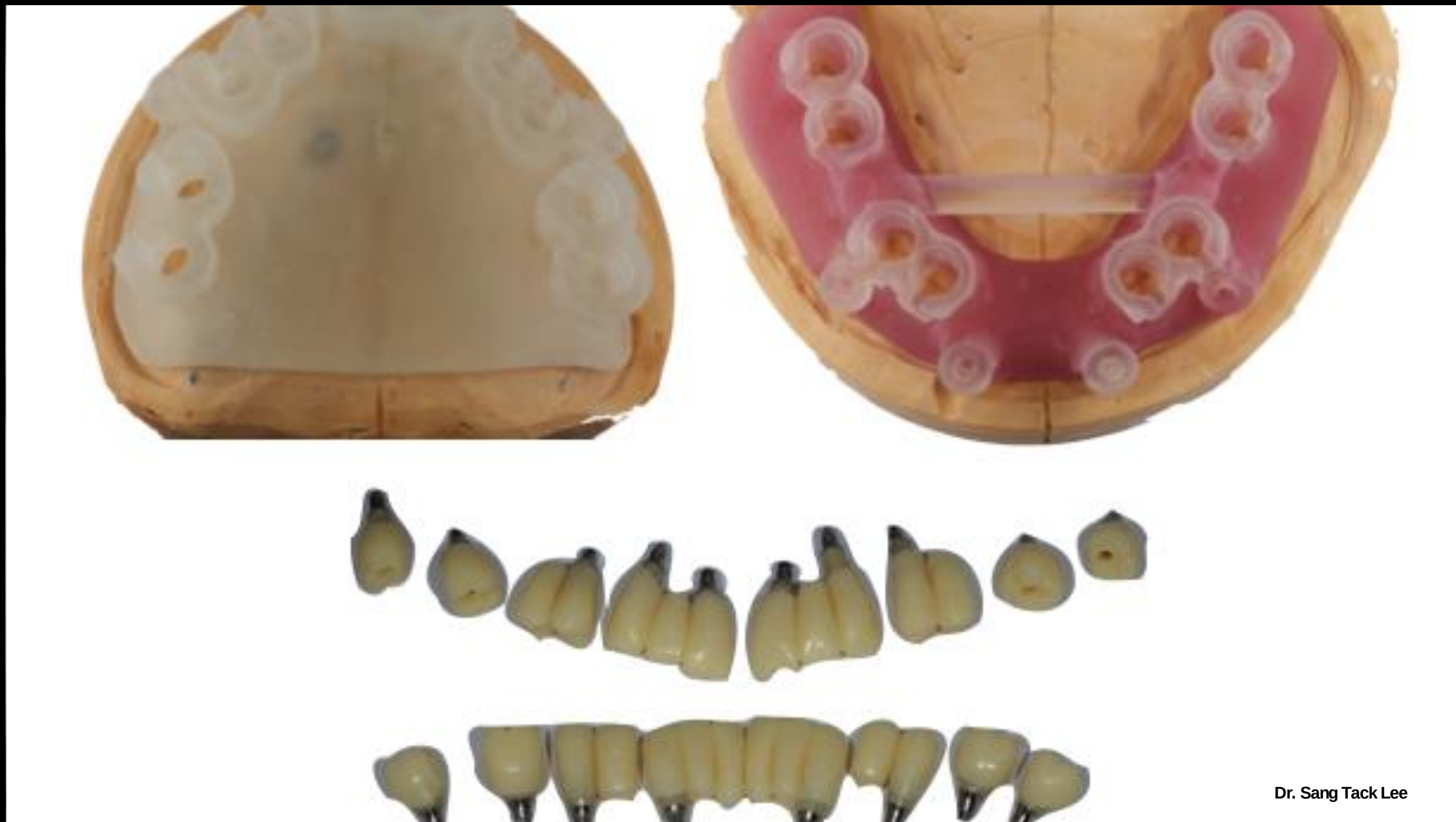

Dr. Sang Tack Lee

Clinical Case: 3D-printed R2GATE Guide and milled provisional restoration with customized abutments.



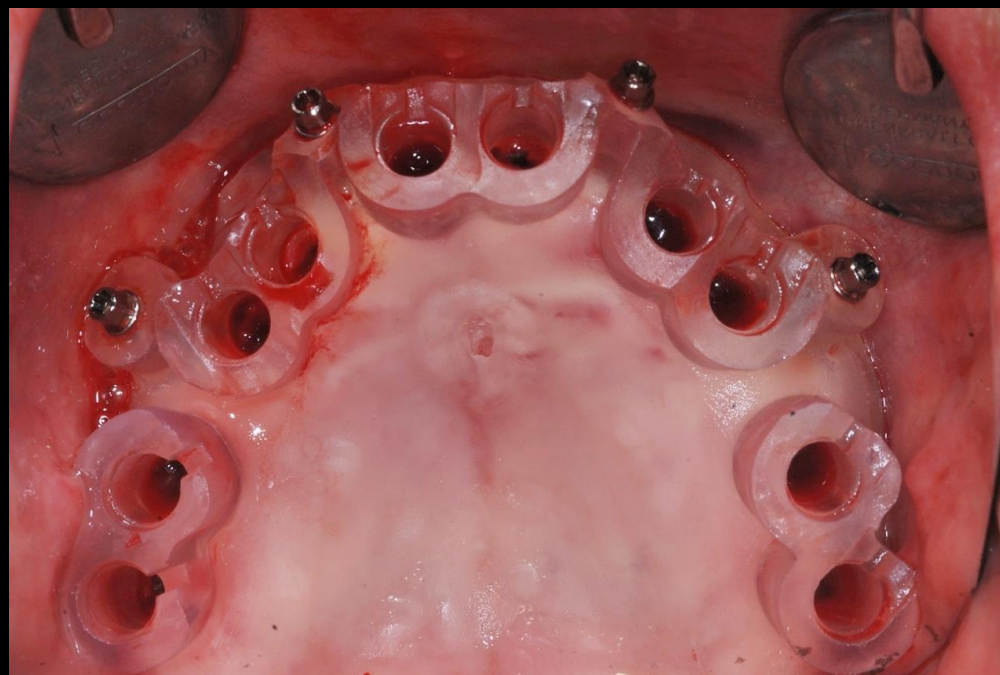

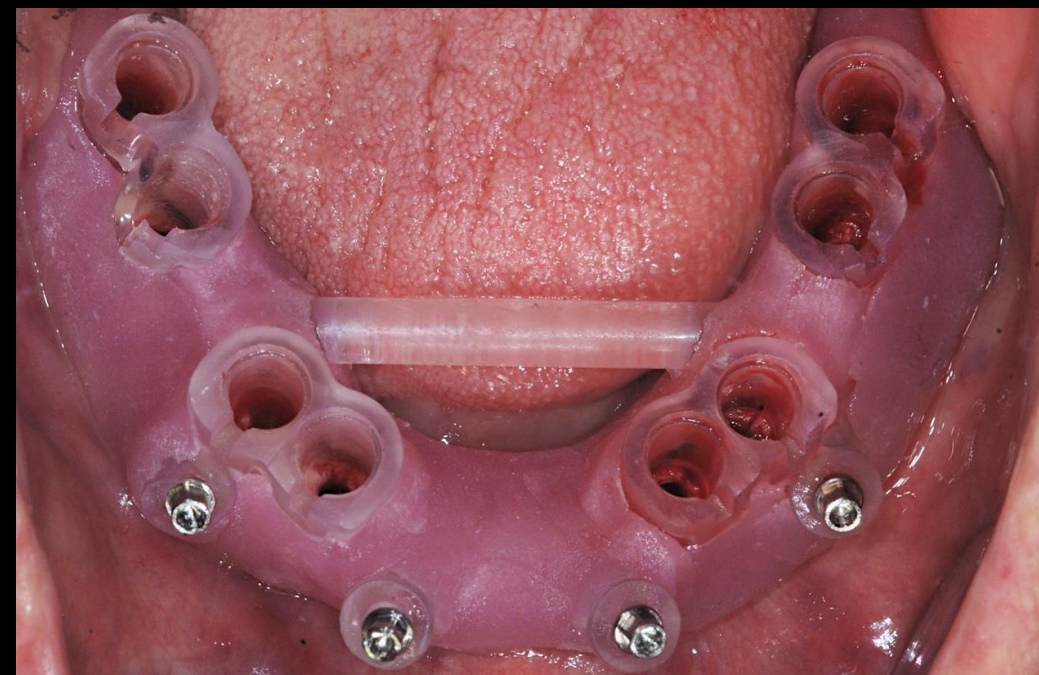

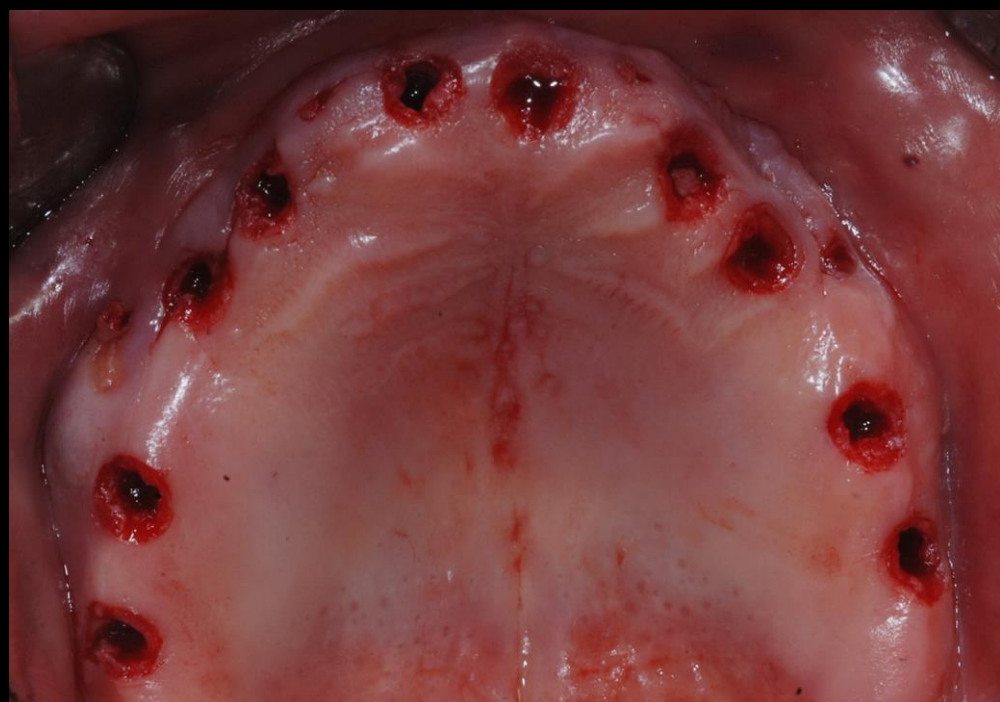

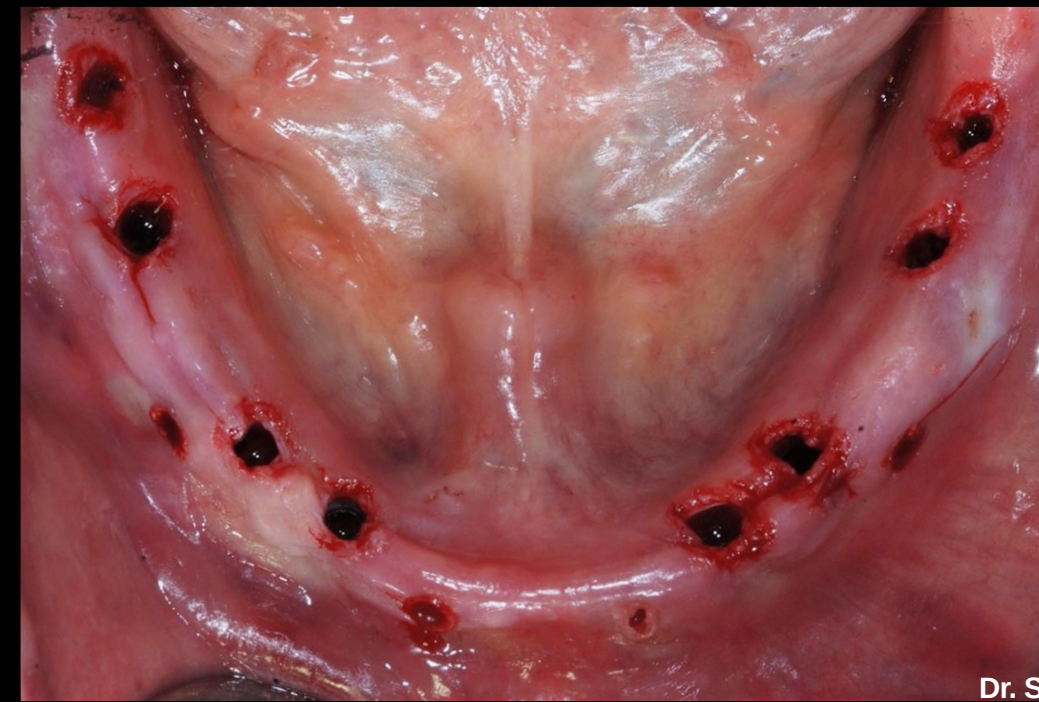

Dr. Sang Tack Lee

Clinical Case: Implants were placed into both jaws using R2GATE Guide. It was minimum invasive surgery, we can see small entrance of osseotomies. Window wall is detached without damaging Schneiderian membrane



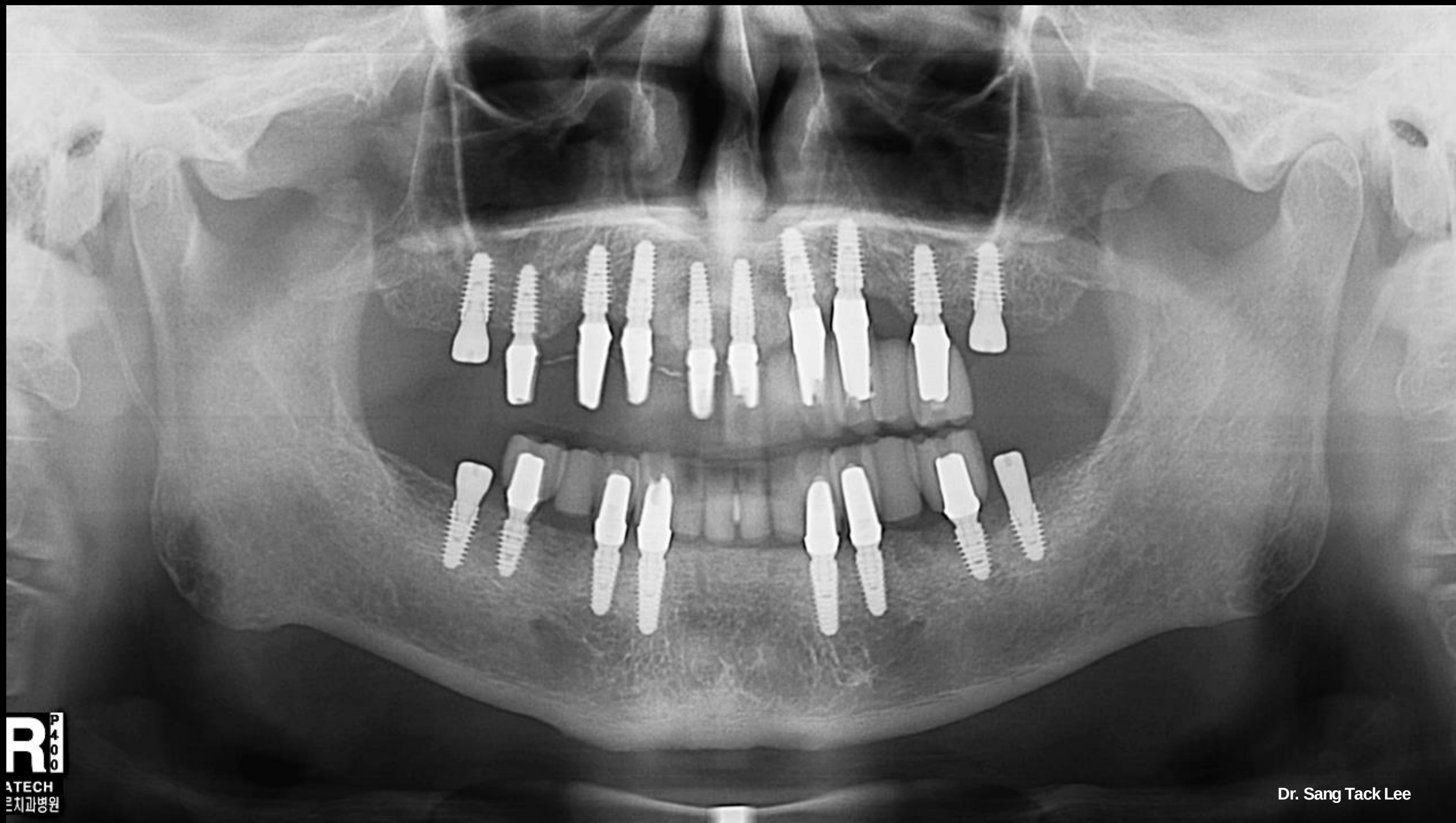

R
P400
ATECH
치과병원

Dr. Sang Tack Lee

Clinical Case: Panorama view of patients after delivery of customized abutment and provisional restoration. Healing abutments were used for the posterior Implants of which have insufficient stability.



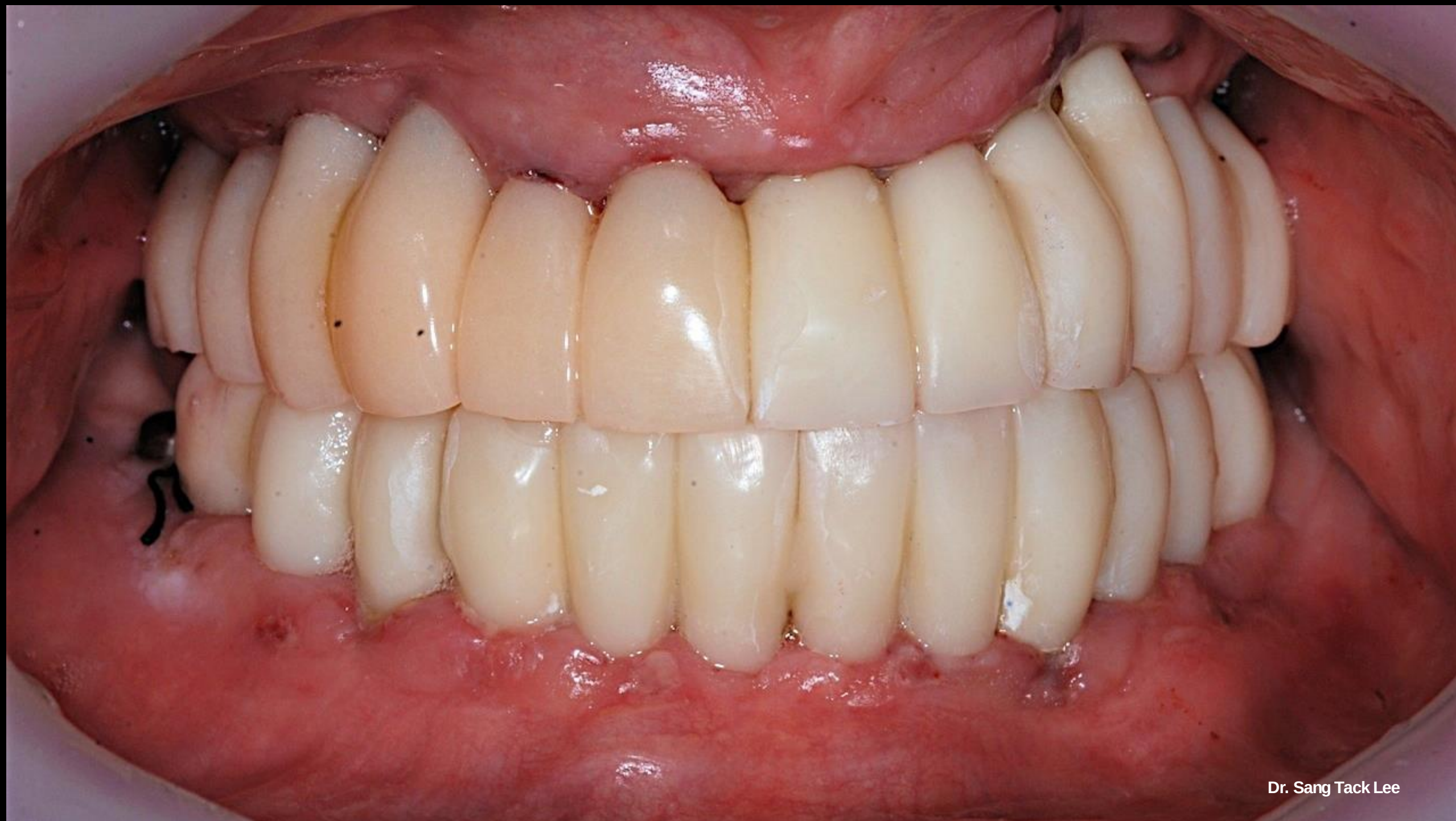

Dr. Sang Tack Lee

Clinical Case: The photo of provisional restorations.



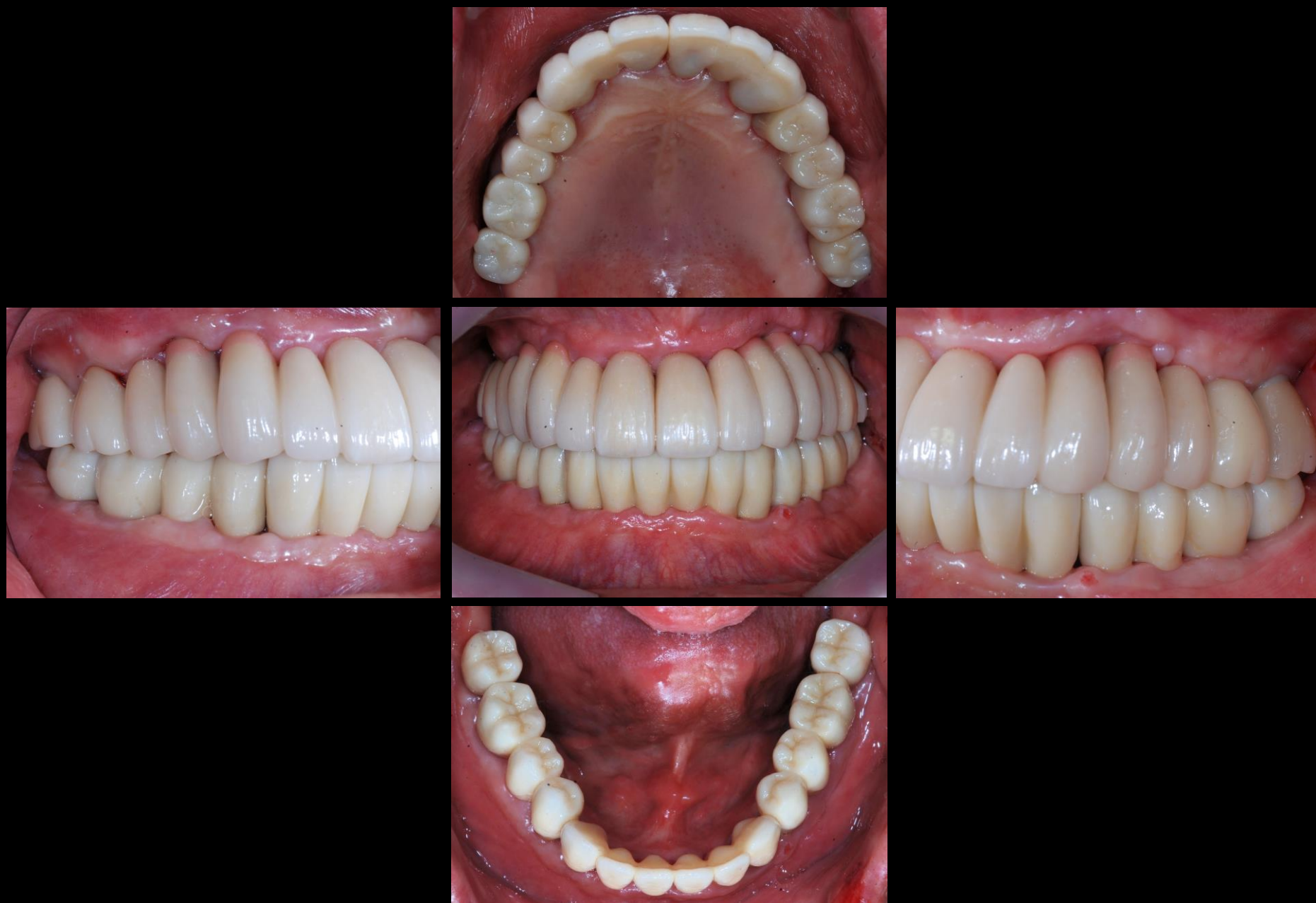

Dr. Sang Tack Lee

Clinical Case: 4months after surgery, provisional restoration was switch the final Zirconia prosthesis.



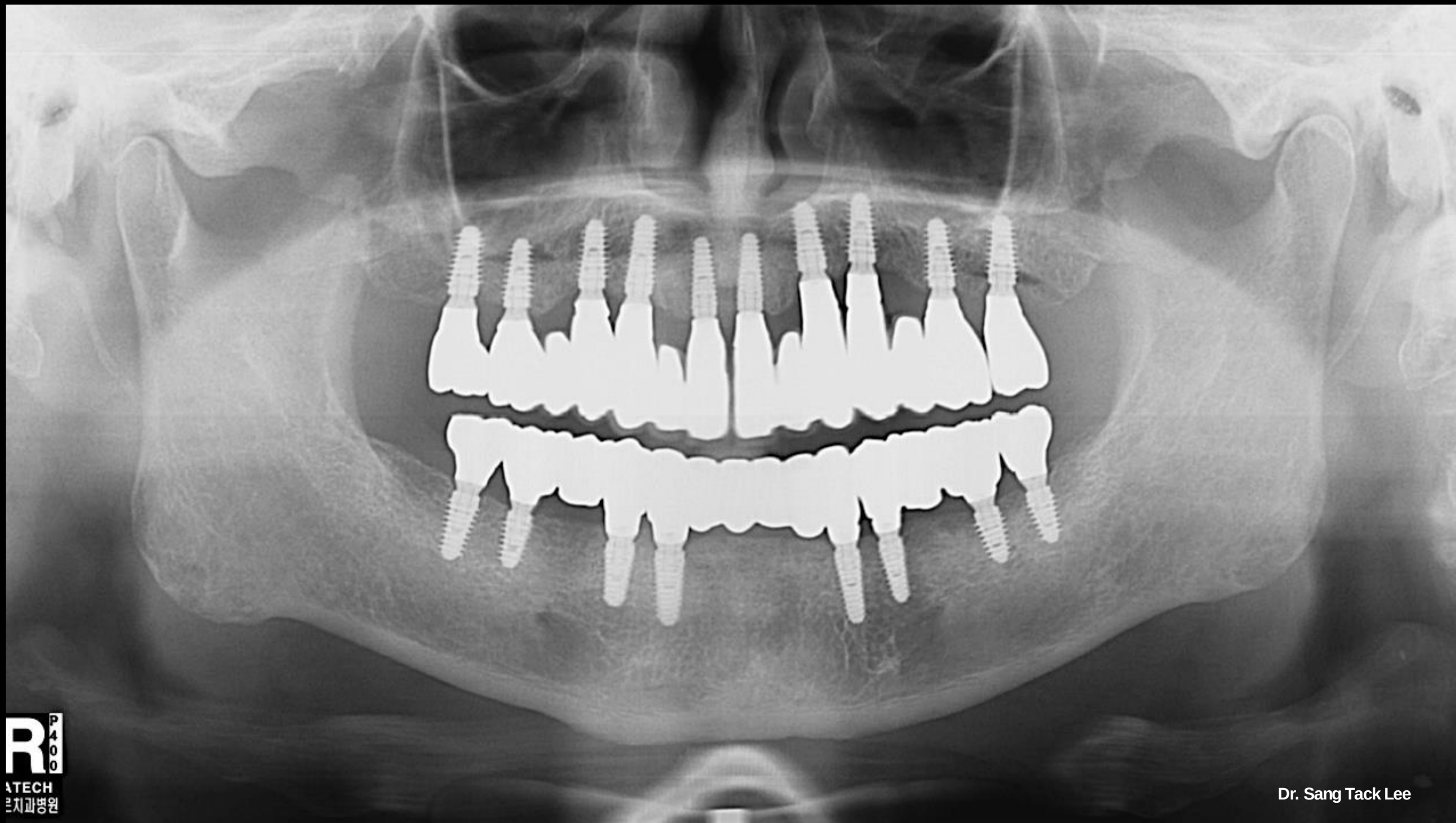

R P400
ATECH
치과병원

Dr. Sang Tack Lee

Clinical Case: Panorama view, 4months after surgery

